



โรงพยาบาลห้วยแถลง

422 หมู่ที่ 1 ตำบล ห้วยแถลง อำเภอ  
ห้วยแถลง นครราชสีมา 30240

HN : 540103547

Name : น.ส.สุณิสา เครือแก้ว

Age : 01-01-1965 ( 60 ปี )

Operation Date : 03-04-2568 10:16:10

Treatment Coverage :

AN :

Gender: Female

Location :

โครงการคัดกรองมะเร็งลำไส้

(Colonoscopy Screening)

Screening Report (Colonoscopy)

#### ENDOSCOPIST

นพ.กฤษฎาญ์ วีระเสถียร

#### ASSISTANTS

N/A

#### ATTENDENT

PATIENT IN: 10:16:10

OPERATION TIME : 10:16:10 - 10:23:10 ( 7 Minutes )

WITHDRAWAL TIME :

INSERTION TIME :

PLACE : Station 1

ENDOSCOPE USED : medica SN 00000 [medica]

BRIEF HISTORY :

INDICATION : Fit Positive

ANESTHESIA : N/A

MEDICATION : N/A

BOWEL PREPARATION : Excellent

TECHNIQUE : None

FINDINGS:

|                      |                     |
|----------------------|---------------------|
| Anal canal:          | external hemorrhoid |
| Rectum:              | Normal              |
| Sigmoid Colon:       | Normal              |
| Descending Colon:    | Normal              |
| Splenic flexure:     | Normal              |
| Transverse Colon:    | Normal              |
| Hepatic flexure:     | Normal              |
| Ascending Colon:     | Normal              |
| Appendiceal Orifice: | Normal              |
| Cecum:               | Normal              |
| Terminal ileum:      | Normal              |

POST-DIAGNOSTIC

I845 External hemorrhoids with complications

PROCEDURE

4523 Colonoscopy

COMPLICATION : None Complication

ESTIMATED BLOOD LOSS : N/A

BLOOD TRANSFUSION : N/A

PLAN : N/A



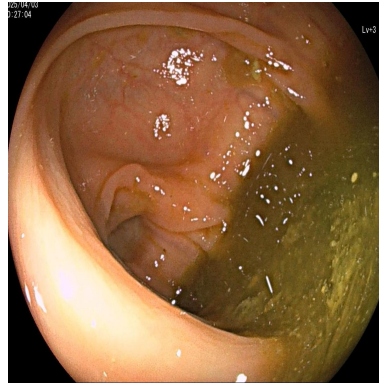

[1]



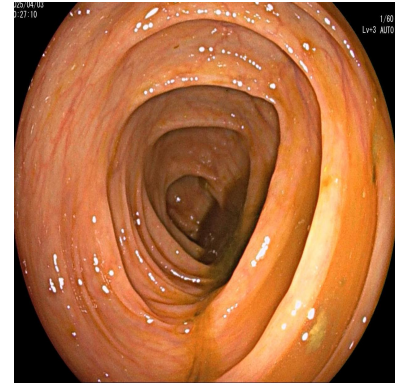

[2]



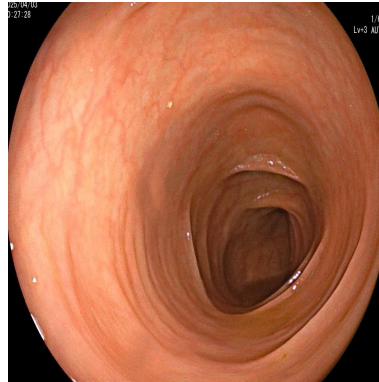

[3]



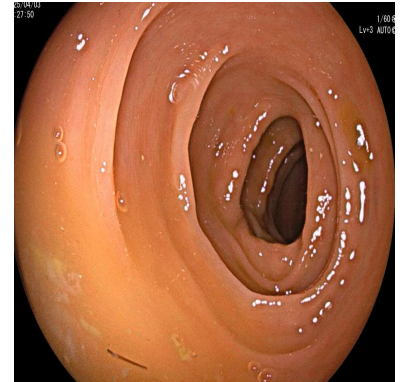

[4]



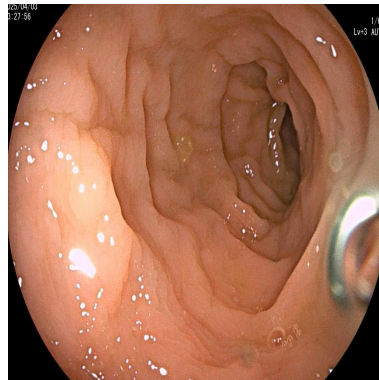

[5]



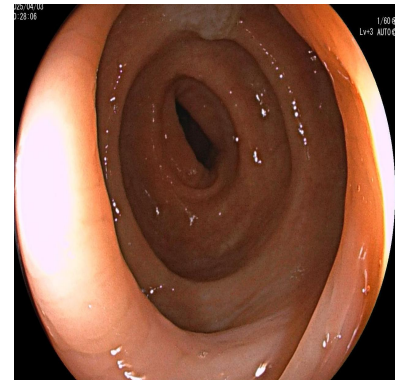

[6]



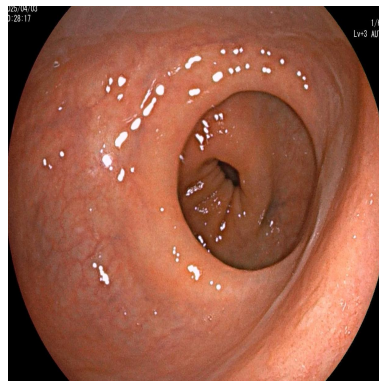

[7]



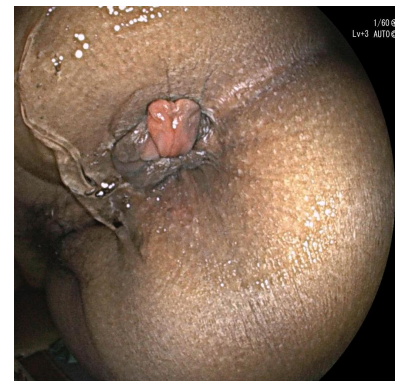

[8]

Signature

นพ.กฤษฎาญ์ วีระเสถียร

Reported by EndoCAPTURE