



โรงพยาบาลห้วยแถลง

422 หมู่ที่ 1 ตำบล ห้วยแถลง อำเภอ  
ห้วยแถลง นครราชสีมา 30240

HN : 540121531

Name : นายปรีชา อ้อมนอก

Age : 01-01-1961 ( 64 ปี )

Operation Date : 03-04-2568 12:20:25

Treatment Coverage :

AN :

Gender: Male

Location :

โครงการคัดกรองมะเร็งลำไส้

(Colonoscopy Screening)

Screening Report (Colonoscopy)

#### ENDOSCOPIST

นพ.ศพลา อิมหมั่นงาน

#### ASSISTANTS

N/A

#### ATTENDENT

PATIENT IN: 12:20:25

OPERATION TIME : 12:20:25 - 12:34:40 ( 14  
Minutes )

WITHDRAWAL TIME :

INSERTION TIME :

PLACE :

ENDOSCOPE USED : medica SN 00000 [medica]

BRIEF HISTORY :

INDICATION : CRC screening

ANESTHESIA : IV sedation

MEDICATION : N/A

PRE-DIAGNOSTIC : None Pre-Diagnosis

BOWEL PREPARATION : Poor

TECHNIQUE : None

FINDINGS:

Anal canal:

Normal

Rectum:

Normal

Sigmoid Colon:

pedunculated polyp 40  
cm from AV

Descending Colon:

Normal

Splenic flexure:

Normal

Transverse Colon:

Normal

Hepatic flexure:

Normal

Ascending Colon:

-

Appendiceal Orifice:

-

Cecum:

-

Terminal ileum:

-

can not pass scope and polypectomy due to poor  
bowel prep.

POST-DIAGNOSTIC

K635 Colonic polyp

PROCEDURE

None Other Procedure

COMPLICATION : No Immediate Complication

ESTIMATED BLOOD LOSS : N/A

BLOOD TRANSFUSION : N/A

PLAN : N/A



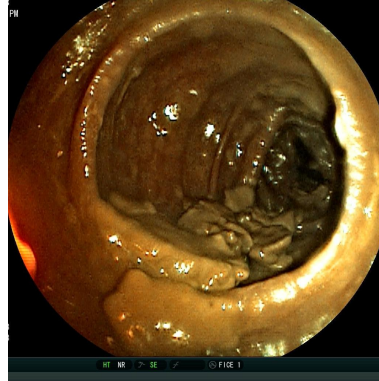

[1]Ascending Colon



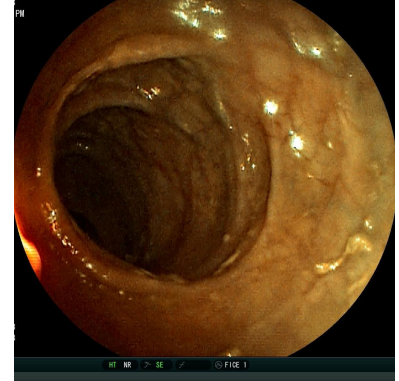

[2]Transverse Colon



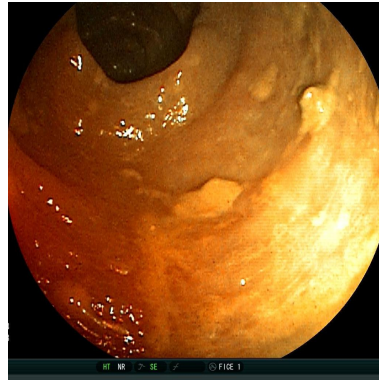

[3]Splenic flexure



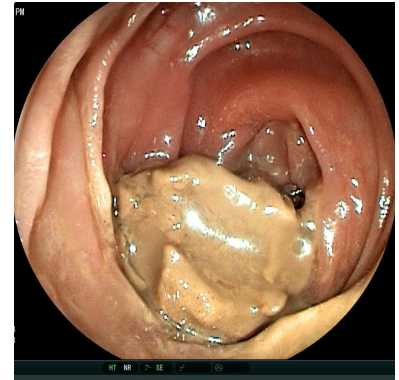

[4]Descending Colon



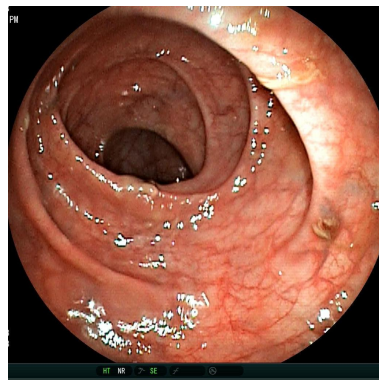

[5]Sigmoid Colon



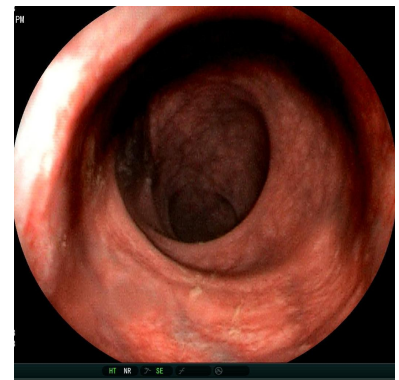

[6]Rectum

Signature

นพ.ศพลา อิมหมั่นงาน

Reported by EndoCAPTURE