



โรงพยาบาลชุมพล

2 หมู่ 15 ถนนชุมพล-ทางพาด ตำบล ชุมพล อำเภอชุมพล นครราชสีมา 30270

HN : 016400

Name : นางสาวคน ปัทมานัง

Gender : หญิง

Age : 69 ปี

Operation Date : 25-06-2568 (09:54:54)

โครงการคัดกรองมะเร็งลำไส้ (Colonoscopy Screening)

Screening Report (Colonoscopy)

ENDOSCOPIST

พ.ญ.วิษชุดา กลมอ่อน

ASSISTANTS

N/A

ATTENDENT

PATIENT IN: 09:54:54

OPERATION TIME : 09:54:54 - 10:05:25 (10 Minutes)

WITHDRAWAL TIME :

INSERTION TIME :

PLACE :

ENDOSCOPE USED : medica SN 00000 [medica]

BRIEF HISTORY : FOBT positive

INDICATION : Fit Positive

ANESTHESIA : Topical

MEDICATION : Pethidine
Diazepam

PRE-DIAGNOSTIC : LGIB

Boston Bowel Prep Score : -

BOWEL PREPARATION : Excellent

TECHNIQUE : None

FINDINGS:

Anal canal:	Normal
Rectum:	Normal
Sigmoid Colon:	Diverticulum
Descending Colon:	Normal
Splenic flexure:	Normal
Transverse Colon:	Normal
Hepatic flexure:	Normal
Ascending Colon:	Normal
Appendiceal Orifice:	Normal
Cecum:	Normal
Terminal ileum:	Normal

POST-DIAGNOSTIC

Diverticulum

PROCEDURE

4523 Colonoscopy

COMPLICATION : None Complication

ESTIMATED BLOOD LOSS : N/A

BLOOD TRANSFUSION : N/A

PLAN : N/A



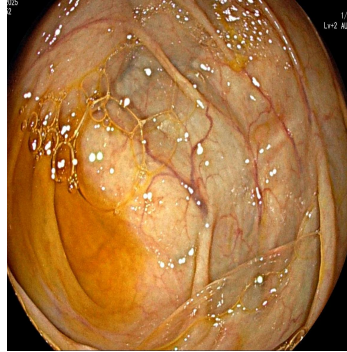

[1]Cecum



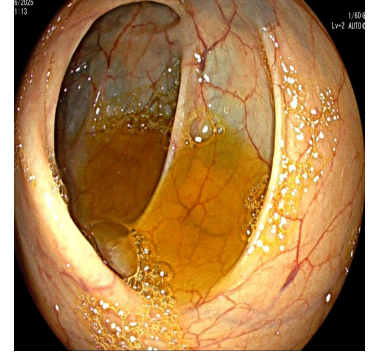

[2]Hepatic flexure



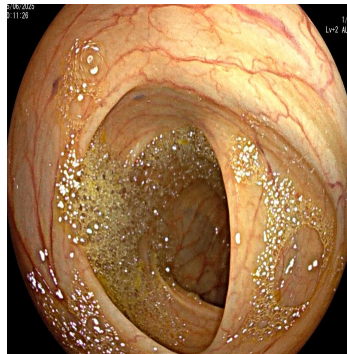

[3]Transverse Colon



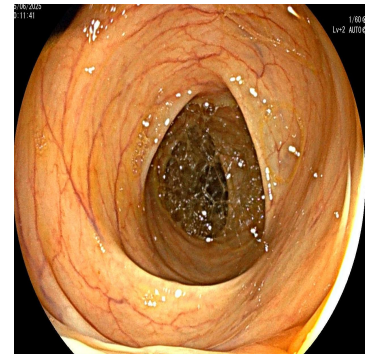

[4]Descending Colon



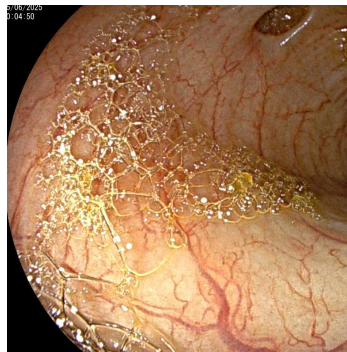

[5]Sigmoid Colon



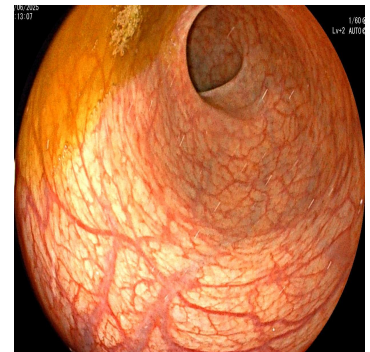

[6]Rectum

Signature

พ.ญ.วิษชุดา กลมอ่อน

Reported by EndoCAPTURE