



โรงพยาบาลชุมพวง

2 หมู่ 15 ถนนชุมพวง-ทางพาด ตำบล ชุมพวง อำเภอลำทะเมนชัย นครราชสีมา 30270

HN : 022468

Name : นายแดง สุขจิตร์พิมาย

Gender : ชาย

Age : 66 ปี

Operation Date : 25-06-2568 (12:19:15)

โครงการคัดกรองมะเร็งลำไส้ (Colonoscopy Screening)

Screening Report (Colonoscopy)

ENDOSCOPIST

นพ.อรรถพร ปฏิจวงศไพศาล

ASSISTANTS

N/A

ATTENDENT

PATIENT IN: 12:19:15

OPERATION TIME : 12:19:15 - 12:25:35 (6 Minutes)

WITHDRAWAL TIME :

INSERTION TIME :

PLACE :

ENDOSCOPE USED : medica SN 00000 [medica]

BRIEF HISTORY : FIT+

INDICATION : Fit Positive

ANESTHESIA : N/A

MEDICATION : N/A

PRE-DIAGNOSTIC : FIT+

Boston Bowel Prep Score : -

BOWEL PREPARATION : Excellent

TECHNIQUE : None

FINDINGS:

Anal canal:	Normal
Rectum:	Normal
Sigmoid Colon:	Normal
Descending Colon:	Normal
Splenic flexure:	Normal
Transverse Colon:	Normal
Hepatic flexure:	Normal
Ascending Colon:	Normal
Appendiceal Orifice:	Normal
Cecum:	Normal
Terminal ileum:	Normal

POST-DIAGNOSTIC

Normal Colonoscopy

PROCEDURE

4523 Colonoscopy

COMPLICATION : No Immediate Complication

ESTIMATED BLOOD LOSS : N/A

BLOOD TRANSFUSION : N/A

PLAN : N/A



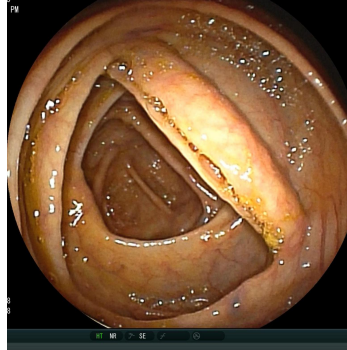

[1]Cecum



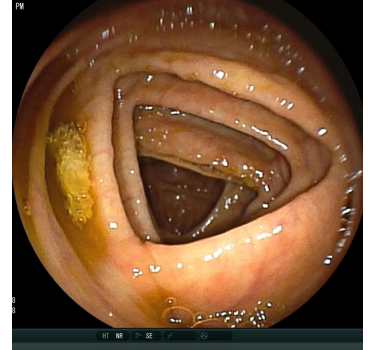

[2]Hepatic flexure



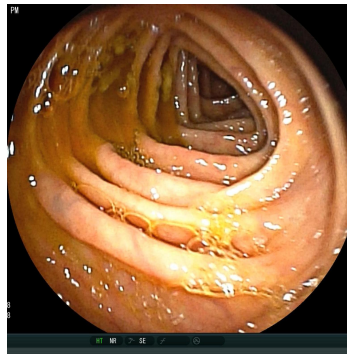

[3]Transverse Colon



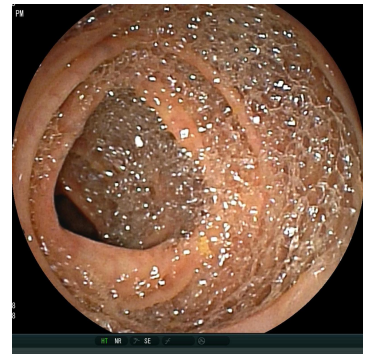

[4]Splenic flexure



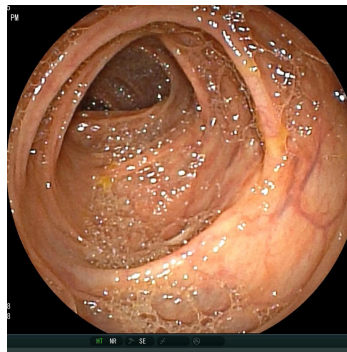

[5]Descending Colon



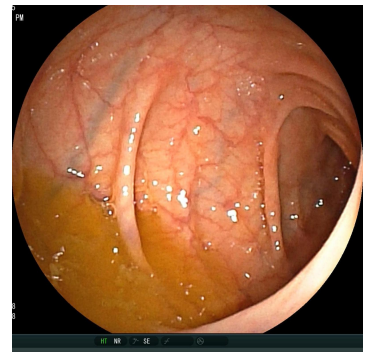

[6]Sigmoid Colon



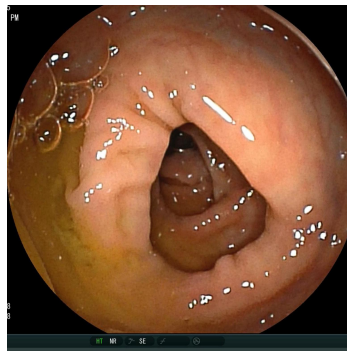

[7]Sigmoid Colon



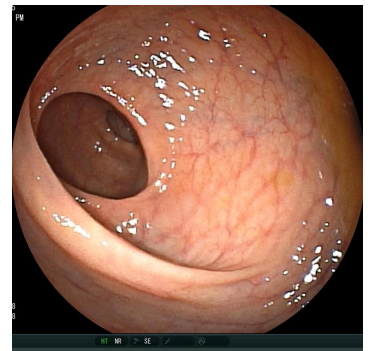

[8]Rectum

Signature

นพ.อรรถพร ปฏิจวงศไพศาล

Reported by EndoCAPTURE