



โรงพยาบาลชุมพวง

2 หมู่ 15 ถนนชุมพวง-ทางพาด ตำบล ชุมพวง อำเภอชุมพวง นครราชสีมา
30270

HN : 036751

Name : นายลอย ทองคร่ำ

Gender : ชาย

Age : 70 ปี

Operation Date : 25-06-2568 (10:14:09)

โครงการคัดกรองมะเร็งลำไส้ (Colonoscopy Screening)

Screening Report (Colonoscopy)

ENDOSCOPIST

นพ.สรต คงเมือง

ASSISTANTS

N/A

ATTENDENT

PATIENT IN: 10:14:09

OPERATION TIME : 10:14:09 - 10:39:22 (25
Minutes)

WITHDRAWAL TIME :

INSERTION TIME :

PLACE : Station02

ENDOSCOPE USED : medica SN 00000 [medica]

BRIEF HISTORY :

INDICATION : CRC screening

ANESTHESIA : N/A

MEDICATION : N/A

Boston Bowel Prep Score : -

BOWEL PREPARATION : Excellent

TECHNIQUE : None

FINDINGS:

Anal canal:

Normal

Rectum:

Normal

Sigmoid Colon:

Colonic polyp NICE II 0.5
cm x1 40 Cm from AV

Descending Colon:

Colonic polyp NICE II 0.5
cm x2 60 Cm from AV

Splenic flexure:

Normal

Transverse Colon:

Normal

Hepatic flexure:

Normal

Ascending Colon:

Normal

Appendiceal Orifice:

Normal

Cecum:

Normal

Terminal ileum:

N/A

POST-DIAGNOSTIC

K635 Colonic polyp

PROCEDURE

4523 Colonoscopy

Polypectomy with Hot snare Adrenalin injection

1 ml. Hemoclip 1 pcs.

COMPLICATION : None Complication

ESTIMATED BLOOD LOSS : N/A

BLOOD TRANSFUSION : N/A

PLAN : N/A



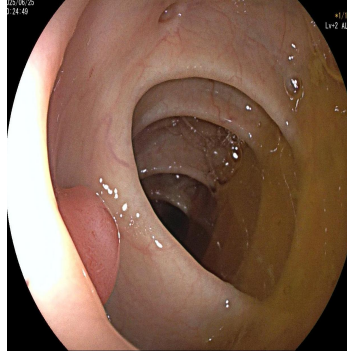

[1]



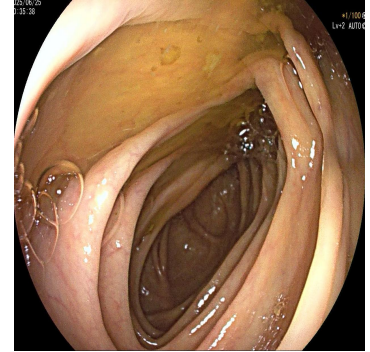

[2]



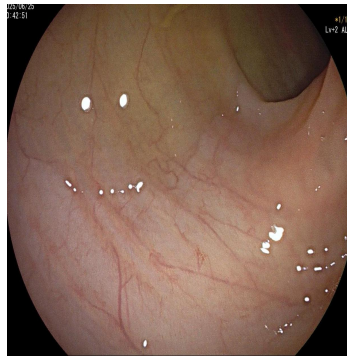

[3]



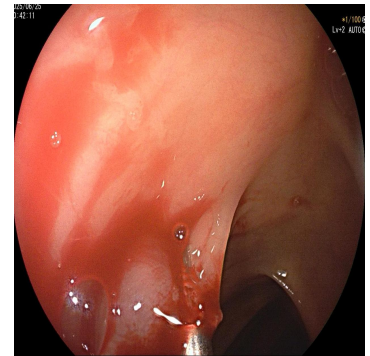

[4]



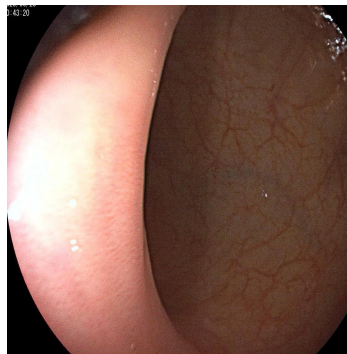

[5]



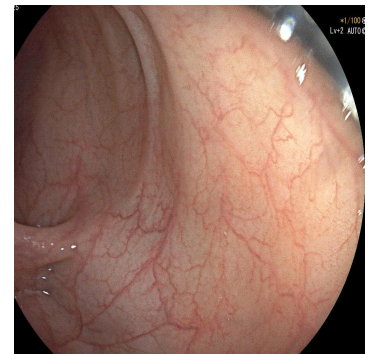

[6]



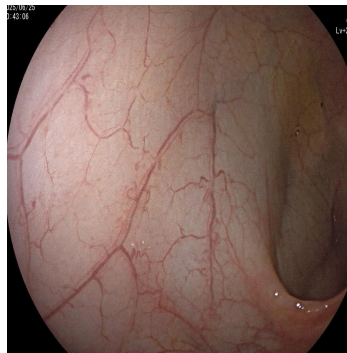

[7]



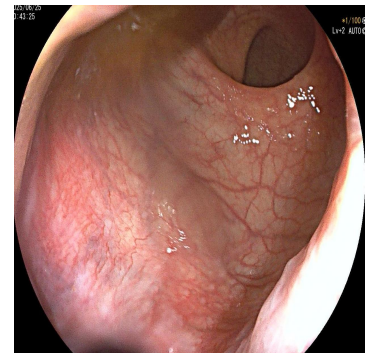

[8]

Signature

นพ.สรต คงเมือง

Reported by EndoCAPTURE