



โรงพยาบาลชุมพล

2 หมู่ 15 ถนนชุมพล-ทางพาด ตำบล ชุมพล อำเภอชุมพล นครราชสีมา
30270

HN : 062960

Name : นางเลียบ คำคุ้ม

Gender : หญิง

Age : 69 ปี

Operation Date : 24-06-2568 (10:18:48)

โครงการคัดกรองมะเร็งลำไส้ (Colonoscopy Screening) Screening Report (Colonoscopy)

ENDOSCOPIST

นพ.รชต คงเมือง

ASSISTANTS

N/A

ATTENDENT

PATIENT IN: 10:18:48

OPERATION TIME : 10:18:48 - 00000000 (618
Minutes)

WITHDRAWAL TIME :

INSERTION TIME :

PLACE : Station02

ENDOSCOPE USED : medica SN 00000 [medica]

BRIEF HISTORY :

INDICATION : CRC screening

ANESTHESIA : N/A

MEDICATION : N/A

Boston Bowel Prep Score : -

BOWEL PREPARATION : Good

TECHNIQUE : None

FINDINGS:

Anal canal:

Normal

Rectum:

Rectal polyp 20 cm from
AV

Sigmoid Colon:

Normal

Descending Colon:

Normal

Splenic flexure:

Normal

Transverse Colon:

Normal

Hepatic flexure:

Normal

Ascending Colon:

Normal

Appendiceal Orifice:

Normal

Cecum:

Normal

Terminal ileum:

Normal

POST-DIAGNOSTIC

K621 Rectal polyp

PROCEDURE

4542 Polypectomy

Hemoclip 1 pcs.

COMPLICATION : None Complication

ESTIMATED BLOOD LOSS : N/A

BLOOD TRANSFUSION : N/A

PLAN : N/A



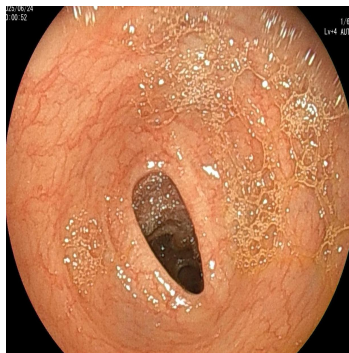

[1]Sigmoid Colon



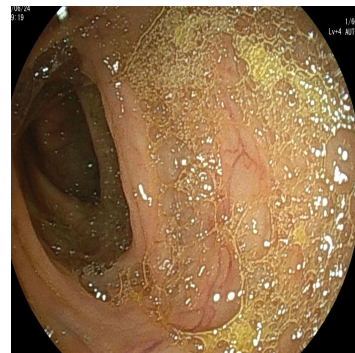

[2]Ascending Colon



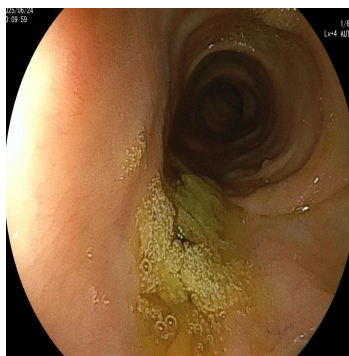

[3]Transverse Colon



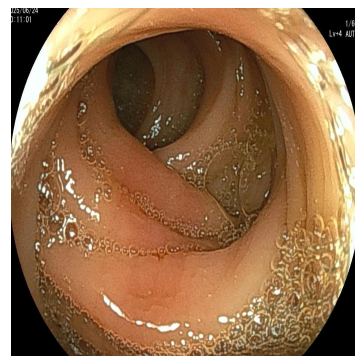

[4]



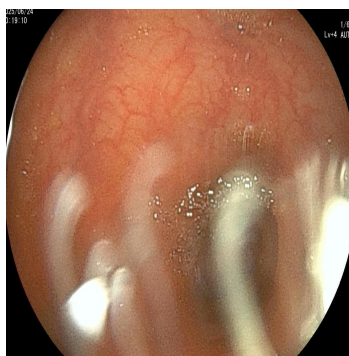

[5]



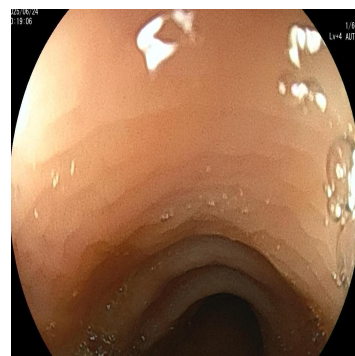

[6]



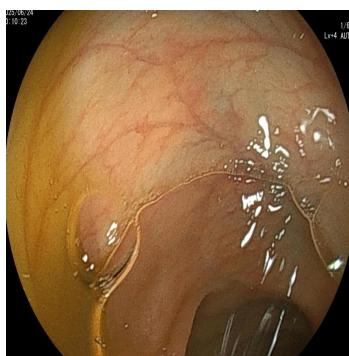

[7]Descending Colon



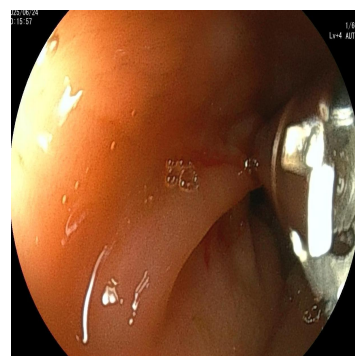

[8]Rectum

Signature

นพ.รชต คงเมือง

Reported by EndoCAPTURE