



โรงพยาบาลชุมพวง

2 หมู่ 15 ถนนชุมพวง-ทางพาด ตำบล ชุมพวง อำเภอลำทะเมนชัย นครราชสีมา 30270

HN : 087091

Name : นายปรีชา อินทร์เลียง

Gender : ชาย

Age : 63 ปี

Operation Date : 24-06-2568 (11:13:40)

โครงการคัดกรองมะเร็งลำไส้ (Colonoscopy Screening)

Screening Report (Colonoscopy)

ENDOSCOPIST

นพ.ศพว อิมหมั่นงาน

ASSISTANTS

N/A

ATTENDENT

PATIENT IN: 11:13:40

OPERATION TIME : 11:13:40 - 11:48:37 (34 Minutes)

WITHDRAWAL TIME :

INSERTION TIME :

PLACE :

ENDOSCOPE USED : medica SN 00000 [medica]

BRIEF HISTORY :

INDICATION : CRC screening

Fit Positive

ANESTHESIA : IV sedation

MEDICATION : N/A

Boston Bowel Prep Score : -

BOWEL PREPARATION : Excellent

TECHNIQUE : None

FINDINGS:

Rectum: colonic polyp 10 cm from AV

Sigmoid Colon: colonic polyp 70 cm from AV

Splenic flexure: colonic polyp 70 cm from AV

Hepatic flexure: colonic polyp 130 cm from AV

POST-DIAGNOSTIC

K635 Colonic polyp

PROCEDURE

4542 Polypectomy

COMPLICATION : None Complication

ESTIMATED BLOOD LOSS : N/A

BLOOD TRANSFUSION : N/A

PLAN : N/A



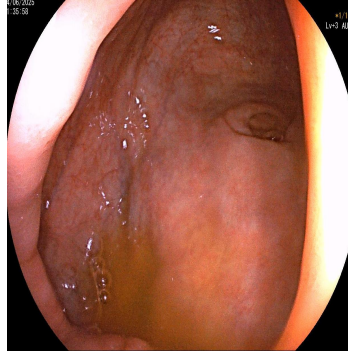

[1]Cecum



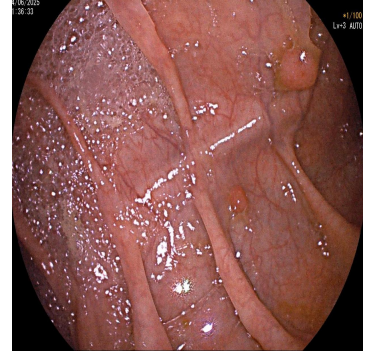

[2]Hepatic flexure



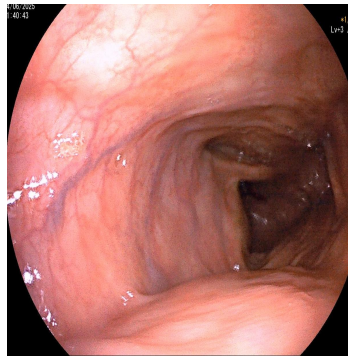

[3]Transverse Colon



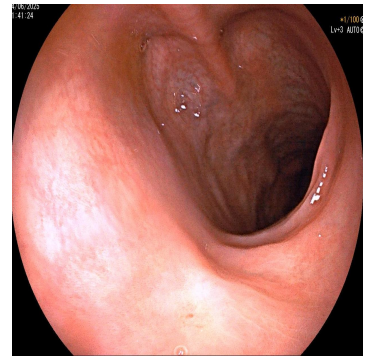

[4]Splenic flexure



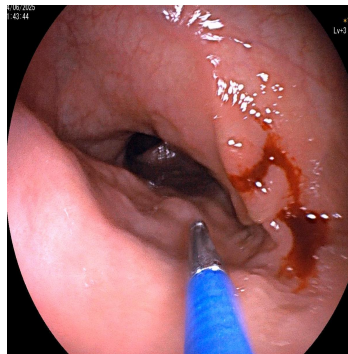

[5]Descending Colon



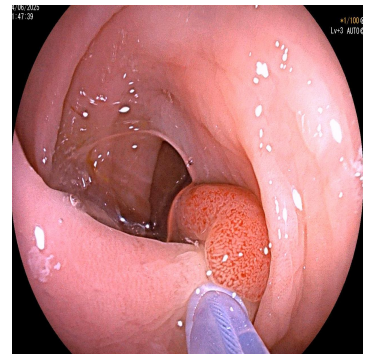

[6]Sigmoid Colon



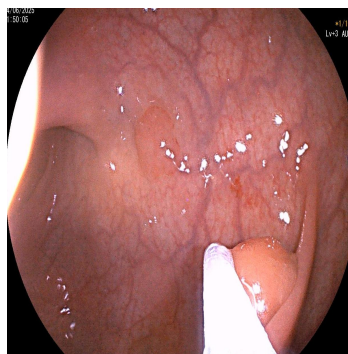

[7]Rectum



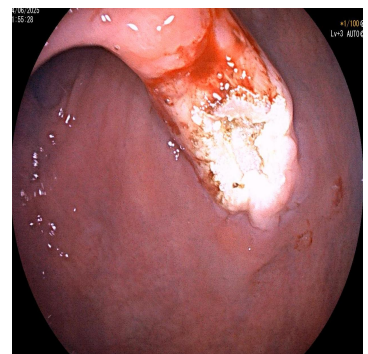

[8]Rectum

Signature

นพ.ศพว อิมหมั่นงาน

Reported by EndoCAPTURE