



โรงพยาบาลชุมพล

2 หมู่ 15 ถนนชุมพล-ทางพาด ตำบล ชุมพล อำเภอลำทะเมนชัย นครราชสีมา 30270

HN : 116392

Name : น.ส.นกแก้ว สายเพ็ช

Gender : ชาย

Age : 61 ปี

Operation Date : 24-06-2568 (12:48:10)

## โครงการคัดกรองมะเร็งลำไส้ (Colonoscopy Screening)

### Screening Report (Colonoscopy)

#### ENDOSCOPIST

นพ.อรรถพร ปฏินันท์ไพศาล

#### ASSISTANTS

N/A

#### ATTENDENT

PATIENT IN: 12:48:10

OPERATION TIME : 12:48:10 - 13:02:17 ( 14 Minutes )

WITHDRAWAL TIME :

INSERTION TIME :

PLACE :

ENDOSCOPE USED : medica SN 00000 [medica]

BRIEF HISTORY : FIT+

INDICATION : Fit Positive

ANESTHESIA : IV sedation

MEDICATION : N/A

PRE-DIAGNOSTIC : FIT+

Boston Bowel Prep Score : -

BOWEL PREPARATION : Excellent

TECHNIQUE : None

#### FINDINGS:

|                      |                  |
|----------------------|------------------|
| Anal canal:          | Normal           |
| Rectum:              | Normal           |
| Sigmoid Colon:       | sessile at 30 cm |
| Descending Colon:    | Normal           |
| Splenic flexure:     | Normal           |
| Transverse Colon:    | Normal           |
| Hepatic flexure:     | Normal           |
| Ascending Colon:     | Normal           |
| Appendiceal Orifice: | Normal           |
| Cecum:               | Normal           |
| Terminal ileum:      | Normal           |

#### POST-DIAGNOSTIC

K635 Colonic polyp  
PROCEDURE

4523 Colonoscopy

4542 Polypectomy

COMPLICATION : No Immediate Complication

ESTIMATED BLOOD LOSS : N/A

BLOOD TRANSFUSION : N/A

PLAN : N/A



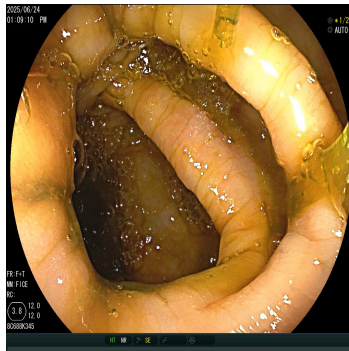

[1]Cecum



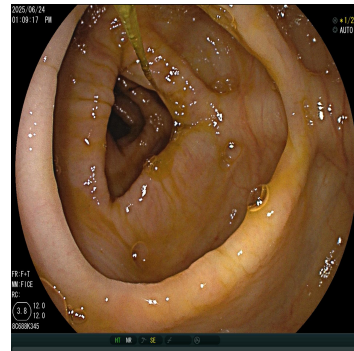

[2]Ascending Colon



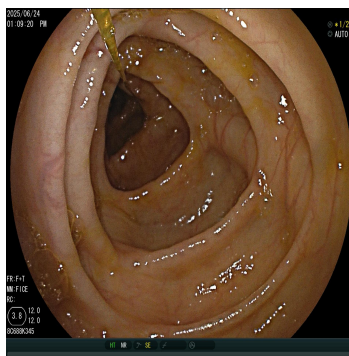

[3]Hepatic flexure



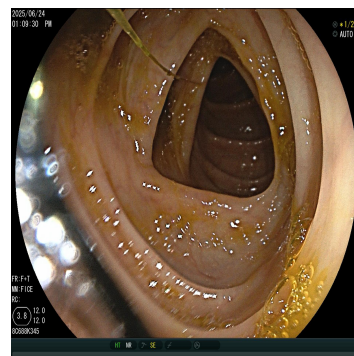

[4]Transverse Colon



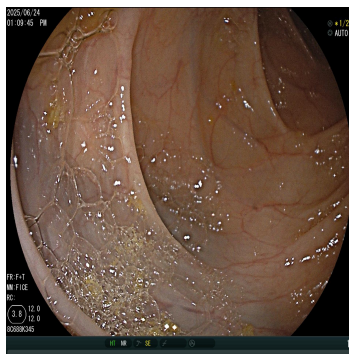

[5]Splenic flexure



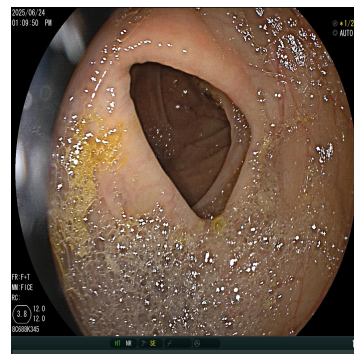

[6]Descending Colon



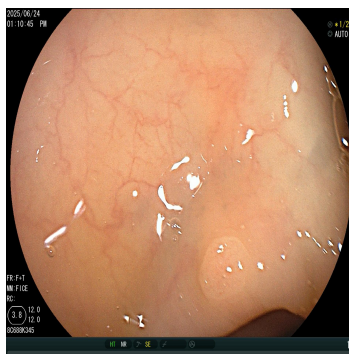

[7]Sigmoid Colon



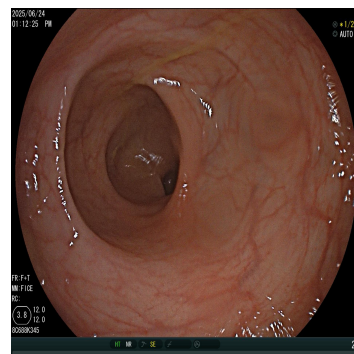

[8]Rectum

Signature \_\_\_\_\_ นพ.อรรถพร ปฏินันท์ไพศาล

Reported by EndoCAPTURE