



โรงพยาบาลชุมพวง

2 หมู่ 15 ถนนชุมพวง-ทางพาด ตำบล ชุมพวง อำเภอชุมพวง นครราชสีมา 30270

HN : 199077

Name : นายอภิสิทธิ์ ปะกาเส

Gender : ชาย

Age : 62 ปี

Operation Date : 24-06-2568 (12:48:18)

โครงการคัดกรองมะเร็งลำไส้ (Colonoscopy Screening)

Screening Report (Colonoscopy)

ENDOSCOPIST

นพ.สรต คงเมือง

ASSISTANTS

N/A

ATTENDENT

PATIENT IN: 12:48:18

OPERATION TIME : 12:48:18 - 12:57:46 (9 Minutes)

WITHDRAWAL TIME :

INSERTION TIME :

PLACE : Station02

ENDOSCOPE USED : medica SN 00000 [medica]

BRIEF HISTORY :

INDICATION : CRC screening

ANESTHESIA : N/A

MEDICATION : N/A

Boston Bowel Prep Score : -

BOWEL PREPARATION : Good

TECHNIQUE : None

FINDINGS:

Anal canal:

Normal

Rectum:

Normal

Sigmoid Colon:

Colonic polyp 20 cm from AV Nice 2, small polyp NICE 1 *2 (1mm)

Descending Colon:

Normal

Splenic flexure:

Normal

Transverse Colon:

Normal

Hepatic flexure:

Normal

Ascending Colon:

Normal

Appendiceal Orifice:

Normal

Cecum:

Normal

Terminal ileum:

N/A

POST-DIAGNOSTIC

K635 Colonic polyp

PROCEDURE

Polypectomy with Hot snare Adrenalin injection 1 ml.

COMPLICATION : None Complication

ESTIMATED BLOOD LOSS : N/A

BLOOD TRANSFUSION : N/A

PLAN : นัด colonoscopy ซ้ำ 1 ปี



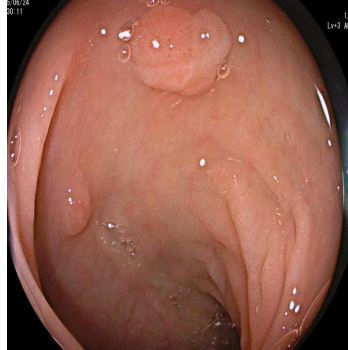

[1]



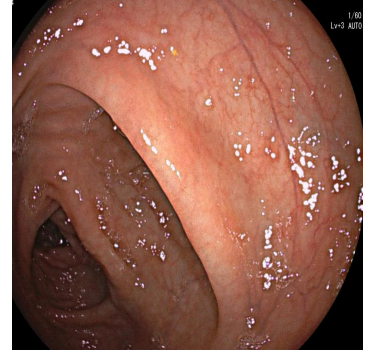

[2]



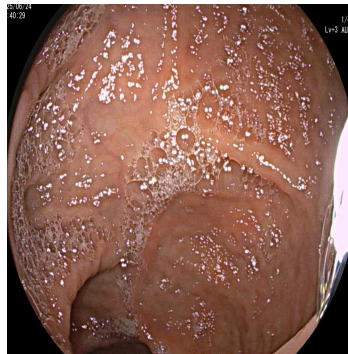

[3]



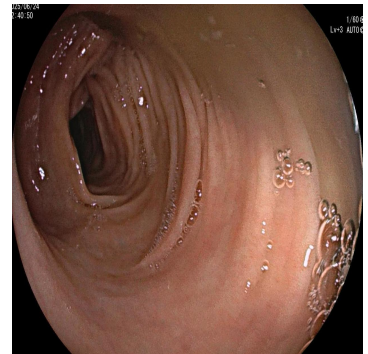

[4]



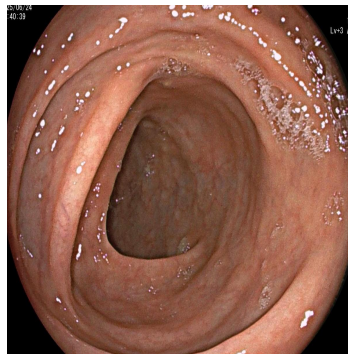

[5]



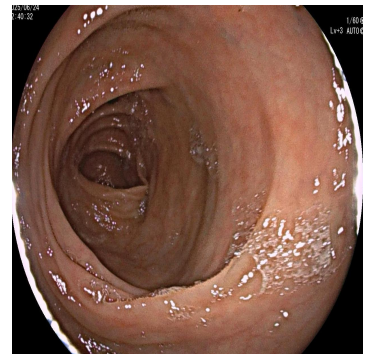

[6]



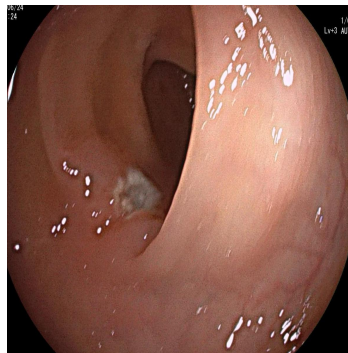

[7]



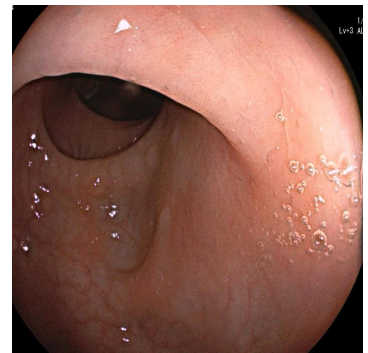

[8]

Signature

นพ.สรต คงเมือง

Reported by EndoCAPTURE