



โรงพยาบาลสูงเนิน

280 ถนน มิตรสัมพันธ์ ตำบล สูงเนิน
อำเภอสูงเนิน นครราชสีมา 30170

HN : 000161301

Name : นางทองมิ่ง จอสูงเนิน

Age : 01-01-1963 (62 ปี)

Operation Date : 01-04-2568 09:42:09

Treatment Coverage :

AN :

Gender: Female

Location :

โครงการคัดกรองมะเร็งลำไส้

(Colonoscopy Screening)

Screening Report (Colonoscopy)

ENDOSCOPIST

พญ.พิชชา เหลืองเจริญทิพย์

ASSISTANTS

N/A

ATTENDENT

PATIENT IN: 09:42:09

OPERATION TIME : 09:42:09 - 10:00:05 (17
Minutes)

WITHDRAWAL TIME : - 10:00:05 (600 Minutes)

INSERTION TIME : 09:42:09 - 00000000 (582
Minutes)

PLACE :

ENDOSCOPE USED : medica SN 00000 [medica]

BRIEF HISTORY : CRC screening

INDICATION :

ANESTHESIA : IV sedation

MEDICATION : N/A

PRE-DIAGNOSTIC :

BOWEL PREPARATION : Excellent

TECHNIQUE : None

FINDINGS:

Anal canal:	Normal
Rectum:	Normal
Sigmoid Colon:	Normal
Descending Colon:	Normal
Splenic flexure:	Normal
Transverse Colon:	Normal
Hepatic flexure:	Normal
Ascending Colon:	Normal
Appendiceal Orifice:	Normal
Cecum:	Normal
Terminal ileum:	Normal

POST-DIAGNOSTIC

Normal

PROCEDURE

4523 Colonoscopy

COMPLICATION : None Complication

ESTIMATED BLOOD LOSS : N/A

BLOOD TRANSFUSION : N/A

PLAN : N/A



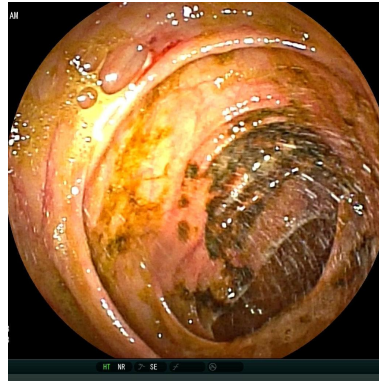

[1]Cecum



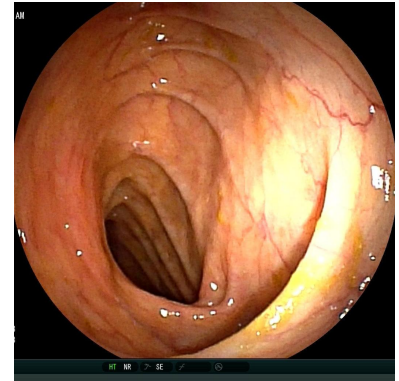

[2]



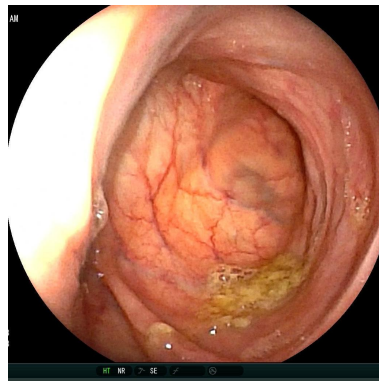

[3]



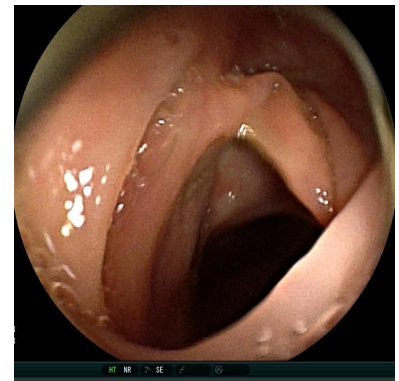

[4]



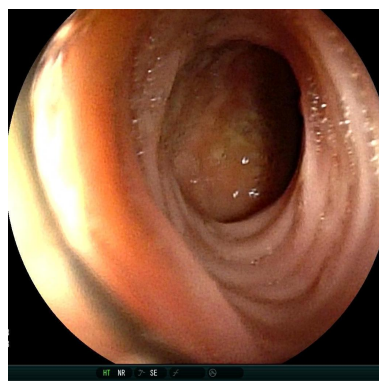

[5]



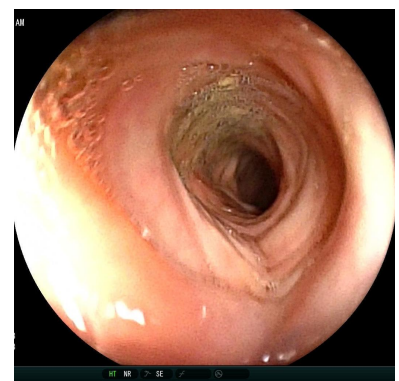

[6]



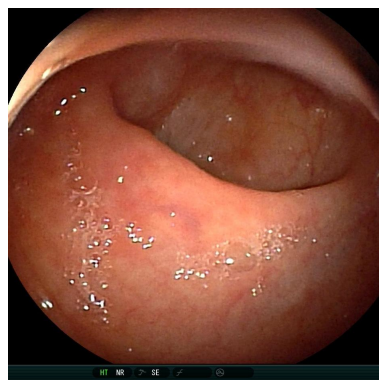

[7]



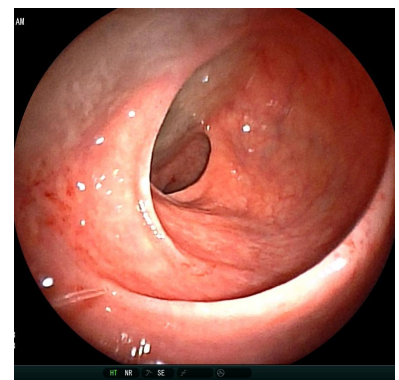

[8]

Signature

พญ.พิชชา เหลืองเจริญทิพย์

Reported by EndoCAPTURE