



โรงพยาบาลขามทะเลสอ

198 ถนนโคกกรด-โนนไทย ตำบล
ขามทะเลสอ อำเภอ ขามทะเลสอ
นครราชสีมา 30280

HN : 0001865

Name : นายกิตติ เปรื่องสันเทียะ
Age : 01-01-1972 (53 ปี)

AN :

Gender: Male
Location :

โครงการคัดกรองมะเร็งลำไส้

(Colonoscopy Screening)

Screening Report (Colonoscopy)

Operation Date : 03-03-2568 13:01:39

Treatment Coverage :

ENDOSCOPIST

พญ.พณิตา เพียรษ์

ASSISTANTS

N/A

ATTENDENT

PATIENT IN: 13:01:39

OPERATION TIME : 13:01:39 - 13:47:21 (45
Minutes)

WITHDRAWAL TIME : - 13:47:21 (827 Minutes)

INSERTION TIME : 13:01:39 - 00000000 (781
Minutes)

PLACE :

ENDOSCOPE USED : medica SN 00000 [medica]

BRIEF HISTORY :

INDICATION : Fit Positive

ANESTHESIA : IV sedation

MEDICATION : N/A

BOWEL PREPARATION : Good

TECHNIQUE : None

FINDINGS:

Anal canal:

Unremarkable

Rectum:

Unremarkable

Sigmoid Colon:

Polyp 7mm s/p
polypectomy 30 cm from
AV

Descending Colon:

Polyp 5 mm s/p
polypectomy 40 cm from
AV

Splenic flexure:

Polyp 5 mm s/p
polypectomy 70 cm from
AV

Transverse Colon:

Polyp 5 mm s/p
polypectomy 90 cm from
AV

Hepatic flexure:

Polyp 5 mm s/p
polypectomy 100 cm from
AV

Ascending Colon:

Unremarkable

Appendiceal Orifice:

Unremarkable

Cecum:

Unremarkable

Terminal ileum:

Unremarkable

POST-DIAGNOSTIC

K635 Colonic polyp

PROCEDURE

4542 Polypectomy

Hemoclip 1 pcs.

COMPLICATION : No Immediate Complication

ESTIMATED BLOOD LOSS : 2 ml.

BLOOD TRANSFUSION : - ml.

PLAN : N/A



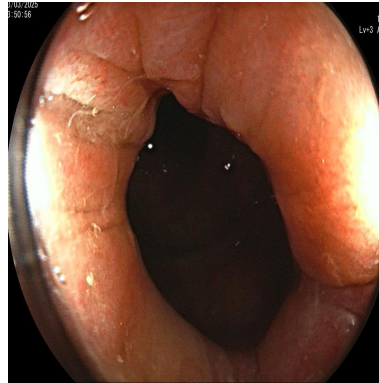

[1]Anal canal



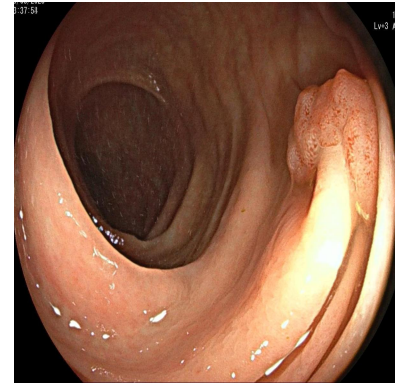

[2]Sigmoid Colon



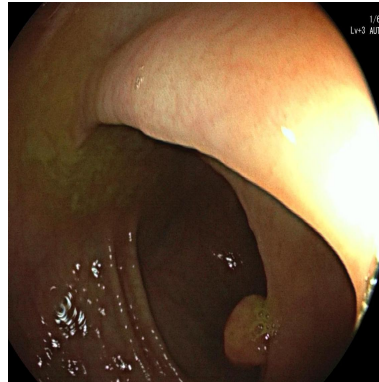

[3]Hepatic flexure



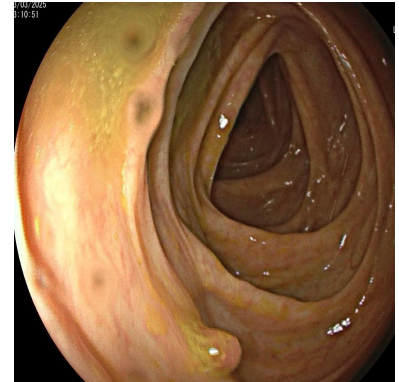

[4]Transverse Colon



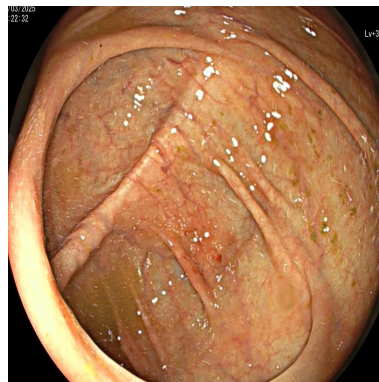

[5]Cecum



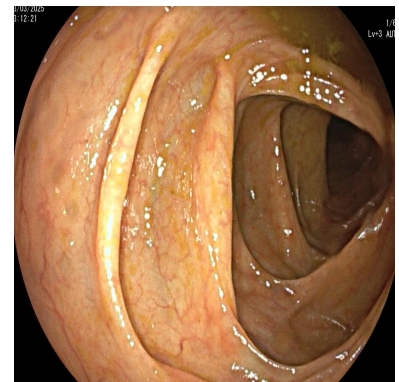

[6]Transverse Colon



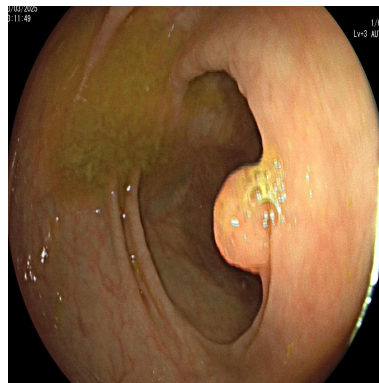

[7]Splenic flexure



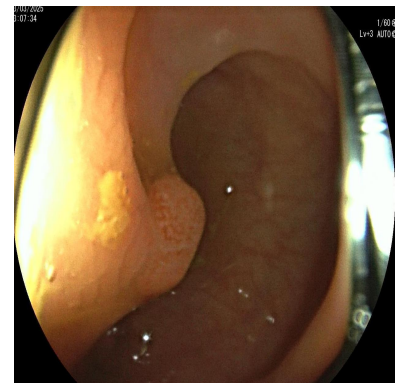

[8]Descending Colon

Signature

with

พญ.พณิตา เพียรษ์

Reported by EndoCAPTURE