



โรงพยาบาลขามทะเลสอ

198 ถนนโคกกรด-โนนไทย ตำบล
ขามทะเลสอ อำเภอ ขามทะเลสอ
นครราชสีมา 30280

HN : 0004429

Name : นางสาวทอง สีนสุวรรณ
Age : 01-01-1961 (64 ปี)

AN :

Gender: Female
Location :

โครงการคัดกรองมะเร็งลำไส้

(Colonoscopy Screening)

Operation Date : 03-03-2568 10:01:18

Treatment Coverage :

Screening Report (Colonoscopy)

ENDOSCOPIST

พญ.พณิตา เพียรษ์

ASSISTANTS

N/A

ATTENDENT

PATIENT IN: 10:01:18

OPERATION TIME : 10:01:18 - 10:09:49 (8 Minutes)

WITHDRAWAL TIME : - 10:09:49 (609 Minutes)

INSERTION TIME : 10:01:18 - 00000000 (601 Minutes)

PLACE :

ENDOSCOPE USED : medica SN 00000 [medica]

BRIEF HISTORY : FIT test positive

INDICATION : CRC screening

ANESTHESIA : IV sedation

MEDICATION : N/A

PRE-DIAGNOSTIC :

BOWEL PREPARATION : Good

TECHNIQUE : CO2 Sufflation

FINDINGS:

Anal canal:	Unremarkable
Rectum:	Unremarkable
Sigmoid Colon:	Unremarkable
Descending Colon:	Unremarkable
Splenic flexure:	Unremarkable
Transverse Colon:	Unremarkable
Hepatic flexure:	Unremarkable
Ascending Colon:	Unremarkable
Appendiceal Orifice:	Unremarkable
Cecum:	Unremarkable
Terminal ileum:	Unremarkable

POST-DIAGNOSTIC

Normal Colonoscopy

PROCEDURE

4523 Colonoscopy

SPECIMEN : - Bottle

COMPLICATION : No Immediate Complication

ESTIMATED BLOOD LOSS : 0 ml.

BLOOD TRANSFUSION : - ml.

PLAN : N/A



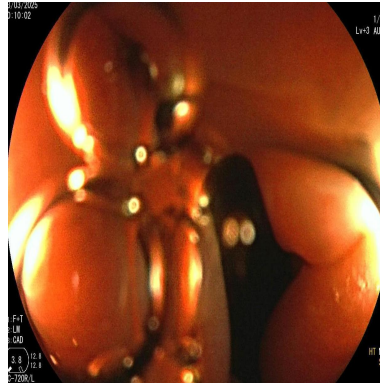

[1]Anal canal



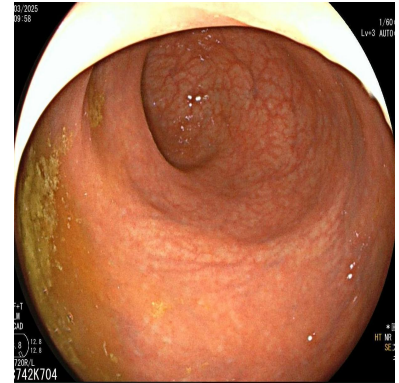

[2]Rectum



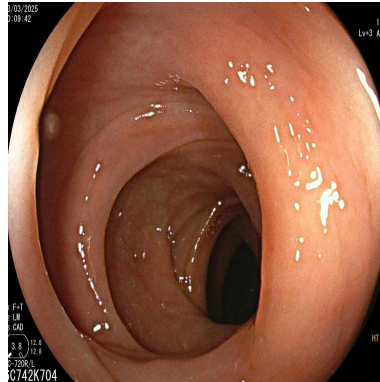

[3]Sigmoid Colon



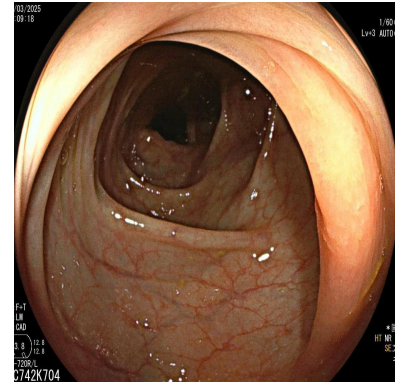

[4]Descending Colon



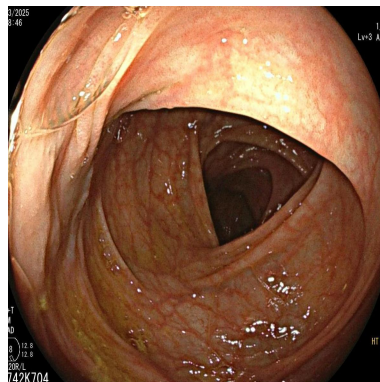

[5]Transverse Colon



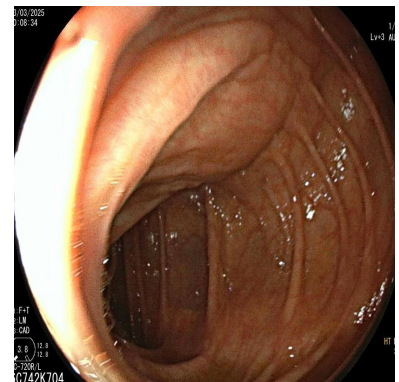

[6]Splenic flexure



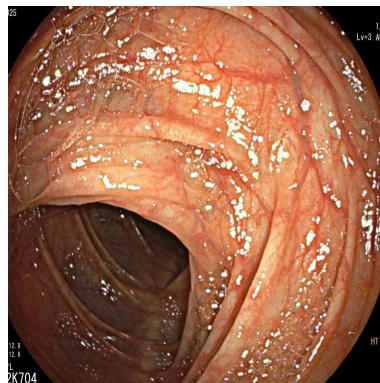

[7]Hepatic flexure



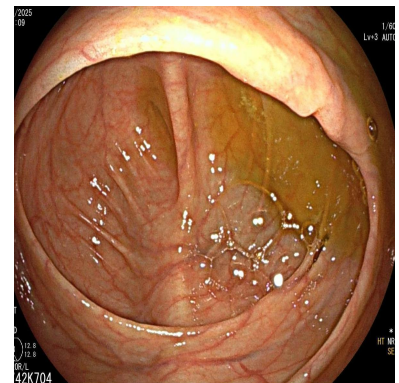

[8]Cecum

Signature

พญ.พณิตา เพียรษ์

พญ.พณิตา เพียรษ์

Reported by EndoCAPTURE