



โรงพยาบาลขามทะเลสอ

198 ถนนโคกกรด-โนนไทย ตำบล  
ขามทะเลสอ อำเภอ ขามทะเลสอ  
นครราชสีมา 30280

HN : 0004429

Name : นางสาวทอง สีนสุวรรณ  
Age : 01-01-1961 ( 64 ปี )

AN :

Gender: Female  
Location :

โครงการคัดกรองมะเร็งลำไส้

(Colonoscopy Screening)

Screening Report (Colonoscopy)

Operation Date : 03-03-2568 10:01:18

Treatment Coverage :

ENDOSCOPIST

พญ.พนิดา เพียรษ์

ASSISTANTS

N/A

ATTENDENT

PATIENT IN: 10:01:18

OPERATION TIME : 10:01:18 - 10:09:49 ( 8 Minutes )

WITHDRAWAL TIME : - 10:09:49 (609 Minutes)

INSERTION TIME : 10:01:18 - 00000000 ( 601 Minutes )

PLACE :

ENDOSCOPE USED : medica SN 00000 [medica]

BRIEF HISTORY : FIT test positive

INDICATION : CRC screening

ANESTHESIA : IV sedation

MEDICATION : N/A

PRE-DIAGNOSTIC :

BOWEL PREPARATION : Good

TECHNIQUE : CO2 Sufflation

FINDINGS:

|                      |              |
|----------------------|--------------|
| Anal canal:          | Unremarkable |
| Rectum:              | Unremarkable |
| Sigmoid Colon:       | Unremarkable |
| Descending Colon:    | Unremarkable |
| Splenic flexure:     | Unremarkable |
| Transverse Colon:    | Unremarkable |
| Hepatic flexure:     | Unremarkable |
| Ascending Colon:     | Unremarkable |
| Appendiceal Orifice: | Unremarkable |
| Cecum:               | Unremarkable |
| Terminal ileum:      | Unremarkable |

POST-DIAGNOSTIC

Normal Colonoscopy

PROCEDURE

4523 Colonoscopy

SPECIMEN : - Bottle

COMPLICATION : No Immediate Complication

ESTIMATED BLOOD LOSS : 0 ml.

BLOOD TRANSFUSION : - ml.

PLAN : N/A



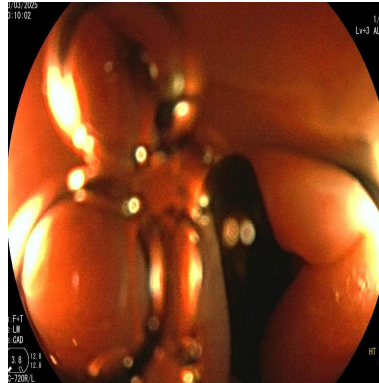

[1]Anal canal



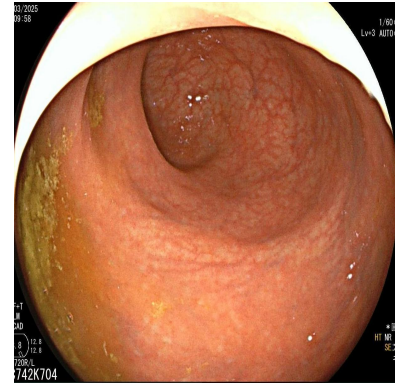

[2]Rectum



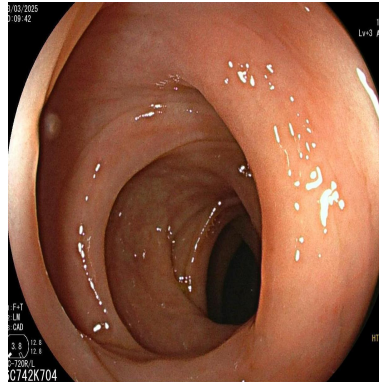

[3]Sigmoid Colon



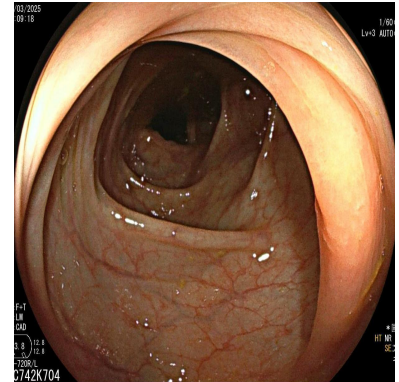

[4]Descending Colon



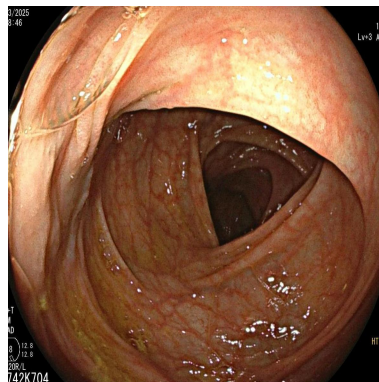

[5]Transverse Colon



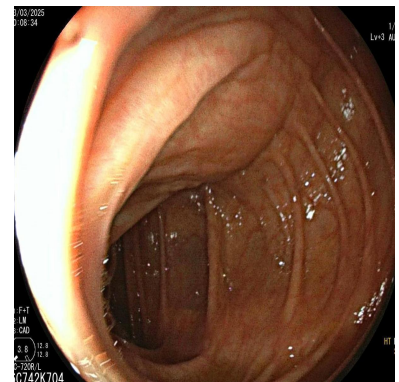

[6]Splenic flexure



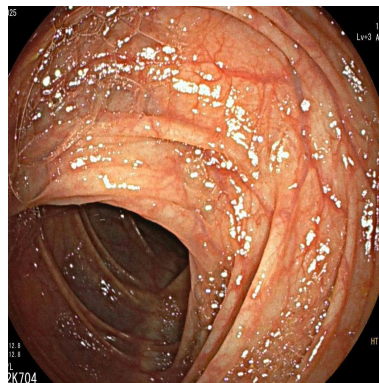

[7]Hepatic flexure



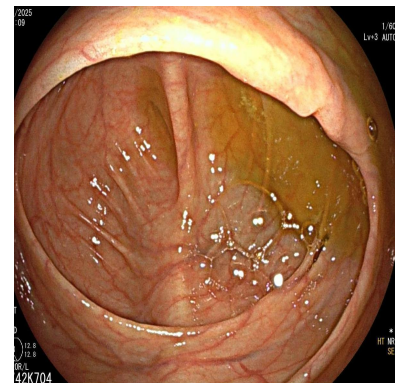

[8]Cecum

Signature

*พญ.พนิดา เพียรษ์*

พญ.พนิดา เพียรษ์

Reported by EndoCAPTURE