



โรงพยาบาลขามทะเลสอ

198 ถนนโคกกรวด-โนนไทย ตำบล
ขามทะเลสอ อำเภอ ขามทะเลสอ
นครราชสีมา 30280

HN : 0004523

Name : นายจำเนียร กาญจนพิมาย
Age : 01-01-1960 (65 ปี)

AN :

Gender: Male
Location :

โครงการคัดกรองมะเร็งลำไส้
(Colonoscopy Screening)

Operation Date : 03-03-2568 10:37:00
Treatment Coverage :

ENDOSCOPIST

ASSISTANTS

ATTENDENT

นางพนิดา เพ็ญรัช

N/A

นางพนิดา เพ็ญรัช

PATIENT IN: 10:37:00

OPERATION TIME : 10:37:00 - 10:48:49 (11
Minutes)

WITHDRAWAL TIME : - 10:48:49 (648 Minutes)

INSERTION TIME : 10:37:00 - 00000000 (637
Minutes)

PLACE :

ENDOSCOPE USED : medica SN 00000 [medica]

BRIEF HISTORY : FIT test positive

INDICATION : CRC screening

ANESTHESIA : IV sedation

MEDICATION : N/A

PRE-DIAGNOSTIC :

BOWEL PREPARATION : Good

TECHNIQUE : CO2 Sufflation

FINDINGS:

Anal canal:	Unremarkable
Rectum:	Unremarkable
Sigmoid Colon:	Unremarkable
Descending Colon:	Unremarkable
Splenic flexure:	Unremarkable
Transverse Colon:	Unremarkable
Hepatic flexure:	Unremarkable
Ascending Colon:	Unremarkable
Appendiceal Orifice:	Unremarkable
Cecum:	Unremarkable
Terminal ileum:	Unremarkable

POST-DIAGNOSTIC

Normal Colonoscopy

PROCEDURE

4523 Colonoscopy

COMPLICATION : No Immediate Complication

ESTIMATED BLOOD LOSS : N/A

BLOOD TRANSFUSION : N/A

PLAN : N/A



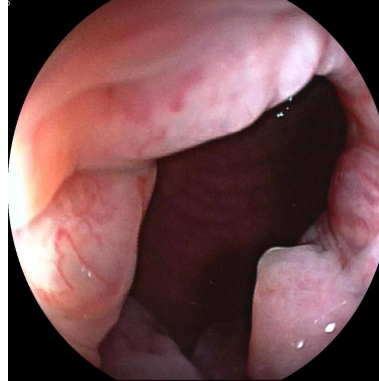

[1]Anal canal



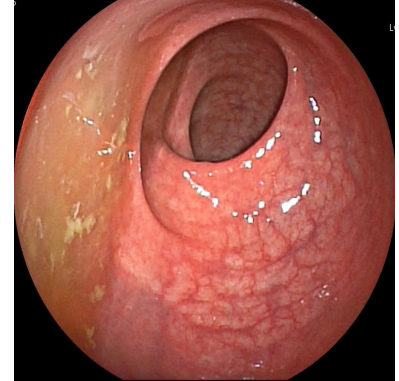

[2]Rectum



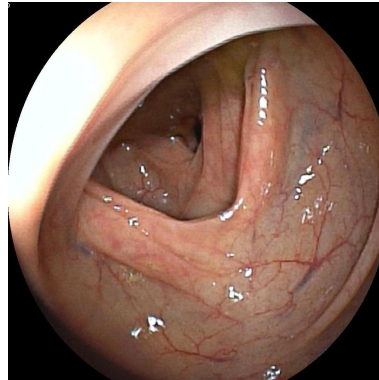

[3]Sigmoid Colon



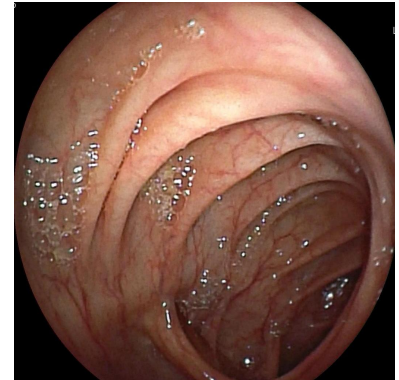

[4]Splenic flexure



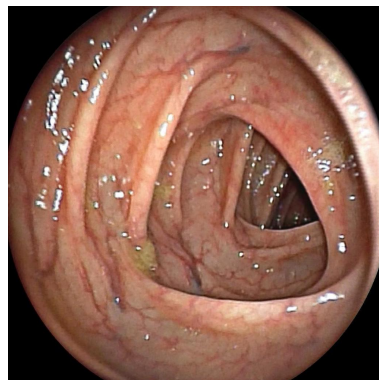

[5]Transverse Colon



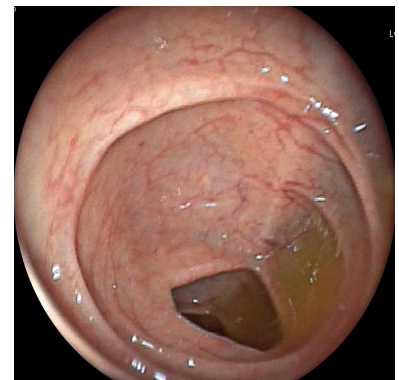

[6]Hepatic flexure



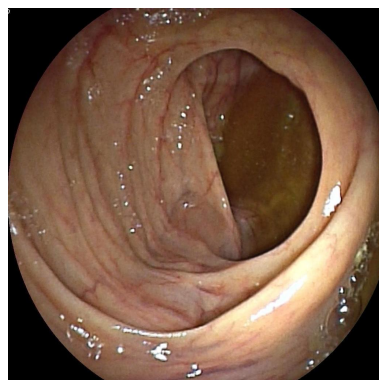

[7]Ascending Colon



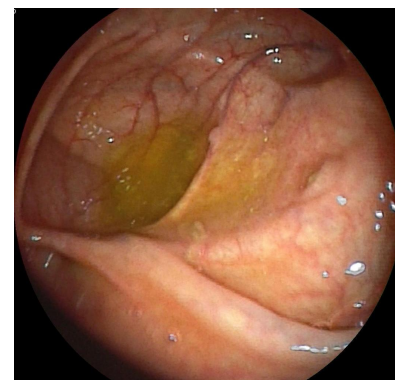

[8]Cecum

Signature

ว.ก.

นางพนิดา เพ็ญรัช

Reported by EndoCAPTURE