



โรงพยาบาลขามทะเลสอ

198 ถนนโคกกรด-โนนไทย ตำบล
ขามทะเลสอ อำเภอ ขามทะเลสอ
นครราชสีมา 30280

HN : 0005090

Name : นางจรัส ชีพันธุ์
Age : 01-01-1957 (68 ปี)

AN :

Gender: Female
Location :

โครงการคัดกรองมะเร็งลำไส้

(Colonoscopy Screening)

Screening Report (Colonoscopy)

Operation Date : 03-03-2568 12:33:23

Treatment Coverage :

ENDOSCOPIST

ASSISTANTS

ATTENDENT

นพ.อรรถพร ปฏิจงศ์ไพศาล

N/A

PATIENT IN: 12:33:23

OPERATION TIME : 12:33:23 - 12:42:55 (9 Minutes)

WITHDRAWAL TIME : - 12:42:55 (762 Minutes)

INSERTION TIME : 12:33:23 - 00000000 (753 Minutes)

PLACE : Station02

ENDOSCOPE USED : medica SN 00000 [medica]

BRIEF HISTORY : FIT+

INDICATION : Fit Positive

ANESTHESIA : IV sedation

MEDICATION : N/A

PRE-DIAGNOSTIC : FIT+

BOWEL PREPARATION : Excellent

TECHNIQUE : None

FINDINGS:

Anal canal:	Internal hemorrhoids
Rectum:	Normal
Sigmoid Colon:	Normal
Descending Colon:	Normal
Splenic flexure:	Normal
Transverse Colon:	Normal
Hepatic flexure:	Normal
Ascending Colon:	Normal
Appendiceal Orifice:	Normal
Cecum:	Normal
Terminal ileum:	Normal

POST-DIAGNOSTIC

I842 Internal hemorrhoids without
complication

PROCEDURE

4523 Colonoscopy

COMPLICATION : None Complication

ESTIMATED BLOOD LOSS : N/A

BLOOD TRANSFUSION : N/A

PLAN : N/A



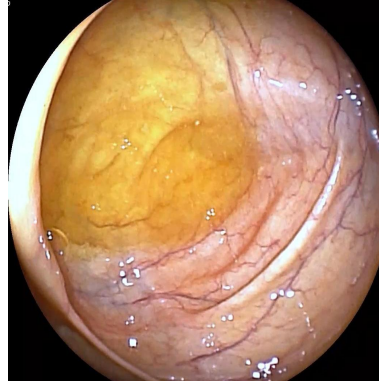

[1]Cecum



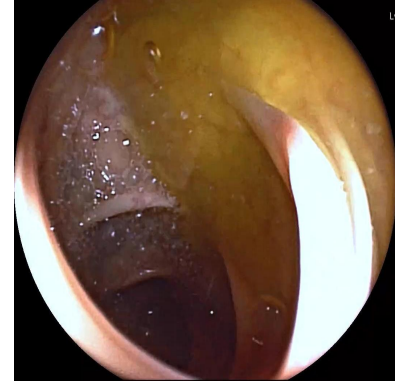

[2]Ascending Colon



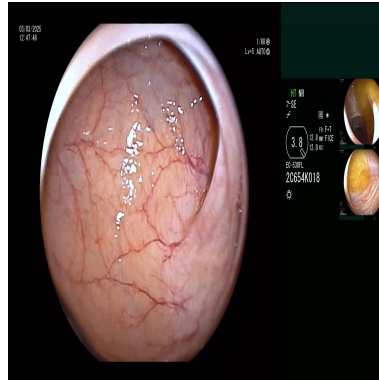

[3]Hepatic flexure



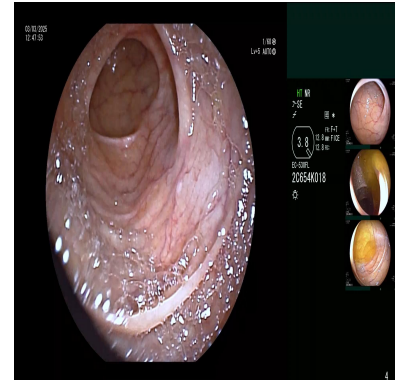

[4]Transverse Colon



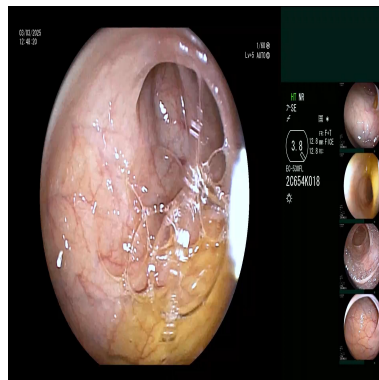

[5]Splenic flexure



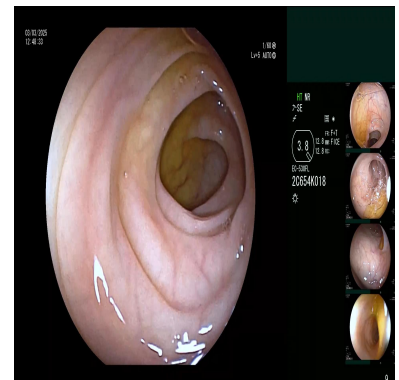

[6]Sigmoid Colon



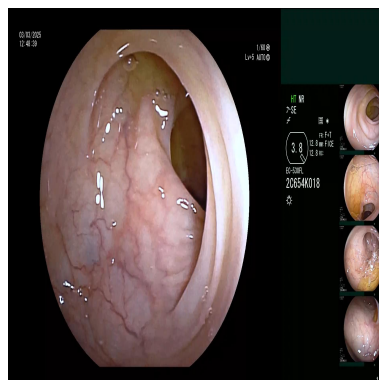

[7]Sigmoid Colon



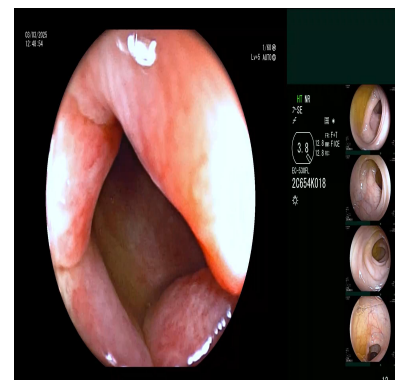

[8]Anal canal

Signature _____ นพ.อรรถพร ปฏิจงศ์ไพศาล

Reported by EndoCAPTURE