



โรงพยาบาลวชิรพยาบาล

198 ถนนโคกกรวด-โนนไทย ตำบล
วชิรพยาบาล อำเภอ วชิรพยาบาล
นครราชสีมา 30280

HN : 0005732

Name : นายณัฏ นิลพลกรัง
Age : 01-01-1956 (69 ปี)

AN :

Gender: Male
Location :

โครงการคัดกรองมะเร็งลำไส้

(Colonoscopy Screening)

Screening Report (Colonoscopy)

Operation Date : 03-03-2568 09:04:47

Treatment Coverage :

ENDOSCOPIST

ASSISTANTS

ATTENDENT

พ.อรรถพร ปฏินันท์ไพศาล

N/A

PATIENT IN: 09:04:47

OPERATION TIME : 09:04:47 - 09:13:44 (8 Minutes)

WITHDRAWAL TIME : - 09:13:44 (553 Minutes)

INSERTION TIME : 09:04:47 - 00000000 (544 Minutes)

PLACE : Station02

ENDOSCOPE USED : medica SN 00000 [medica]

BRIEF HISTORY : FIT+

INDICATION : CRC screening

ANESTHESIA : IV sedation

MEDICATION : N/A

PRE-DIAGNOSTIC : FIT+

BOWEL PREPARATION : Fair

TECHNIQUE : None

FINDINGS:

Anal canal: Normal

Rectum: Normal

Sigmoid Colon: small sessile polyp at 40 cm --> polypectomy

Descending Colon: Normal

Splenic flexure: Normal

Transverse Colon: Normal

Hepatic flexure: Normal

Ascending Colon: Normal

Appendiceal Orifice: Normal

Cecum: Normal

Terminal ileum: Normal

POST-DIAGNOSTIC

K635 Colonic polyp

PROCEDURE

4542 Polypectomy

COMPLICATION : None Complication

ESTIMATED BLOOD LOSS : N/A

BLOOD TRANSFUSION : N/A

PLAN : N/A



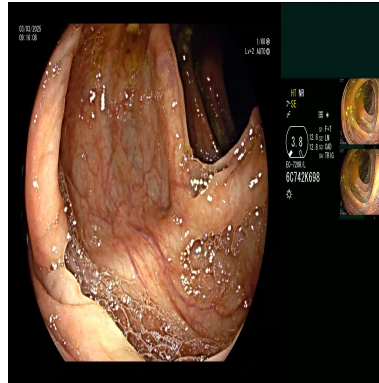

[1]Hepatic flexure



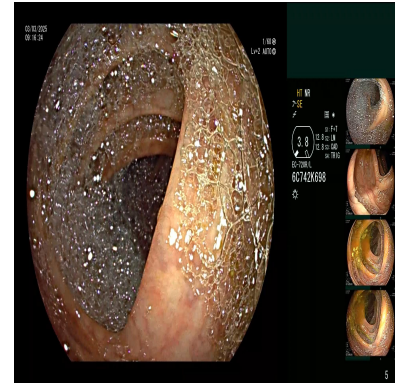

[2]Transverse Colon



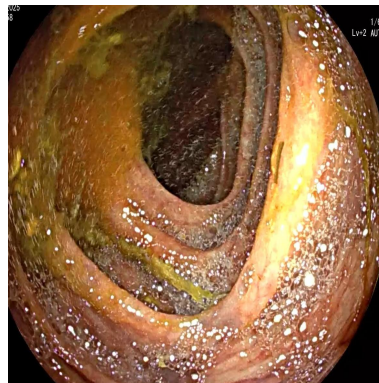

[3]Cecum



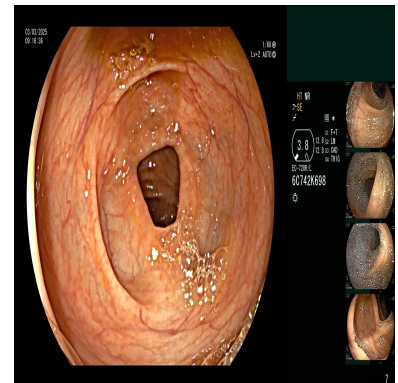

[4]Splenic flexure



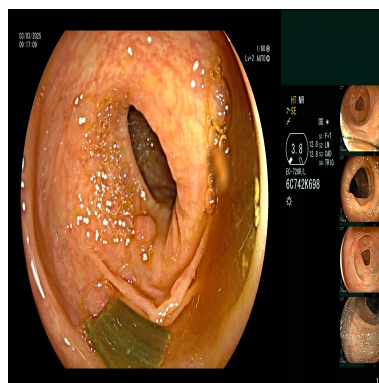

[5]Descending Colon



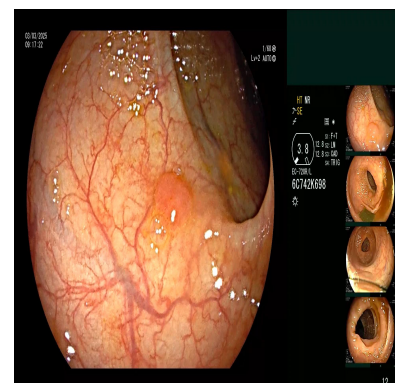

[6]Sigmoid Colon polyp



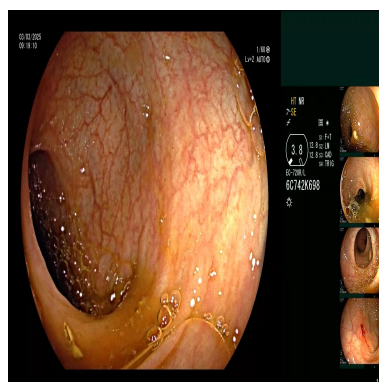

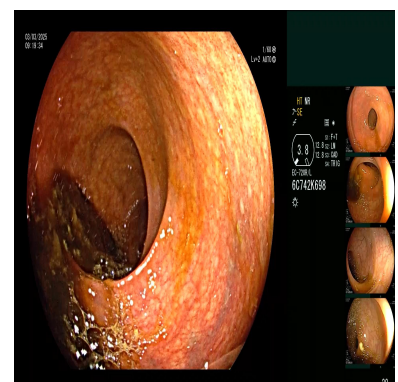

Signature

พ.อรรถพร ปฏินันท์ไพศาล

um
Reported by EndoCAPTURE