



โรงพยาบาลขามทะเลสอ

198 ถนนโคกกรด-โนนไทย ตำบล  
ขามทะเลสอ อำเภอ ขามทะเลสอ  
นครราชสีมา 30280

HN : 0045782

Name : น.ส.ณัฐนันท์ทิพย์ ปุ๊กสูงเนิน  
Age : 01-01-1972 ( 53 ปี )

AN :

Gender: Female  
Location :

โครงการคัดกรองมะเร็งลำไส้

(Colonoscopy Screening)

Screening Report (Colonoscopy)

Operation Date : 03-03-2568 11:07:57

Treatment Coverage :

ENDOSCOPIST

ASSISTANTS

ATTENDENT

นพ.กฤษฎาญ์ วีระเสถียร

N/A

PATIENT IN: 11:07:57

OPERATION TIME : 11:07:57 - 11:10:55 ( 2 Minutes )

WITHDRAWAL TIME : - 11:10:55 (670 Minutes)

INSERTION TIME : 11:07:57 - 00000000 ( 667 Minutes )

PLACE :

ENDOSCOPE USED : medica SN 00000 [medica]

BRIEF HISTORY : FOT+

INDICATION : CRC screening

ANESTHESIA : IV sedation

MEDICATION : N/A

PRE-DIAGNOSTIC : FOT+

BOWEL PREPARATION : Good

TECHNIQUE : None

FINDINGS:

|                      |        |
|----------------------|--------|
| Anal canal:          | Normal |
| Rectum:              | Normal |
| Sigmoid Colon:       | Normal |
| Descending Colon:    | Normal |
| Splenic flexure:     | Normal |
| Transverse Colon:    | Normal |
| Hepatic flexure:     | Normal |
| Ascending Colon:     | Normal |
| Appendiceal Orifice: | Normal |
| Cecum:               | Normal |
| Terminal ileum:      | Normal |

POST-DIAGNOSTIC

Normal Colonoscopy

PROCEDURE

4523 Colonoscopy

COMPLICATION : None Complication

ESTIMATED BLOOD LOSS : N/A

BLOOD TRANSFUSION : N/A

PLAN : N/A



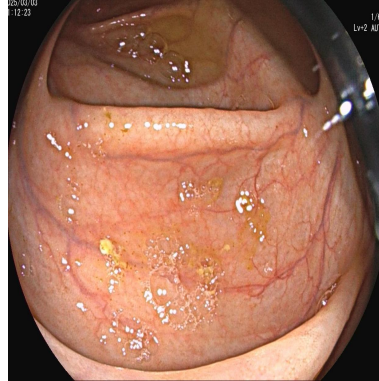

[1]



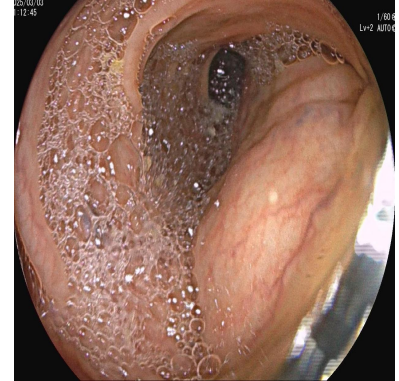

[2]



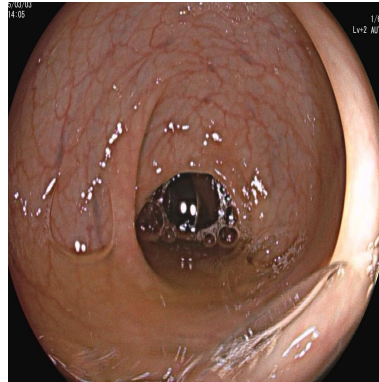

[3]



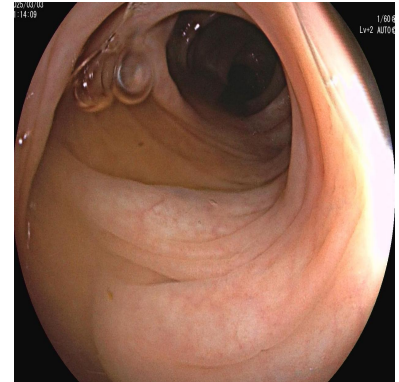

[4]



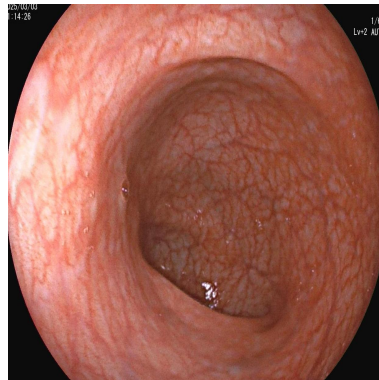

[5]



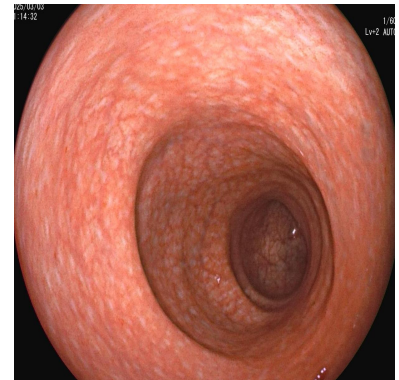

[6]



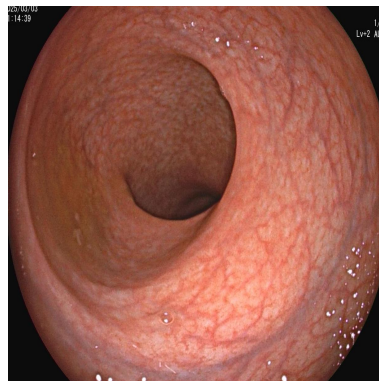

[7]

Signature

นพ.กฤษฎาญ์ วีระเสถียร

Reported by EndoCAPTURE