



โรงพยาบาลขามทะเลสอ

198 ถนนโคกกรด-โนนไทย ตำบล
ขามทะเลสอ อำเภอ ขามทะเลสอ
นครราชสีมา 30280

HN : 0051375

Name : นางบุญน้อม ชาญสูงเนิน
Age : 01-01-1968 (57 ปี)

AN :

Gender: Female
Location :

โครงการคัดกรองมะเร็งลำไส้
(Colonoscopy Screening)

Operation Date : 03-03-2568 10:41:42
Treatment Coverage :

ENDOSCOPIST

ASSISTANTS

ATTENDENT

นพ.กฤษฎาญ์ วีระเสถียร

N/A

PATIENT IN: 10:41:42

OPERATION TIME : 10:41:42 - 10:55:30 (13
Minutes)

WITHDRAWAL TIME : - 10:55:30 (655 Minutes)

INSERTION TIME : 10:41:42 - 00000000 (641
Minutes)

PLACE :

ENDOSCOPE USED : medica SN 00000 [medica]

BRIEF HISTORY : FOT+

INDICATION : CRC screening

ANESTHESIA : IV sedation

MEDICATION : N/A

PRE-DIAGNOSTIC : FOT+

BOWEL PREPARATION : Good

TECHNIQUE : None

FINDINGS:

Anal canal:	Normal
Rectum:	Normal
Sigmoid Colon:	Normal
Descending Colon:	Normal
Splenic flexure:	Normal
Transverse Colon:	Normal
Hepatic flexure:	Normal
Ascending Colon:	Normal
Appendiceal Orifice:	Normal
Cecum:	Normal
Terminal ileum:	Normal

POST-DIAGNOSTIC

Normal Colonoscopy

PROCEDURE

4523 Colonoscopy

COMPLICATION : None Complication

ESTIMATED BLOOD LOSS : N/A

BLOOD TRANSFUSION : N/A

PLAN : N/A



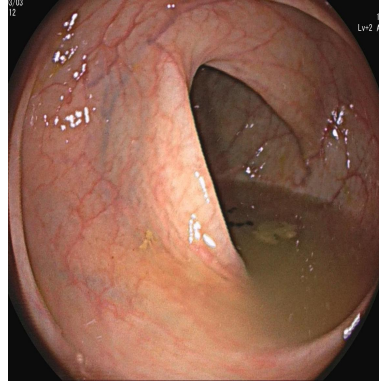

[1]



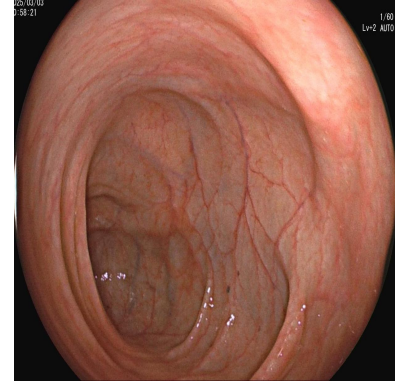

[2]



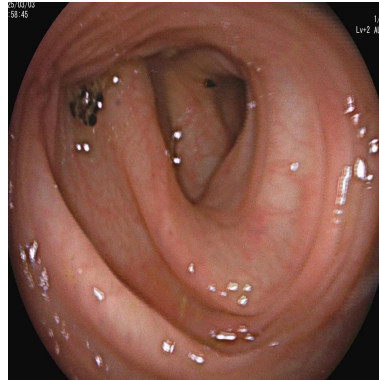

[3]



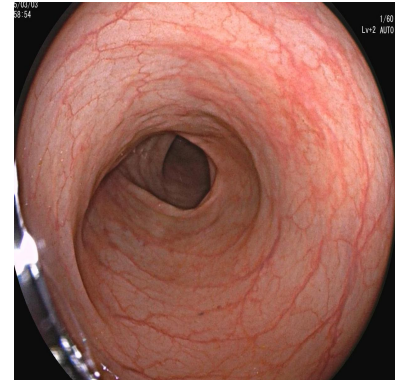

[4]



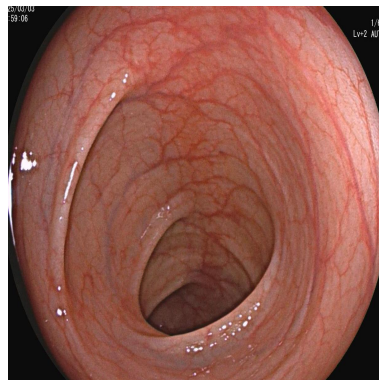

[5]



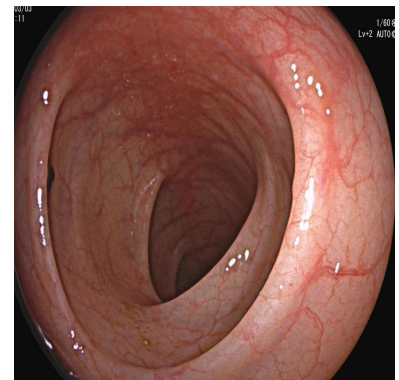

[6]



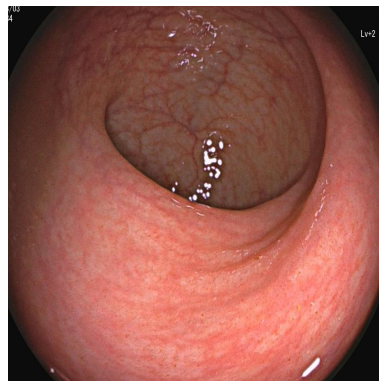

[7]

Signature _____ นพ.กฤษฎาญ์ วีระเสถียร

Reported by EndoCAPTURE