



โรงพยาบาลขามทะเลสอ

198 ถนนโคกกรด-โนนไทย ตำบล
ขามทะเลสอ อำเภอ ขามทะเลสอ
นครราชสีมา 30280

HN : 0061117

Name : นายวิรัตน์ เขียวสูงเนิน
Age : 01-01-1972 (53 ปี)

AN :

Gender: Male
Location :

โครงการคัดกรองมะเร็งลำไส้

(Colonoscopy Screening)

Screening Report (Colonoscopy)

Operation Date : 03-03-2568 10:21:53

Treatment Coverage :

ENDOSCOPIST

ASSISTANTS

ATTENDENT

นพ.กฤษฎาญ์ วีระเสถียร

N/A

PATIENT IN: 10:21:53

OPERATION TIME : 10:21:53 - 10:28:13 (6 Minutes)

WITHDRAWAL TIME : - 10:28:13 (628 Minutes)

INSERTION TIME : 10:21:53 - 00000000 (621 Minutes)

PLACE :

ENDOSCOPE USED : medica SN 00000 [medica]

BRIEF HISTORY : FOT+

INDICATION : CRC screening

ANESTHESIA : IV sedation

MEDICATION : N/A

PRE-DIAGNOSTIC : FOT+

BOWEL PREPARATION : Excellent

TECHNIQUE : None

FINDINGS:

Anal canal: Normal

Rectum: Normal

Sigmoid Colon: pedunculate polyp 3 mm
NICE2A

Descending Colon: Normal

Splenic flexure: Normal

Transverse Colon: Normal

Hepatic flexure: Normal

Ascending Colon: Normal

Appendiceal Orifice: Normal

Cecum: Normal

Terminal ileum: Normal

POST-DIAGNOSTIC

K635 Colonic polyp

PROCEDURE

4523 Colonoscopy

4542 Polypectomy

COMPLICATION : None Complication

ESTIMATED BLOOD LOSS : N/A

BLOOD TRANSFUSION : N/A

PLAN : N/A



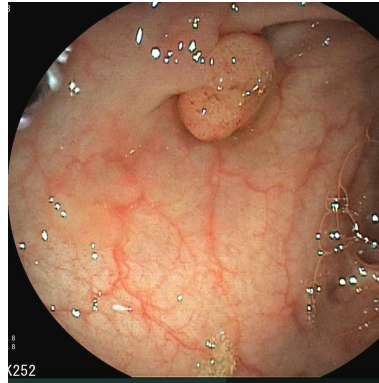

[1]sigmoid



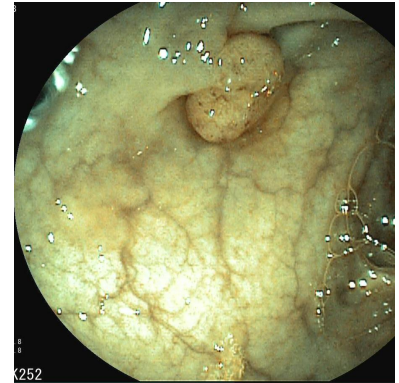

[2]



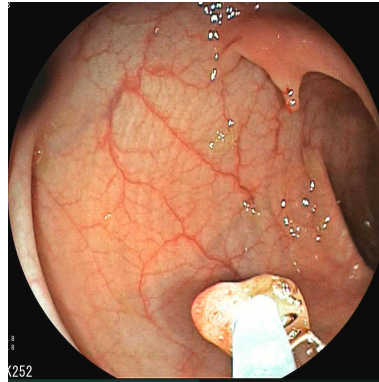

[3]



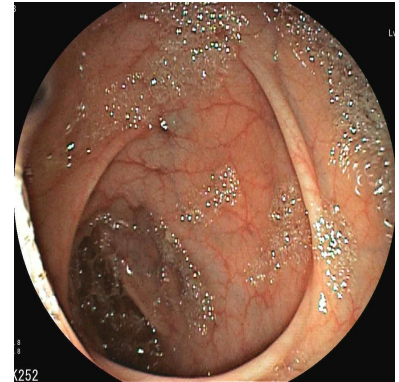

[4]



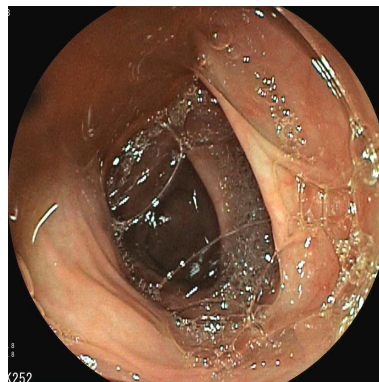

[5]



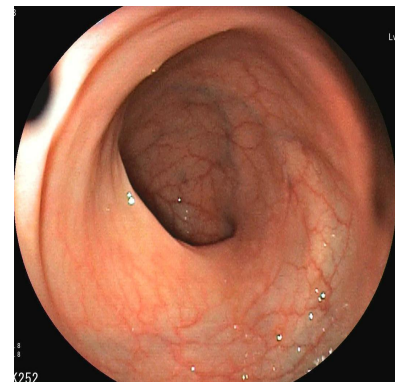

[6]



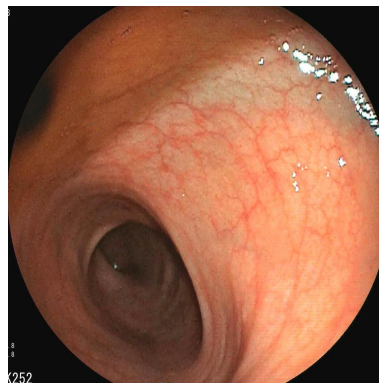

[7]



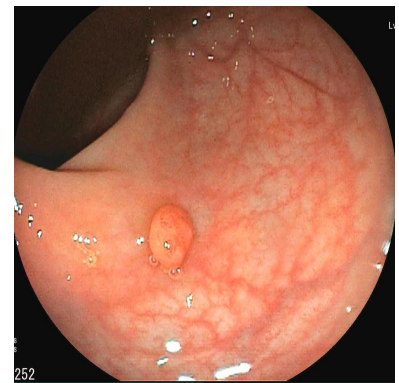

[8]sigmoid

Signature

นพ.กฤษฎาญ์ วีระเสถียร

Reported by EndoCAPTURE