



โรงพยาบาลขามทะเลสอ

198 ถนนโคกกรวด-โนนไทย ตำบล  
ขามทะเลสอ อำเภอ ขามทะเลสอ  
นครราชสีมา 30280

HN : 0062205

Name : นายอริษฐ์ เทพินดง  
Age : 01-01-1971 ( 54 ปี )

AN :

Gender: Male  
Location :

โครงการคัดกรองมะเร็งลำไส้

(Colonoscopy Screening)

Screening Report (Colonoscopy)

Operation Date : 03-03-2568 12:24:40

Treatment Coverage :

ENDOSCOPIST

พญ.พณิตา เพียรษ์

ASSISTANTS

N/A

ATTENDENT

PATIENT IN: 12:24:40

OPERATION TIME : 12:24:40 - 12:37:18 ( 12  
Minutes )

WITHDRAWAL TIME : - 12:37:18 (757 Minutes)

INSERTION TIME : 12:24:40 - 00000000 ( 744  
Minutes )

PLACE :

ENDOSCOPE USED : medica SN 00000 [medica]

BRIEF HISTORY : FIT test positive

INDICATION : CRC screening

ANESTHESIA : IV sedation

MEDICATION : N/A

PRE-DIAGNOSTIC :

BOWEL PREPARATION : Good

TECHNIQUE : CO2 Sufflation

FINDINGS:

Anal canal: Unremarkable  
Rectum: Unremarkable  
Sigmoid Colon: polyp 5 mm 20 cm from  
AV s/p polypectomy  
Descending Colon: Unremarkable  
Splenic flexure: Unremarkable  
Transverse Colon: Unremarkable  
Hepatic flexure: Unremarkable  
Ascending Colon: Unremarkable  
Appendiceal Orifice: Unremarkable  
Cecum: Unremarkable  
Terminal ileum: -

POST-DIAGNOSTIC

K635 Colonic polyp

PROCEDURE

4523 Colonoscopy

4542 Polypectomy

Hemoclip 1 pcs.

COMPLICATION : No Immediate Complication

ESTIMATED BLOOD LOSS : 0 ml.

BLOOD TRANSFUSION : - ml.

PLAN : N/A



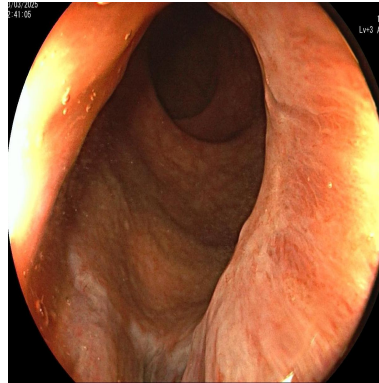

[1]



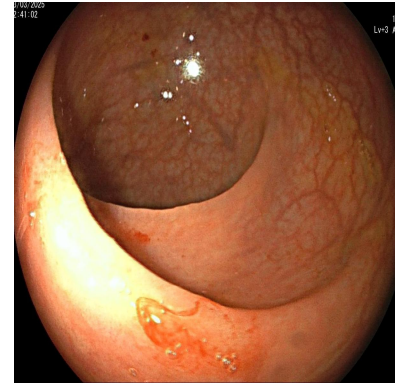

[2]



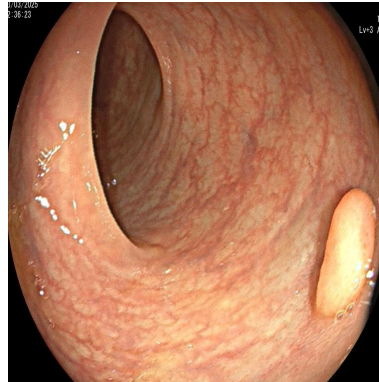

[3]



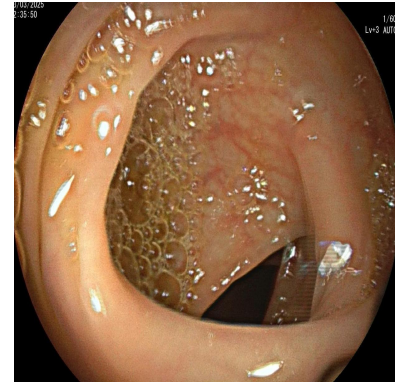

[4]



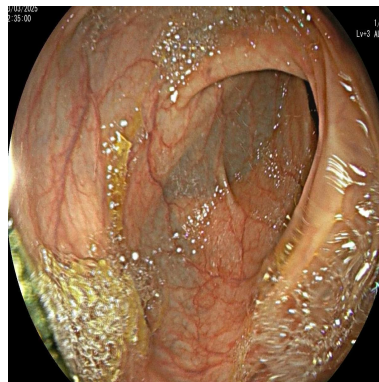

[5]



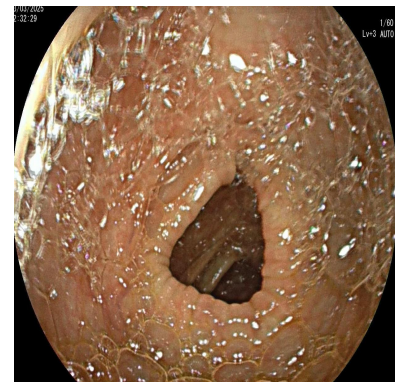

[6]



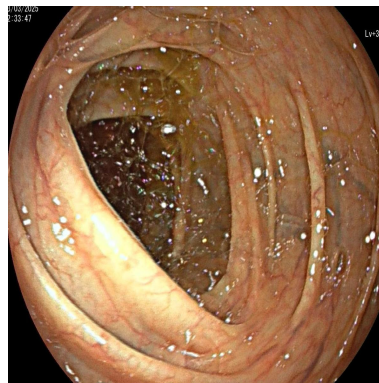

[7]



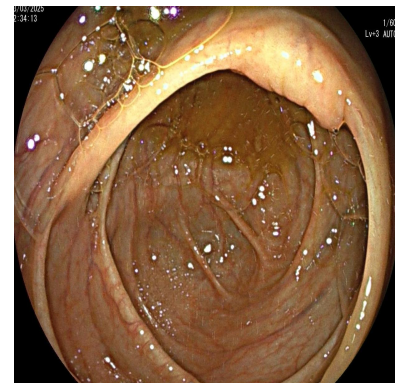

[8]

Signature \_\_\_\_\_ พญ.พณิตา เพียรษ์

Reported by EndoCAPTURE