



โรงพยาบาลขามทะเลสอ

198 ถนนโคกกรด-โนนไทย ตำบล
ขามทะเลสอ อำเภอ ขามทะเลสอ
นครราชสีมา 30280

HN : 0062205

Name : นายอริษฐ์ เทพินดง
Age : 01-01-1971 (54 ปี)

AN :

Gender: Male
Location :

โครงการคัดกรองมะเร็งลำไส้

(Colonoscopy Screening)

Screening Report (Colonoscopy)

Operation Date : 03-03-2568 12:24:40

Treatment Coverage :

ENDOSCOPIST

พญ.พณิตา เพียรษ์

ASSISTANTS

N/A

ATTENDENT

PATIENT IN: 12:24:40

OPERATION TIME : 12:24:40 - 12:37:18 (12
Minutes)

WITHDRAWAL TIME : - 12:37:18 (757 Minutes)

INSERTION TIME : 12:24:40 - 00000000 (744
Minutes)

PLACE :

ENDOSCOPE USED : medica SN 00000 [medica]

BRIEF HISTORY : FIT test positive

INDICATION : CRC screening

ANESTHESIA : IV sedation

MEDICATION : N/A

PRE-DIAGNOSTIC :

BOWEL PREPARATION : Good

TECHNIQUE : CO2 Sufflation

FINDINGS:

Anal canal: Unremarkable
Rectum: Unremarkable
Sigmoid Colon: polyp 5 mm 20 cm from
AV s/p polypectomy
Descending Colon: Unremarkable
Splenic flexure: Unremarkable
Transverse Colon: Unremarkable
Hepatic flexure: Unremarkable
Ascending Colon: Unremarkable
Appendiceal Orifice: Unremarkable
Cecum: Unremarkable
Terminal ileum: -

POST-DIAGNOSTIC

K635 Colonic polyp

PROCEDURE

4523 Colonoscopy

4542 Polypectomy

Hemoclip 1 pcs.

COMPLICATION : No Immediate Complication

ESTIMATED BLOOD LOSS : 0 ml.

BLOOD TRANSFUSION : - ml.

PLAN : N/A



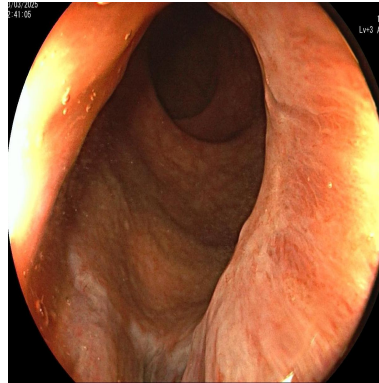

[1]



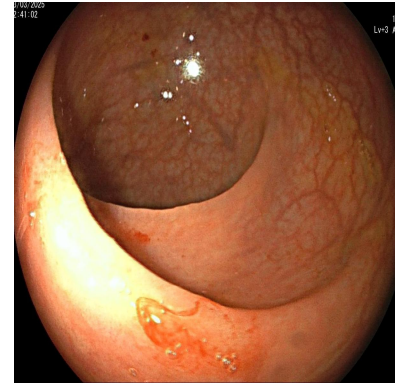

[2]



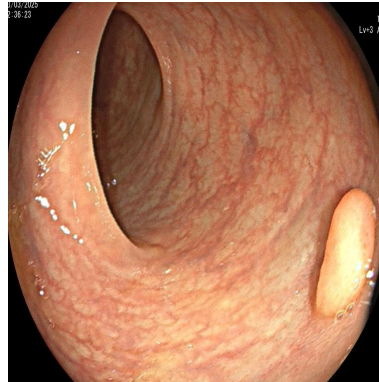

[3]



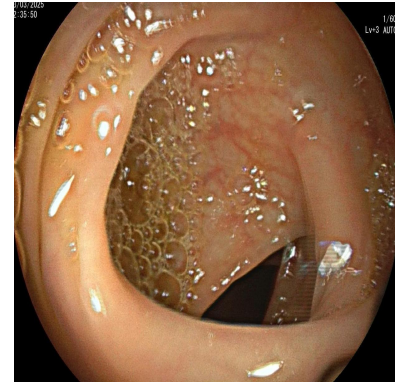

[4]



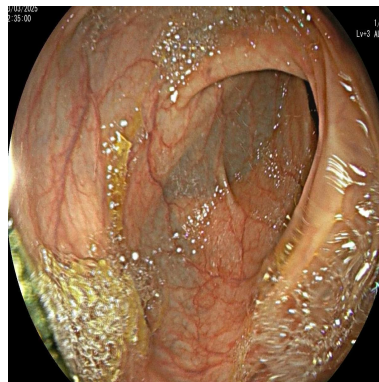

[5]



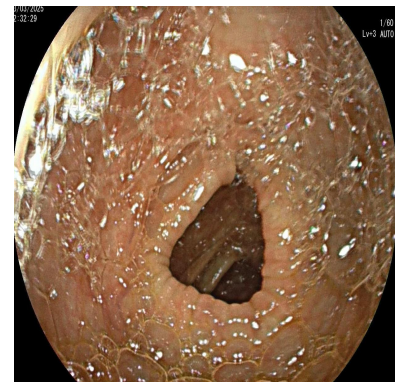

[6]



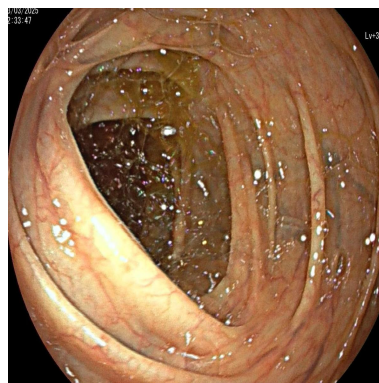

[7]



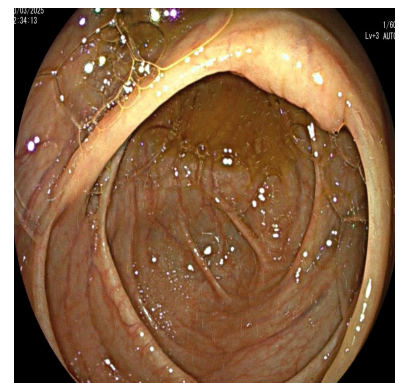

[8]

Signature

พญ.พณิตา เพียรษ์

พญ.พณิตา เพียรษ์

Reported by EndoCAPTURE