



โรงพยาบาลวชิรพยาบาล

198 ถนนโคกกรด-โนนไทย ตำบล
วชิรพยาบาล อำเภอ วชิรพยาบาล
นครราชสีมา 30280

HN : 0068748

Name : นางเลาะ น้อยนาค
Age : 01-01-1961 (64 ปี)

AN :

Gender: Female
Location :

โครงการคัดกรองมะเร็งลำไส้

(Colonoscopy Screening)

Screening Report (Colonoscopy)

Operation Date : 03-03-2568 11:45:16

Treatment Coverage :

ENDOSCOPIST

ASSISTANTS

ATTENDENT

พ.อรรถพร ปฏิจวงศ์ไพศาล

N/A

PATIENT IN: 11:45:16

OPERATION TIME : 11:45:16 - 11:55:48 (10
Minutes)

WITHDRAWAL TIME : - 11:55:48 (715 Minutes)

INSERTION TIME : 11:45:16 - 00000000 (705
Minutes)

PLACE : Station02

ENDOSCOPE USED : medica SN 00000 [medica]

BRIEF HISTORY : fit+

INDICATION : Fit Positive

ANESTHESIA : N/A

MEDICATION : N/A

PRE-DIAGNOSTIC : FIT+

BOWEL PREPARATION : Fair

TECHNIQUE : None

FINDINGS:

Anal canal:	Normal
Rectum:	Normal
Sigmoid Colon:	Normal
Descending Colon:	Normal
Splenic flexure:	Normal
Transverse Colon:	Normal
Hepatic flexure:	Normal
Ascending Colon:	Normal
Appendiceal Orifice:	Normal
Cecum:	Normal
Terminal ileum:	Normal

POST-DIAGNOSTIC

Normal Colonoscopy

PROCEDURE

4523 Colonoscopy

COMPLICATION : None Complication

ESTIMATED BLOOD LOSS : N/A

BLOOD TRANSFUSION : N/A

PLAN : N/A



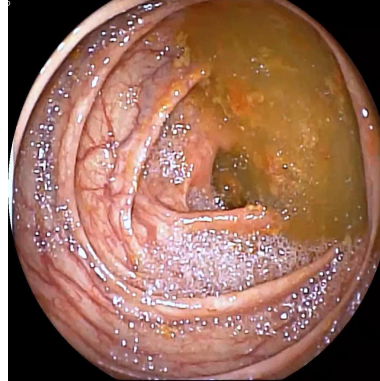

[1]Cecum



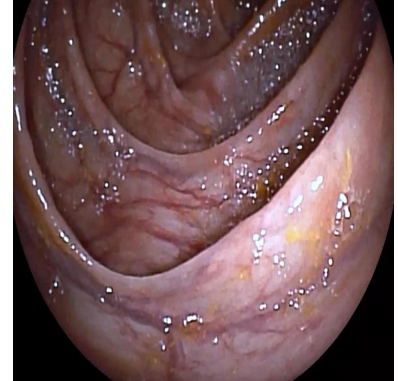

[2]Hepatic flexure



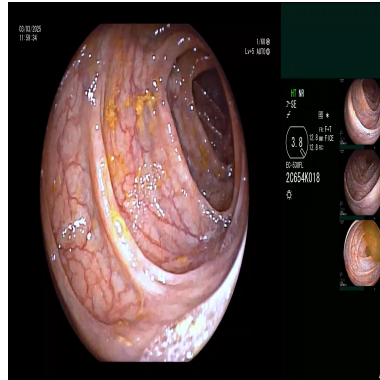

[3]Transverse Colon



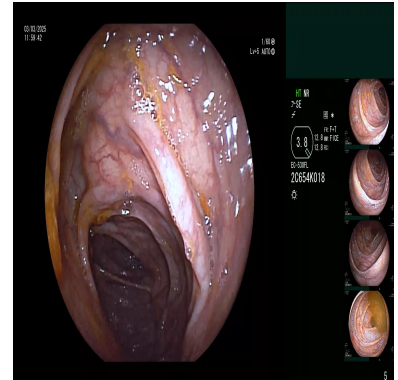

[4]Splenic flexure



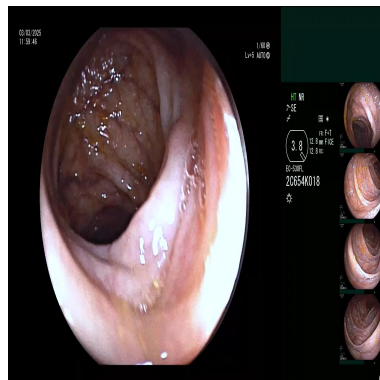

[5]Descending Colon



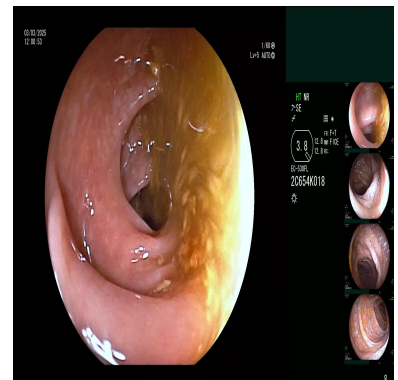

[6]Sigmoid Colon



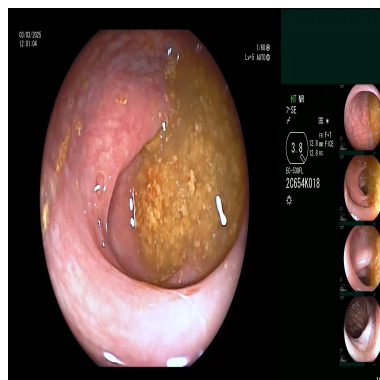

[7]Sigmoid Colon



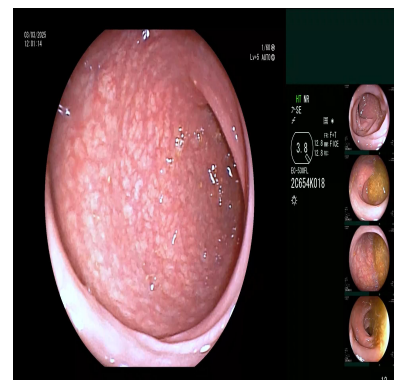

[8]Rectum

Signature

พ.อรรถพร ปฏิจวงศ์ไพศาล

Reported by EndoCAPTURE