



โรงพยาบาลสิทิว

212 หมู่ 2 มีตรภาพ 212 ถ. มีตรภาพ
ตำบล มีตรภาพ อำเภอสิติว นครราชสีมา
30140

HN : 490006211

Name : นางดลยา ระโหวนอก
Age : 01-01-1963 (62 ปี)

AN :

Gender: Female
Location :

โครงการคัดกรองมะเร็งลำไส้

(Colonoscopy Screening)

Screening Report (Colonoscopy)

Operation Date : 25-03-2568 09:01:33

Treatment Coverage :

ENDOSCOPIST

พญ.สุรลณี บุญธรรม

ASSISTANTS

N/A

ATTENDENT

PATIENT IN: 09:01:33

OPERATION TIME : 09:01:33 - 09:14:57 (13
Minutes)

WITHDRAWAL TIME : - 09:14:57 (554 Minutes)

INSERTION TIME : 09:01:33 - 00000000 (541
Minutes)

PLACE : Station02

ENDOSCOPE USED : medica SN 00000 [medica]

BRIEF HISTORY : fit+

INDICATION :

ANESTHESIA : N/A

MEDICATION : N/A

PRE-DIAGNOSTIC :

BOWEL PREPARATION : Good

TECHNIQUE : None

FINDINGS:

Anal canal: Normal

Rectum: Normal

Sigmoid Colon: Normal

Descending Colon: Normal

Splenic flexure: Normal

Transverse Colon: polyp 3 mm 80 cm
from AV

Hepatic flexure: Normal

Ascending Colon: Normal

Appendiceal Orifice: Normal

Cecum: Normal

Terminal ileum: Normal

POST-DIAGNOSTIC

K635 Colonic polyp

PROCEDURE

4542 Polypectomy

COMPLICATION : None Complication

ESTIMATED BLOOD LOSS : N/A

BLOOD TRANSFUSION : N/A

PLAN : N/A



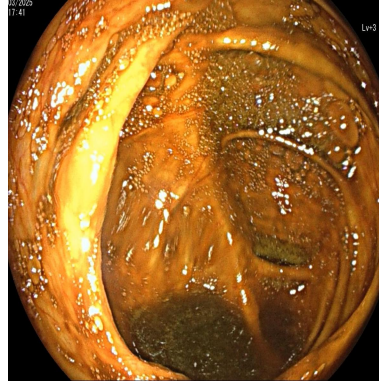

[1]Cecum



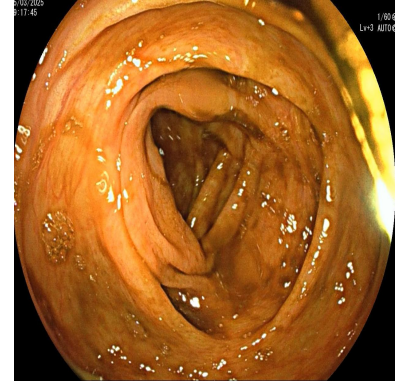

[2]Ascending Colon



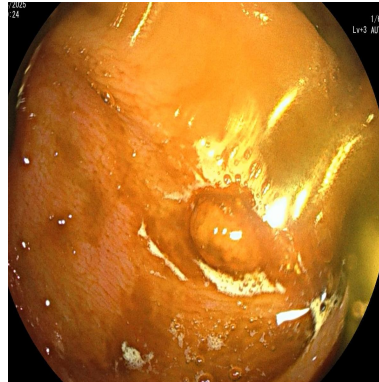

[3]Transverse Colon



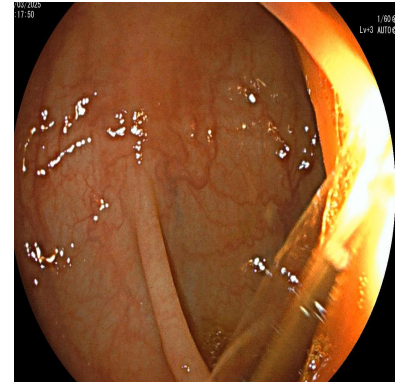

[4]Transverse Colon



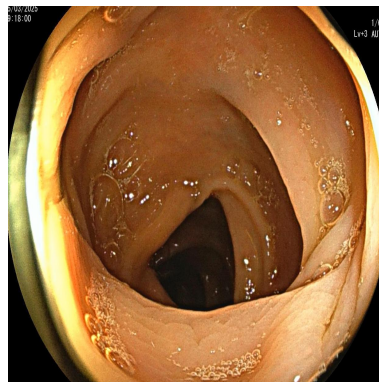

[5]Descending Colon



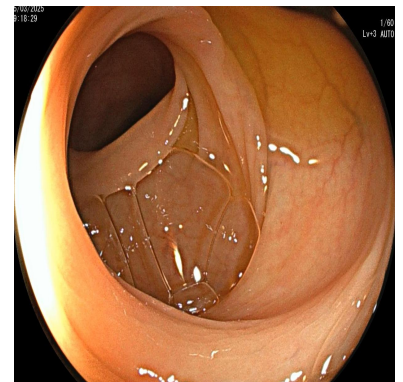

[6]Sigmoid Colon



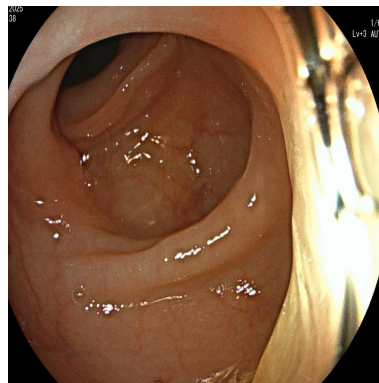

[7]Rectum



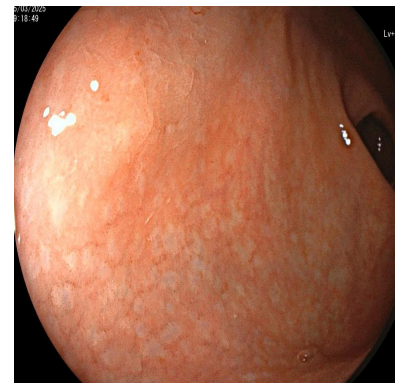

[8]Anal canal

Signature _____ พญ.สุรลณี บุญธรรม

Reported by EndoCAPTURE