



โรงพยาบาลสิทิว

212 หมู่ 2 มิตรภาพ 212 ถ. มิตรภาพ
ตำบล มิตรภาพ อำเภอสิทิว นครราชสีมา
30140

HN : 490012779

Name : นางสาวสายทอง ช้องพิมาย
Age : 01-01-1956 (69 ปี)

AN :

Gender: Female
Location :

โครงการคัดกรองมะเร็งลำไส้

(Colonoscopy Screening)

Screening Report (Colonoscopy)

Operation Date : 24-03-2568 11:12:34

Treatment Coverage :

ENDOSCOPIST

พญ.พนิดา เพียรษ์

ASSISTANTS

N/A

ATTENDENT

PATIENT IN: 11:12:34

OPERATION TIME : 11:12:34 - 11:18:15 (5 Minutes)

WITHDRAWAL TIME : - 11:18:15 (678 Minutes)

INSERTION TIME : 11:12:34 - 00000000 (672 Minutes)

PLACE : Station 1

ENDOSCOPE USED : medica SN 00000 [medica]

BRIEF HISTORY :

INDICATION : Fit Positive

ANESTHESIA : N/A

MEDICATION : Dormicum
Fentanyl

BOWEL PREPARATION : Poor

TECHNIQUE : CO2 Sufflation

Water Exchange

FINDINGS:

Anal canal:

Unremarkable

Rectum:

Unremarkable

Sigmoid Colon:

Unremarkable

Descending Colon:

Unremarkable

Splenic flexure:

Unremarkable

Transverse Colon:

Unremarkable

Hepatic flexure:

Unremarkable

Ascending Colon:

Unremarkable

Appendiceal Orifice:

Unremarkable

Cecum:

Unremarkable

Terminal ileum:

Unremarkable

POST-DIAGNOSTIC

Normal Colonoscopy

PROCEDURE

4523 Colonoscopy

COMPLICATION : None Complication

ESTIMATED BLOOD LOSS : 0 ml.

BLOOD TRANSFUSION : - ml.

PLAN : N/A



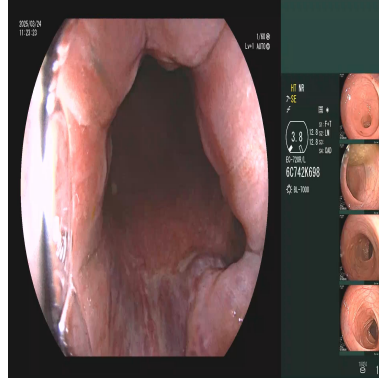

[1]Anal canal



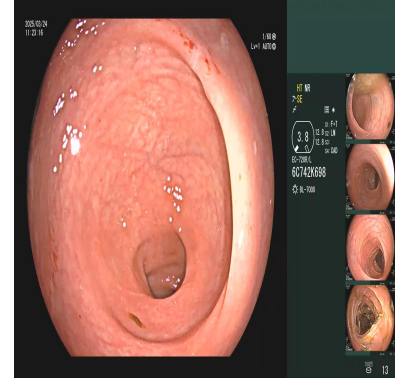

[2]Rectum



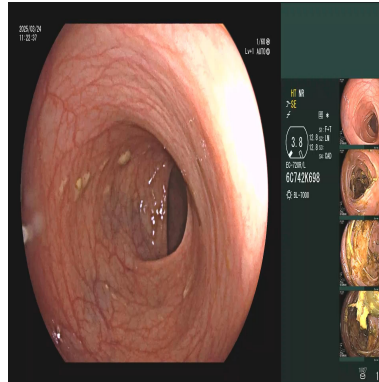

[3]Descending Colon



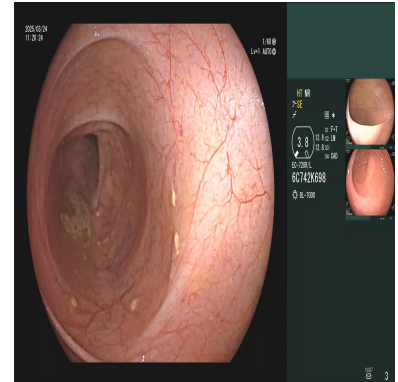

[4]Splenic flexure



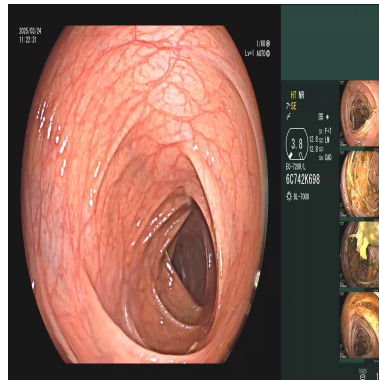

[5]Transverse Colon



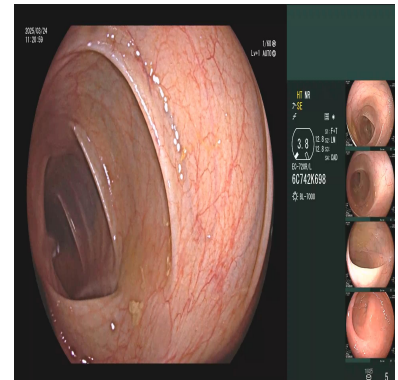

[6]Hepatic flexure



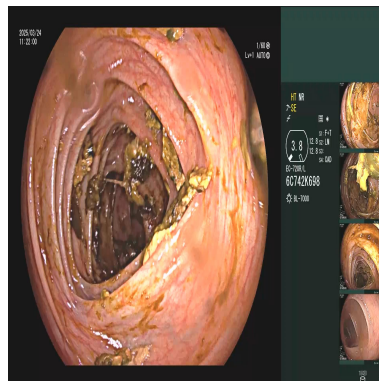

[7]Ascending Colon



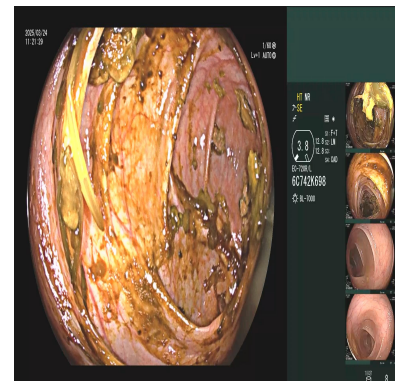

[8]Cecum

Signature _____ พญ.พนิดา เพียรษ์

Reported by EndoCAPTURE