



โรงพยาบาลสิทิว

212 หมู่ 2 มิตรภาพ 212 ถ. มิตรภาพ
ตำบล มิตรภาพ อำเภอสิทิว นครราชสีมา
30140

HN : 490026690

Name : นางรุ่งราวรรณ ศรีธรรมย์
Age : 01-01-1964 (61 ปี)

AN :

Gender: Female
Location :

โครงการคัดกรองมะเร็งลำไส้

(Colonoscopy Screening)

Screening Report (Colonoscopy)

Operation Date : 24-03-2568 12:09:33

Treatment Coverage :

ENDOSCOPIST

ASSISTANTS

ATTENDENT

นพ.อรรถพร ปฏิวงศ์ไพศาล

N/A

PATIENT IN: 12:09:33

OPERATION TIME : 12:09:33 - 12:40:46 (31
Minutes)

WITHDRAWAL TIME : - 12:40:46 (760 Minutes)

INSERTION TIME : 12:09:33 - 00000000 (729
Minutes)

PLACE :

ENDOSCOPE USED : medica SN 00000 [medica]

BRIEF HISTORY : FIT+

INDICATION : Fit Positive

ANESTHESIA : IV sedation

MEDICATION : N/A

PRE-DIAGNOSTIC : None

BOWEL PREPARATION : Excellent

TECHNIQUE : None

FINDINGS:

Anal canal:	Normal
Rectum:	Normal
Sigmoid Colon:	Normal
Descending Colon:	Normal
Splenic flexure:	Normal
Transverse Colon:	Normal
Hepatic flexure:	Normal
Ascending Colon:	Normal
Appendiceal Orifice:	Normal
Cecum:	Normal
Terminal ileum:	Normal

POST-DIAGNOSTIC

Normal Colonoscopy

PROCEDURE

4523 Colonoscopy

COMPLICATION : No Immediate Complication

ESTIMATED BLOOD LOSS : N/A

BLOOD TRANSFUSION : N/A

PLAN : N/A



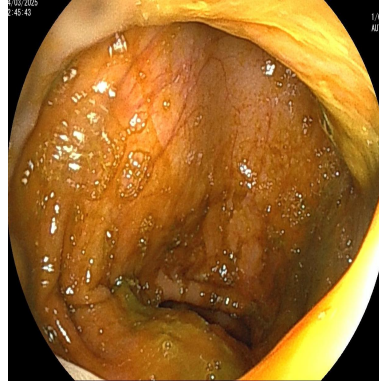

[1]Cecum



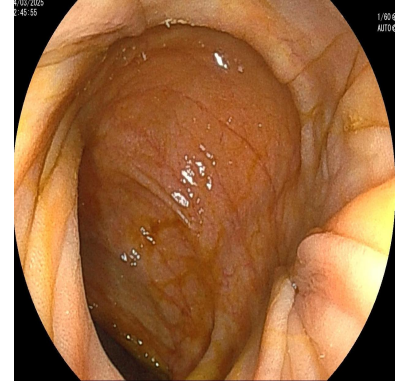

[2]Ascending Colon



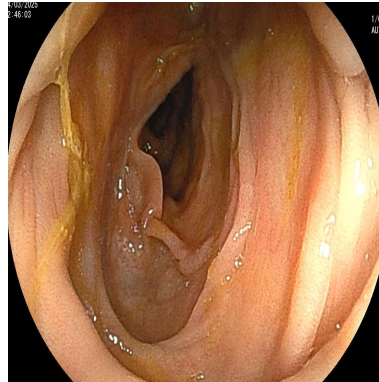

[3]Hepatic flexure



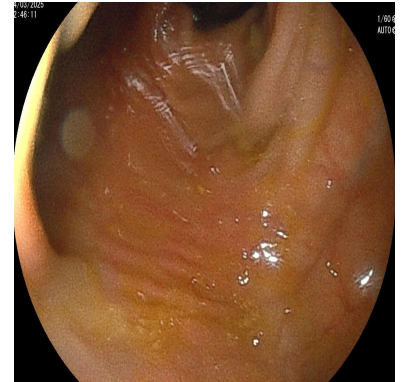

[4]Transverse Colon



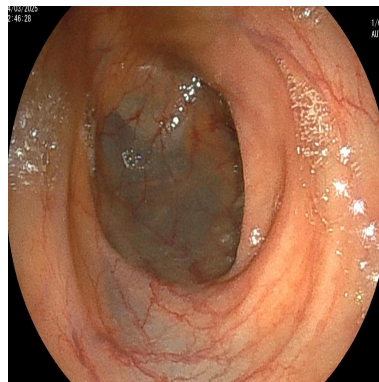

[5]Splenic flexure



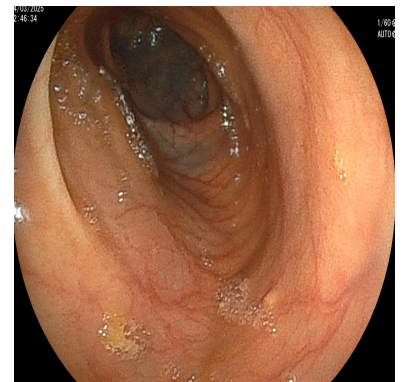

[6]Descending Colon



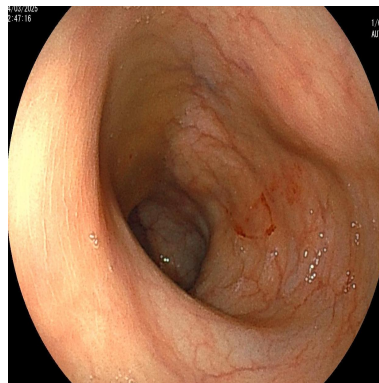

[7]Sigmoid Colon



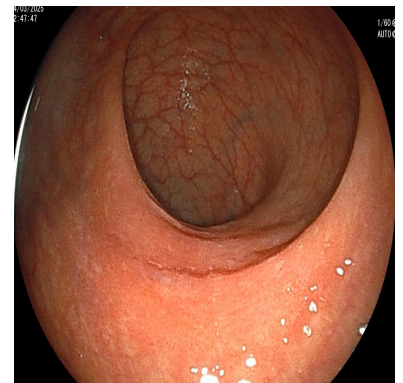

[8]Rectum

Signature _____ นพ.อรรถพร ปฏิวงศ์ไพศาล

Reported by EndoCAPTURE