



โรงพยาบาลสิคิ

212 หมู่ 2 มิตรภาพ 212 ถ. มิตรภาพ
ตำบล มิตรภาพ อำเภอสิคิ นครราชสีมา
30140

HN : 490041396

Name : นายวิรัตน์ ไหญ่จันทิก
Age : 01-01-1965 (60 ปี)

AN :

Gender: Male
Location :

โครงการคัดกรองมะเร็งลำไส้

(Colonoscopy Screening)

Screening Report (Colonoscopy)

Operation Date : 24-03-2568 10:18:53

Treatment Coverage :

ENDOSCOPIST

พญ.พนิดา เพียรช

ASSISTANTS

N/A

ATTENDENT

PATIENT IN: 10:18:53

OPERATION TIME : 10:18:53 - 10:26:33 (7 Minutes)

WITHDRAWAL TIME : - 10:26:33 (626 Minutes)

INSERTION TIME : 10:18:53 - 00000000 (618 Minutes)

PLACE : Station 1

ENDOSCOPE USED : medica SN 00000 [medica]

BRIEF HISTORY : FIT test positive

INDICATION : CRC screening

ANESTHESIA : IV sedation

MEDICATION : N/A

PRE-DIAGNOSTIC :

BOWEL PREPARATION : Fair

TECHNIQUE : CO2 Sufflation

FINDINGS:

Anal canal:	Unremarkable
Rectum:	Unremarkable
Sigmoid Colon:	Unremarkable
Descending Colon:	Unremarkable
Splenic flexure:	Unremarkable
Transverse Colon:	Unremarkable
Hepatic flexure:	Unremarkable
Ascending Colon:	Unremarkable
Appendiceal Orifice:	Unremarkable
Cecum:	Unremarkable
Terminal ileum:	Unremarkable

POST-DIAGNOSTIC

Normal Colonoscopy

PROCEDURE

4523 Colonoscopy

COMPLICATION : None Complication

ESTIMATED BLOOD LOSS : 0 ml.

BLOOD TRANSFUSION : - ml.

PLAN : N/A



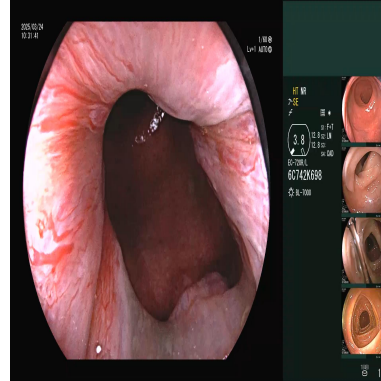

[1]Anal canal



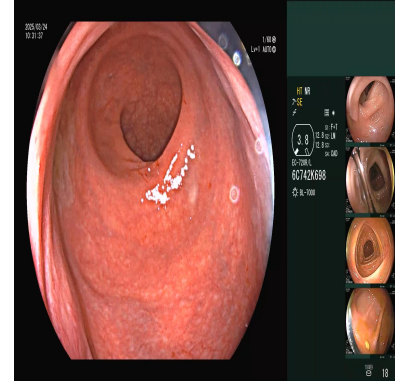

[2]Rectum



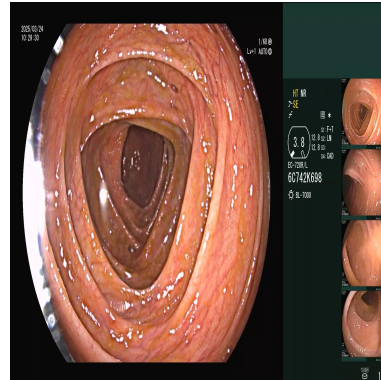

[3]Sigmoid Colon



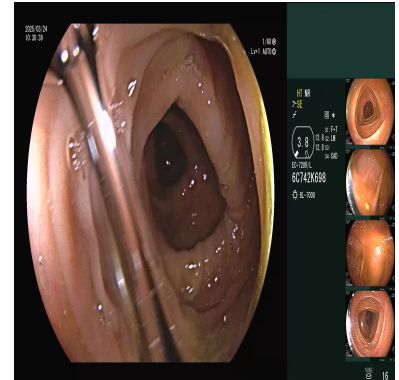

[4]Descending Colon



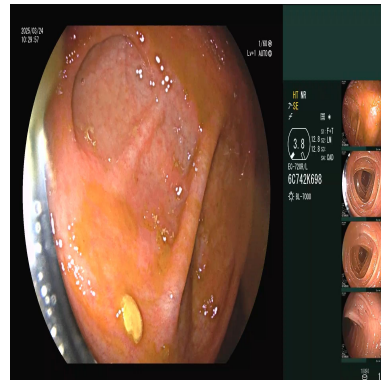

[5]Splenic flexure



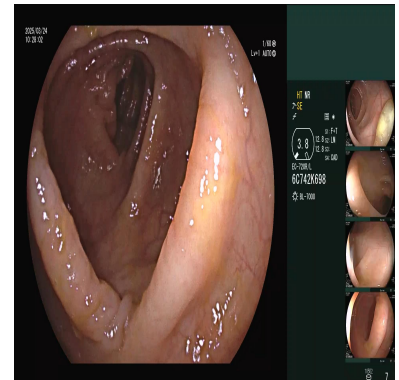

[6]Transverse Colon



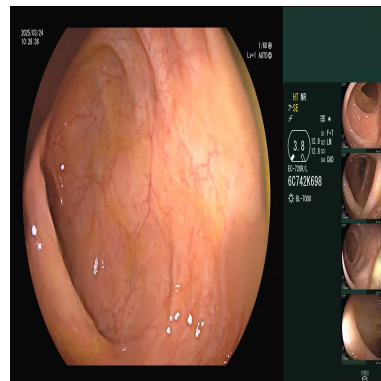

[7]Hepatic flexure



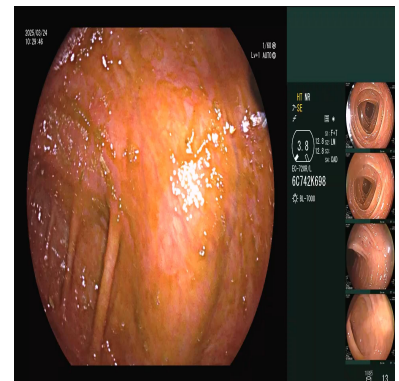

[8]Cecum

Signature _____ พญ.พนิดา เพียรช

Reported by EndoCAPTURE