



โรงพยาบาลศิริราช

212 หมู่ 2 มิตรภาพ 212 ถ. มิตรภาพ
ตำบล มิตรภาพ อำเภอสีคิ้ว นครราชสีมา
30140

HN : 490046910

Name : นายพิทักษ์ สงสุวรรณ
Age : 01-01-1974 (51 ปี)

AN :

Gender: Male
Location :

โครงการคัดกรองมะเร็งลำไส้

(Colonoscopy Screening)

Screening Report (Colonoscopy)

Operation Date : 25-03-2568 09:31:55

Treatment Coverage :

ENDOSCOPIST

พญ.พิชานัน วรณวงศ์

ASSISTANTS

N/A

ATTENDENT

PATIENT IN: 09:31:55

OPERATION TIME : 09:31:55 - 09:41:38 (9 Minutes)

WITHDRAWAL TIME : - 09:41:38 (581 Minutes)

INSERTION TIME : 09:31:55 - 00000000 (571 Minutes)

PLACE : Station 1

ENDOSCOPE USED : medica SN 00000 [medica]

BRIEF HISTORY :

INDICATION : CRC screening

ANESTHESIA : N/A

MEDICATION : N/A

BOWEL PREPARATION : Poor

TECHNIQUE : None

FINDINGS:

Anal canal:

Normal

Rectum:

polyp 3 mm recto sigmoid
25 cm form av

Sigmoid Colon:

multiple tenia worms

Descending Colon:

Normal

Splenic flexure:

Normal

Transverse Colon:

Normal

Hepatic flexure:

Normal

Ascending Colon:

Normal

Appendiceal Orifice:

Normal

Cecum:

Normal

Terminal ileum:

Normal

POST-DIAGNOSTIC

K621 Rectal polyp

teaniasis

PROCEDURE

4542 Polypectomy

4523 Colonoscopy

COMPLICATION : None Complication

ESTIMATED BLOOD LOSS : N/A

BLOOD TRANSFUSION : N/A

PLAN : N/A



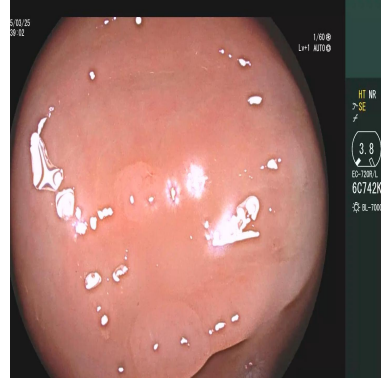

[1]



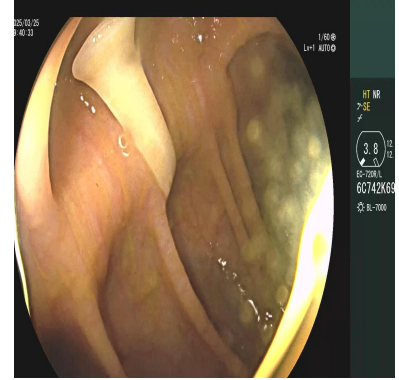

[2]



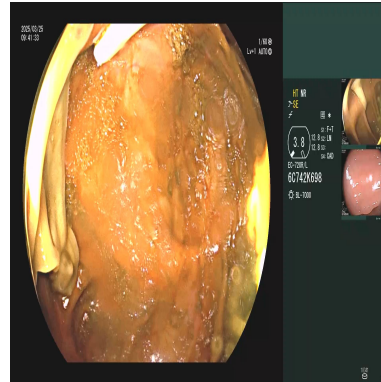

[3]



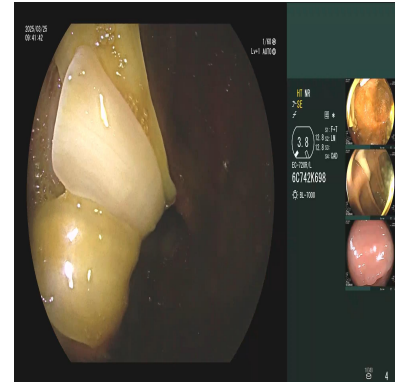

[4]



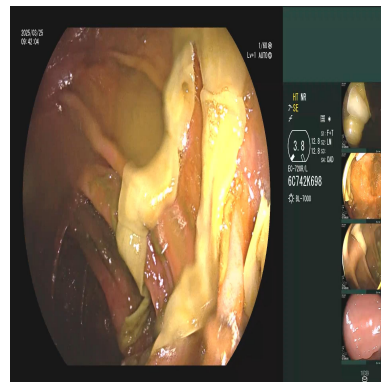

[5]



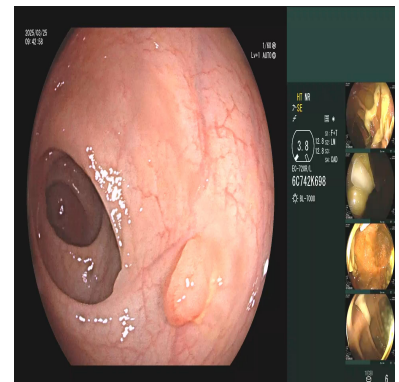

[6]

Signature

พญ.พิชานัน วรณวงศ์

Reported by EndoCAPTURE