



โรงพยาบาลศิริราช

212 หมู่ 2 มิตรภาพ 212 ถ. มิตรภาพ
ตำบล มิตรภาพ อำเภอสีคิ้ว นครราชสีมา
30140

HN : 490051192

Name : นายสมคิด ไชยเย็น
Age : 01-01-1970 (55 ปี)

AN :

Gender: Male
Location :

โครงการคัดกรองมะเร็งลำไส้

(Colonoscopy Screening)

Screening Report (Colonoscopy)

Operation Date : 24-03-2568 10:05:54

Treatment Coverage :

ENDOSCOPIST

พญ.สุราณี บุญธรรม

ASSISTANTS

N/A

ATTENDENT

PATIENT IN: 10:05:54

OPERATION TIME : 10:05:54 - 10:28:17 (22 Minutes)

WITHDRAWAL TIME : - 10:28:17 (628 Minutes)

INSERTION TIME : 10:05:54 - 00000000 (605 Minutes)

PLACE : Station02

ENDOSCOPE USED : medica SN 00000 [medica]

BRIEF HISTORY : fit+

INDICATION :

ANESTHESIA : N/A

MEDICATION : N/A

PRE-DIAGNOSTIC :

BOWEL PREPARATION : None

TECHNIQUE : None

FINDINGS:

Anal canal: Normal

Rectum: Normal

Sigmoid Colon: polyp 0.5 cm 40 cm from AV S/P polypectomy

Descending Colon: Normal

Splenic flexure: Normal

Transverse Colon: Normal

Hepatic flexure: Normal

Ascending Colon: polyp 0.5 cm 120 cm from AV S/P polypectomy >> specimen loss

Appendiceal Orifice: Normal

Cecum: Normal

Terminal ileum: Normal

POST-DIAGNOSTIC

K635 Colonic polyp

PROCEDURE

4542 Polypectomy

COMPLICATION : None Complication

ESTIMATED BLOOD LOSS : N/A

BLOOD TRANSFUSION : N/A

PLAN : N/A



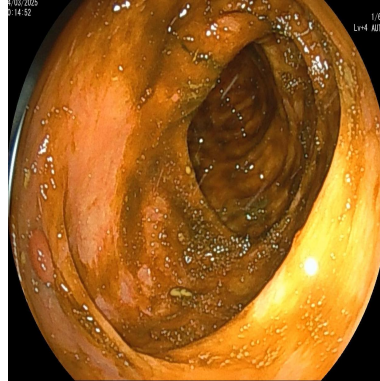

[1]Cecum



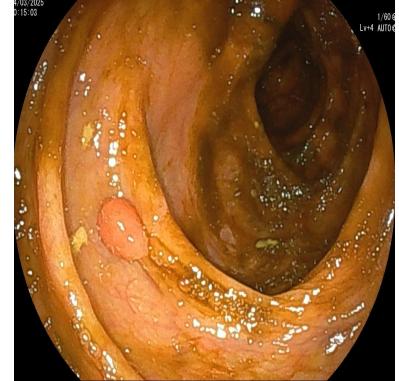

[2]Ascending Colon



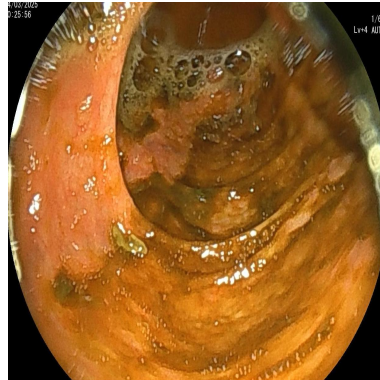

[3]Hepatic flexure



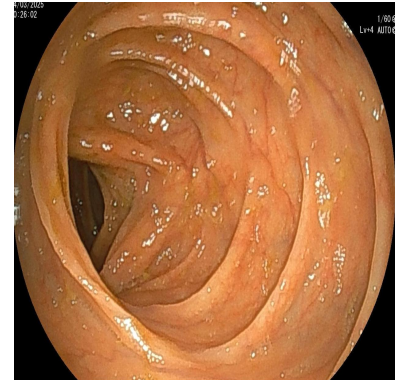

[4]Transverse Colon



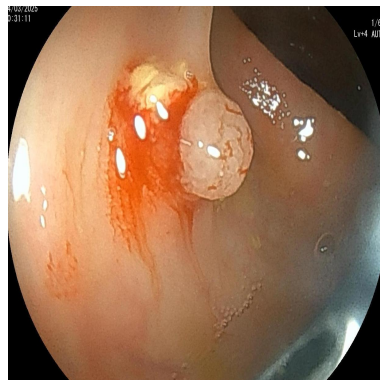

[5]Sigmoid Colon



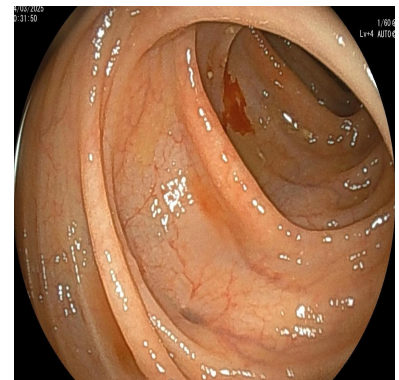

[6]Sigmoid Colon



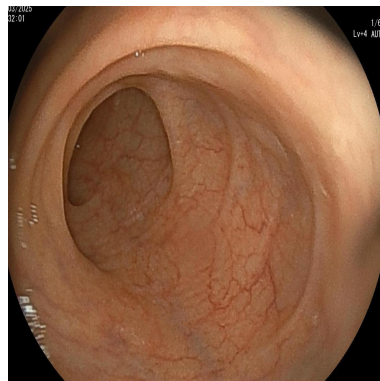

[7]Rectum



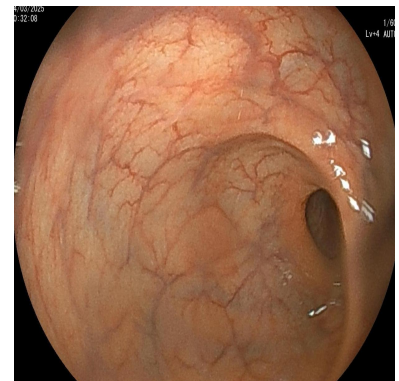

[8]Anal canal

Signature

พญ.สุราณี บุญธรรม

Reported by EndoCAPTURE