



โรงพยาบาลสิทิว

212 หมู่ 2 มิตรภาพ 212 ถ. มิตรภาพ
ตำบล มิตรภาพ อำเภอสิติว นครราชสีมา
30140

HN : 490064465

Name : นางวันดี วิลัยกรวด
Age : 01-01-1963 (62 ปี)

AN :

Gender: Female
Location :

โครงการคัดกรองมะเร็งลำไส้

(Colonoscopy Screening)

Screening Report (Colonoscopy)

Operation Date : 24-03-2568 12:02:48

Treatment Coverage :

ENDOSCOPIST

พญ.พณิตา เพียรซ์

ASSISTANTS

N/A

ATTENDENT

PATIENT IN: 12:02:48

OPERATION TIME : 12:02:48 - 12:29:32 (26 Minutes)

WITHDRAWAL TIME : - 12:29:32 (749 Minutes)

INSERTION TIME : 12:02:48 - 00000000 (722 Minutes)

PLACE : Station 1

ENDOSCOPE USED : medica SN 00000 [medica]

BRIEF HISTORY :

INDICATION : Fit Positive

ANESTHESIA : IV sedation

MEDICATION : Dormicum
Fentanyl

BOWEL PREPARATION : Good

TECHNIQUE : CO2 Sufflation

Water Exchange

FINDINGS:

Anal canal:

Unremarkable

Rectum:

Unremarkable

Sigmoid Colon:

Unremarkable

Descending Colon:

polyp 1 cm 60 cm from AV
and polyp 0.5 cm 50 cm
from AV s/p polypectomy
*2

Splenic flexure:

Unremarkable

Transverse Colon:

Unremarkable

Hepatic flexure:

Unremarkable

Ascending Colon:

Unremarkable

Appendiceal Orifice:

Unremarkable

Cecum:

Unremarkable

Terminal ileum:

Unremarkable

POST-DIAGNOSTIC

K635 Colonic polyp

PROCEDURE

4542 Polypectomy

Hemoclip 1 pcs.

COMPLICATION : None Complication

ESTIMATED BLOOD LOSS : 1 ml.

BLOOD TRANSFUSION : - ml.

PLAN : N/A



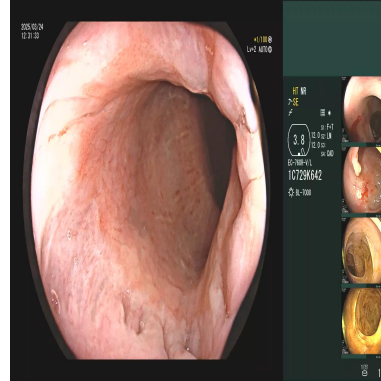

[1]Anal canal



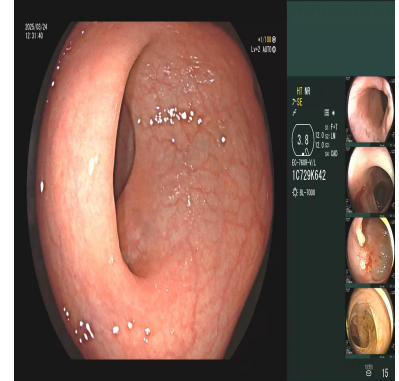

[2]Rectum



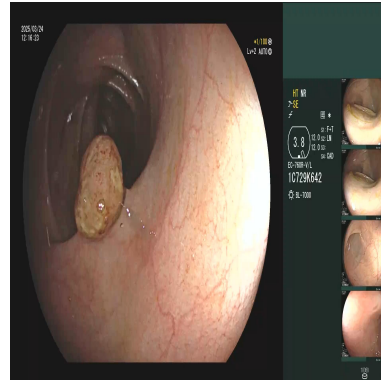

[3]Sigmoid Colon



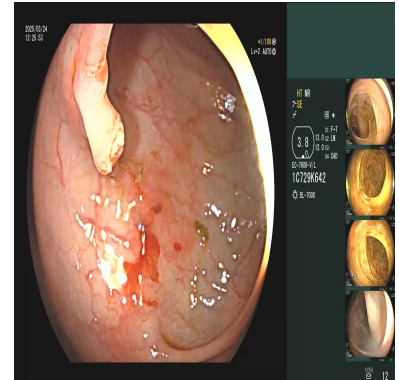

[4]Sigmoid Colon



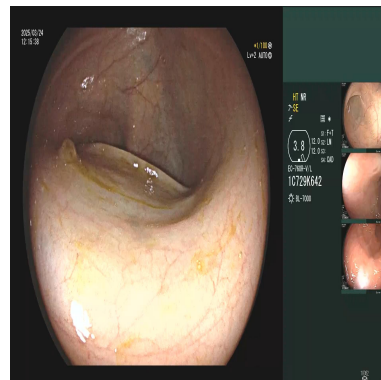

[5]Splenic flexure



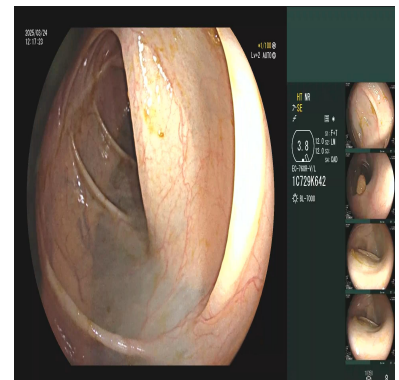

[6]Hepatic flexure



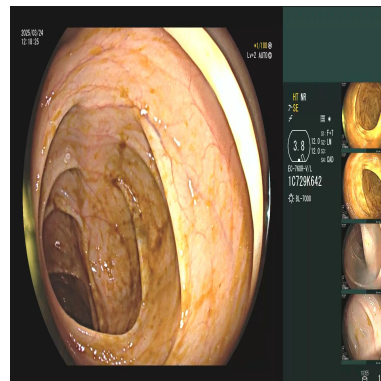

[7]Ascending Colon



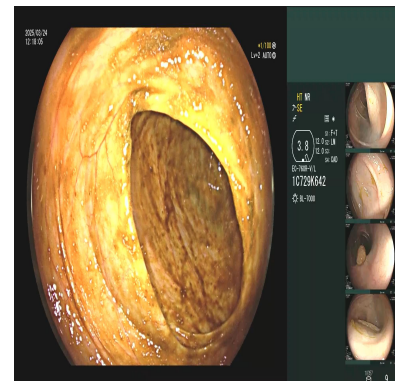

[8]Cecum

Signature

พญ.พณิตา เพียรซ์

Reported by EndoCAPTURE