



โรงพยาบาลศิริราช

212 หมู่ 2 มิตรภาพ 212 ถ. มิตรภาพ
ตำบล มิตรภาพ อำเภอสีคิ้ว นครราชสีมา
30140

HN : 490066137

Name : นายสมโภชน์ หวลจันทิก
Age : 01-01-1958 (67 ปี)

AN :

Gender: Male
Location :

โครงการคัดกรองมะเร็งลำไส้

(Colonoscopy Screening)

Screening Report (Colonoscopy)

Operation Date : 24-03-2568 09:12:51

Treatment Coverage :

ENDOSCOPIST

ASSISTANTS

ATTENDENT

นพ.อรรถพร ปฏิวงศ์ไพศาล

N/A

PATIENT IN: 09:12:51

OPERATION TIME : 09:12:51 - 09:26:45 (13
Minutes)

WITHDRAWAL TIME : - 09:26:45 (566 Minutes)

INSERTION TIME : 09:12:51 - 00000000 (552
Minutes)

PLACE :

ENDOSCOPE USED : medica SN 00000 [medica]

BRIEF HISTORY : FIT+

INDICATION : CRC screening

ANESTHESIA : IV sedation

MEDICATION : N/A

PRE-DIAGNOSTIC :

BOWEL PREPARATION : Good

TECHNIQUE : None

FINDINGS:

Anal canal: Normal

Rectum: Normal

Sigmoid Colon: Normal

Descending Colon: Normal

Splenic flexure: Normal

Transverse Colon: 3 small sessil polyps at
mid transverse colon

Hepatic flexure: Normal

Ascending Colon: Normal

Appendiceal Orifice: Normal

Cecum: Normal

Terminal ileum: Normal

POST-DIAGNOSTIC

K635 Colonic polyp

PROCEDURE

4523 Colonoscopy

4542 Polypectomy

SPECIMEN : polyp Bottle

COMPLICATION : No Immediate Complication

ESTIMATED BLOOD LOSS : N/A

BLOOD TRANSFUSION : N/A

PLAN : N/A



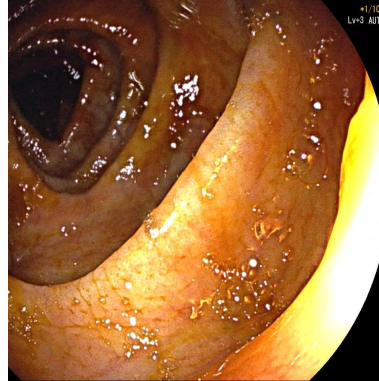

[1]Ascending Colon



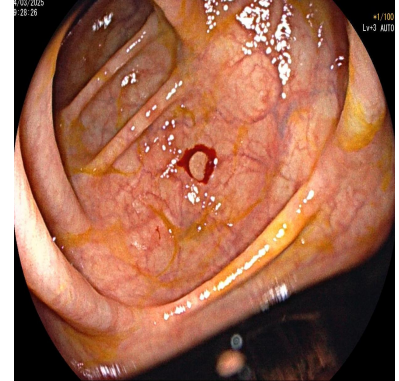

[2]Transverse Colon



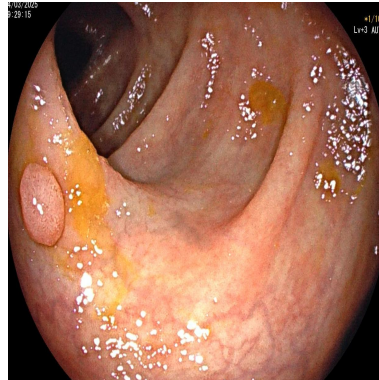

[3]Transverse Colon



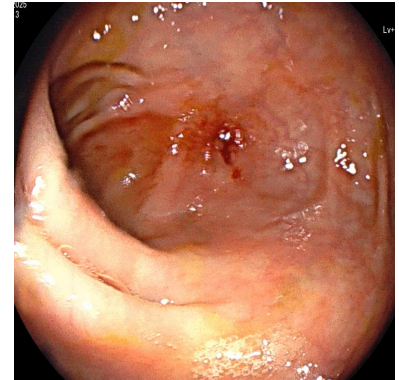

[4]Transverse Colon



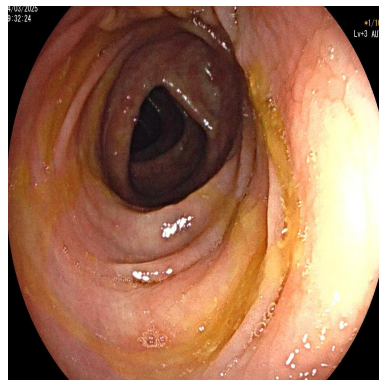

[5]Descending Colon



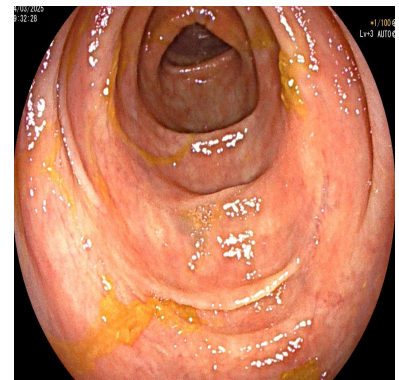

[6]Sigmoid Colon



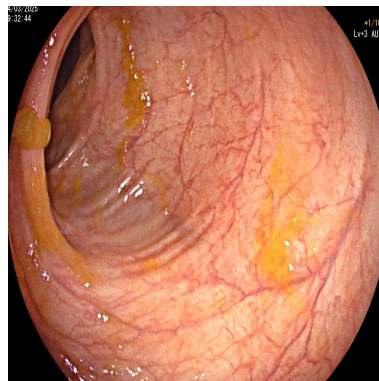

[7]Sigmoid Colon



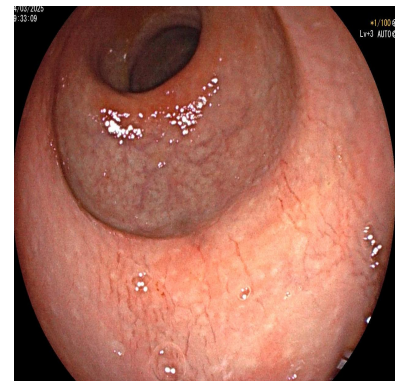

[8]Rectum

Signature _____ นพ.อรรถพร ปฏิวงศ์ไพศาล

Reported by EndoCAPTURE