



โรงพยาบาลสิทิว

212 หมู่ 2 มิตรภาพ 212 ถ. มิตรภาพ
ตำบล มิตรภาพ อำเภอสิติว นครราชสีมา
30140

HN : 490120286

Name : นางบัวผัน เทียมคำ
Age : 01-01-1965 (60 ปี)

AN :

Gender: Female
Location :

โครงการคัดกรองมะเร็งลำไส้

(Colonoscopy Screening)

Screening Report (Colonoscopy)

Operation Date : 24-03-2568 11:38:28

Treatment Coverage :

ENDOSCOPIST

พญ.พนิดา เพียรซ์

ASSISTANTS

N/A

ATTENDENT

PATIENT IN: 11:38:28

OPERATION TIME : 11:38:28 - 11:56:10 (17
Minutes)

WITHDRAWAL TIME : - 11:56:10 (716 Minutes)

INSERTION TIME : 11:38:28 - 00000000 (698
Minutes)

PLACE : Station 1

ENDOSCOPE USED : medica SN 00000 [medica]

BRIEF HISTORY :

INDICATION : Fit Positive

ANESTHESIA : IV sedation

MEDICATION : Dormicum
Fentanyl

BOWEL PREPARATION : Good

TECHNIQUE : CO2 Sufflation

Water Exchange

FINDINGS:

Anal canal:

Unremarkable

Rectum:

Unremarkable

Sigmoid Colon:

rectosigmoid colon mass
20 cm from AV s/p Bx

Descending Colon:

Unremarkable

Splenic flexure:

Unremarkable

Transverse Colon:

Unremarkable

Hepatic flexure:

Unremarkable

Ascending Colon:

Unremarkable

Appendiceal Orifice:

Unremarkable

Cecum:

Unremarkable

Terminal ileum:

Unremarkable

POST-DIAGNOSTIC

rectosigmoid mass 20 cm from AV

PROCEDURE

4525 Biopsy

COMPLICATION : None Complication

ESTIMATED BLOOD LOSS : 2 ml.

BLOOD TRANSFUSION : - ml.

PLAN : N/A



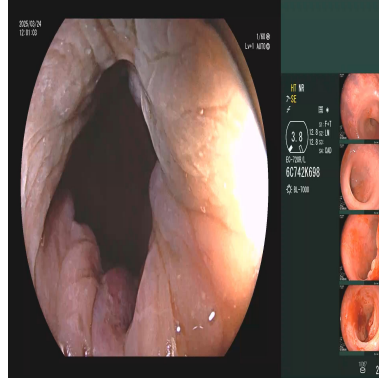

[1]Anal canal



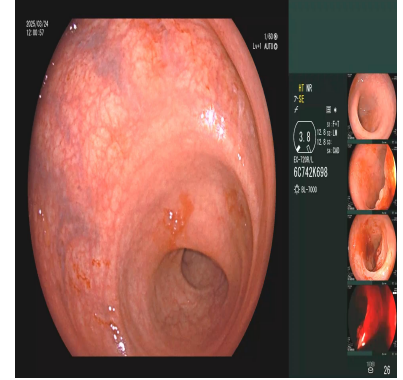

[2]Rectum



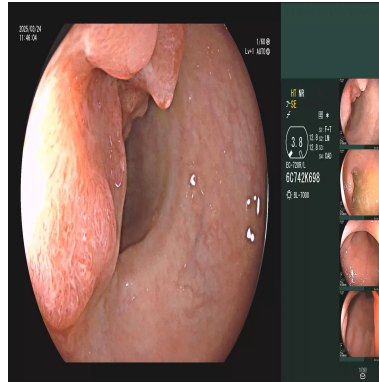

[3]Sigmoid Colon
rectosigmoid colon 20 cm from AV



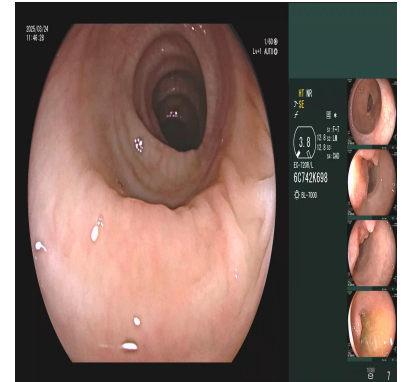

[4]Descending Colon



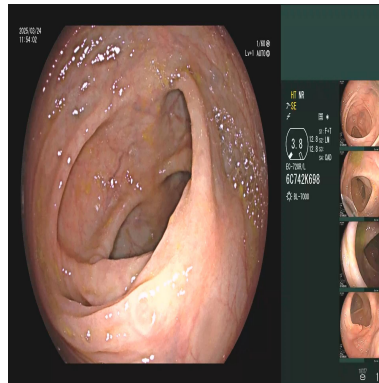

[5]Splenic flexure



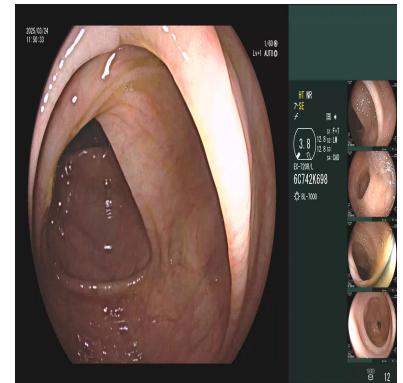

[6]Transverse Colon



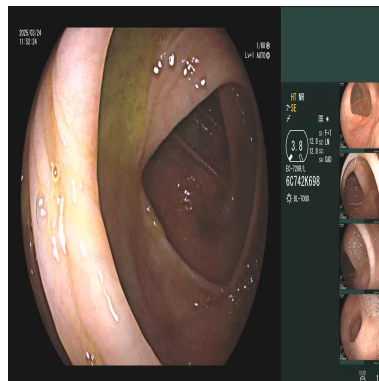

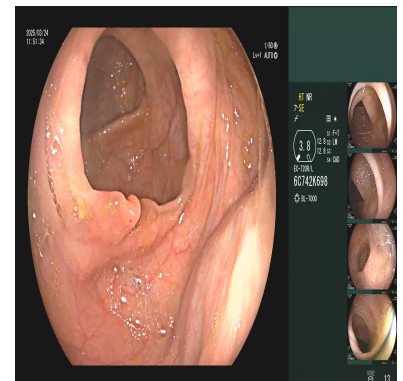

Signature _____ พญ.พนิดา เพียรซ์

Reported by EndoCAPTURE