



โรงพยาบาลศิริราช

212 หมู่ 2 มิตรภาพ 212 ถ. มิตรภาพ
ตำบล มิตรภาพ อำเภอสีคิ้ว นครราชสีมา
30140

HN : 490132021

Name : นายประดิษฐ์ เกินสะเกตุ
Age : 01-01-1969 (56 ปี)

AN :

Gender: Male
Location :

โครงการคัดกรองมะเร็งลำไส้

(Colonoscopy Screening)

Screening Report (Colonoscopy)

Operation Date : 24-03-2568 09:52:30

Treatment Coverage :

ENDOSCOPIST

ASSISTANTS

ATTENDENT

พว.อรรถพร ปฏิวงศ์ไพศาล

N/A

PATIENT IN: 09:52:30

OPERATION TIME : 09:52:30 - 10:24:36 (32
Minutes)

WITHDRAWAL TIME : - 10:24:36 (624 Minutes)

INSERTION TIME : 09:52:30 - 00000000 (592
Minutes)

PLACE :

ENDOSCOPE USED : medica SN 00000 [medica]

BRIEF HISTORY : constipation

INDICATION : Bowel Habit Change

ANESTHESIA : IV sedation

MEDICATION : N/A

PRE-DIAGNOSTIC : bowel habit change

BOWEL PREPARATION : Good

TECHNIQUE : None

FINDINGS:

Anal canal:	Normal
Rectum:	Normal
Sigmoid Colon:	sessile polyp
Descending Colon:	Normal
Splenic flexure:	Normal
Transverse Colon:	Normal
Hepatic flexure:	Normal
Ascending Colon:	Normal
Appendiceal Orifice:	Normal
Cecum:	Normal
Terminal ileum:	Normal

POST-DIAGNOSTIC

K635 Colonic polyp

PROCEDURE

4542 Polypectomy

SPECIMEN : colonic polyp 1 Bottle

COMPLICATION : None Complication

ESTIMATED BLOOD LOSS : N/A

BLOOD TRANSFUSION : N/A

PLAN : N/A



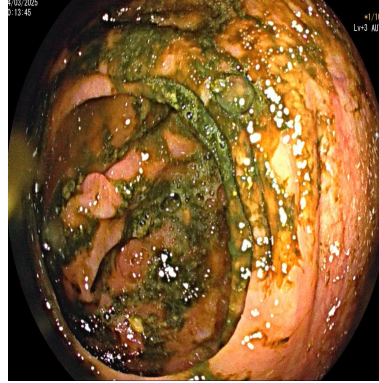

[1]Cecum



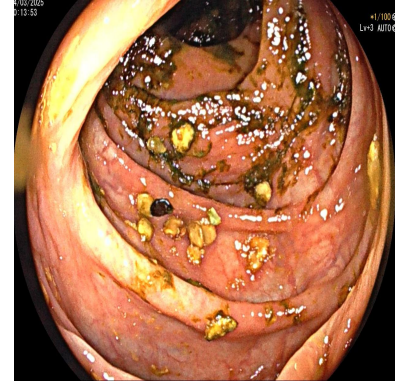

[2]Ascending Colon



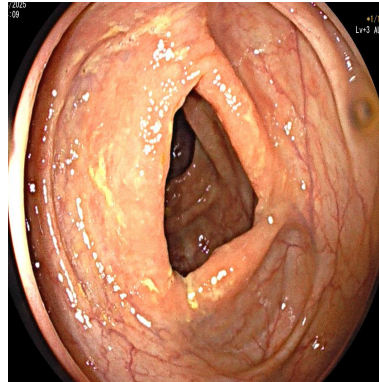

[3]Transverse Colon



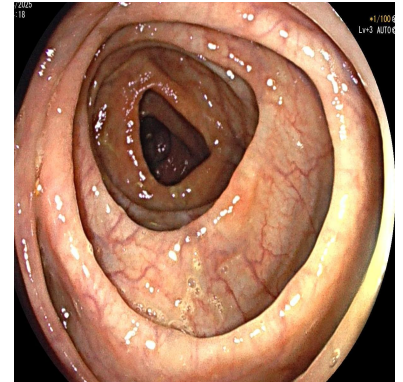

[4]Transverse Colon



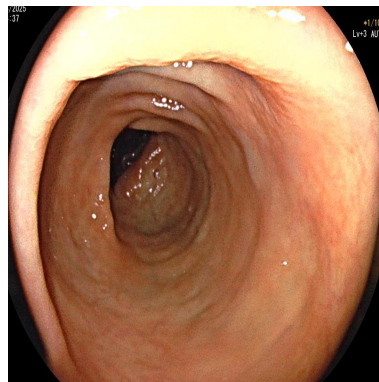

[5]Descending Colon



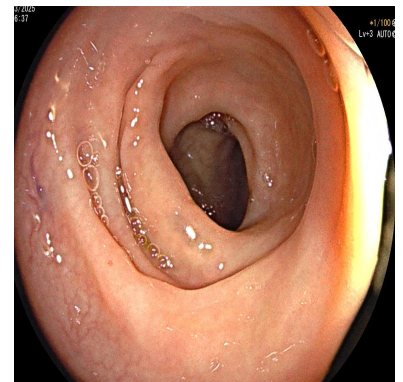

[6]Sigmoid Colon



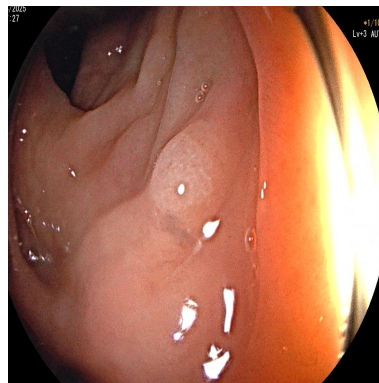

[7]polyp



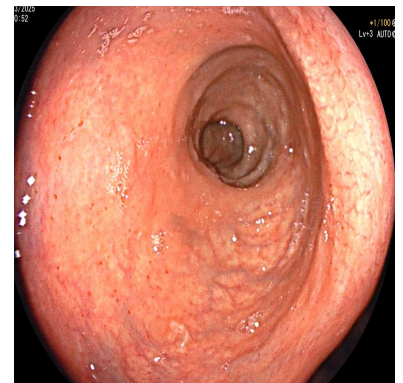

[8]Rectum

Signature

พว.อรรถพร ปฏิวงศ์ไพศาล

Reported by EndoCAPTURE