



โรงพยาบาลสิทิว

212 หมู่ 2 มิตรภาพ 212 ถ. มิตรภาพ
ตำบล มิตรภาพ อำเภอสิติว นครราชสีมา
30140

HN : 490134165

Name : นางสาวสุพรรณิ บินโหล
Age : 01-01-1969 (56 ปี)

AN :

Gender: Female
Location :

โครงการคัดกรองมะเร็งลำไส้

(Colonoscopy Screening)

Screening Report (Colonoscopy)

Operation Date : 24-03-2568 10:52:52

Treatment Coverage :

ENDOSCOPIST

ASSISTANTS

ATTENDENT

นพ.อรรถพร ปฏิวงศ์ไพศาล

N/A

PATIENT IN: 10:52:52

OPERATION TIME : 10:52:52 - 10:59:00 (6 Minutes)

WITHDRAWAL TIME : - 10:59:00 (659 Minutes)

INSERTION TIME : 10:52:52 - 00000000 (652 Minutes)

PLACE :

ENDOSCOPE USED : medica SN 00000 [medica]

BRIEF HISTORY : FIT+

INDICATION : Fit Positive

ANESTHESIA : IV sedation

MEDICATION : N/A

PRE-DIAGNOSTIC :

BOWEL PREPARATION : Excellent

TECHNIQUE : None

FINDINGS:

Anal canal:	Normal
Rectum:	Normal
Sigmoid Colon:	Normal
Descending Colon:	Normal
Splenic flexure:	Normal
Transverse Colon:	Normal
Hepatic flexure:	Normal
Ascending Colon:	Normal
Appendiceal Orifice:	Normal
Cecum:	Normal
Terminal ileum:	Normal

POST-DIAGNOSTIC

Normal Colonoscopy

PROCEDURE

4523 Colonoscopy

COMPLICATION : No Immediate Complication

ESTIMATED BLOOD LOSS : N/A

BLOOD TRANSFUSION : N/A

PLAN : N/A



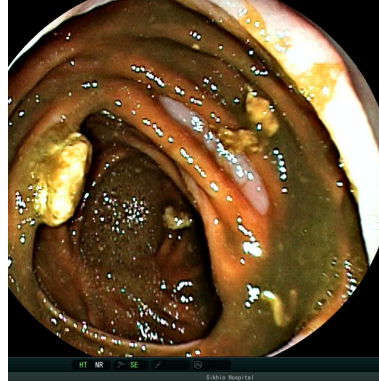

[1]Cecum



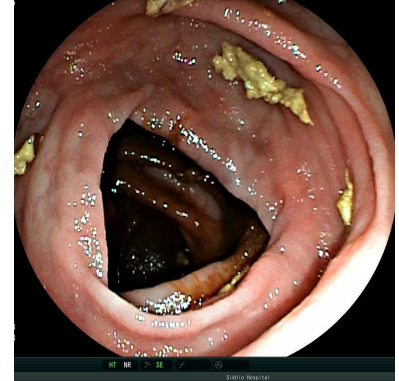

[2]Ascending Colon



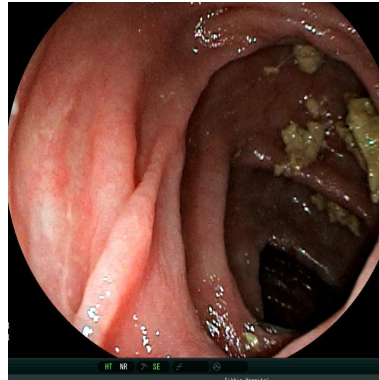

[3]Hepatic flexure



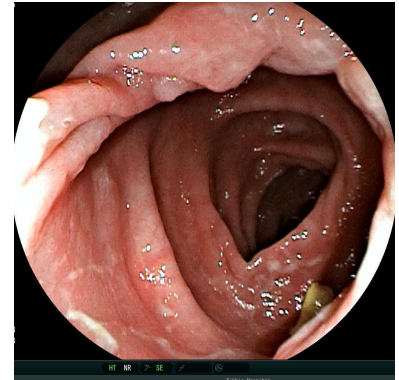

[4]Transverse Colon



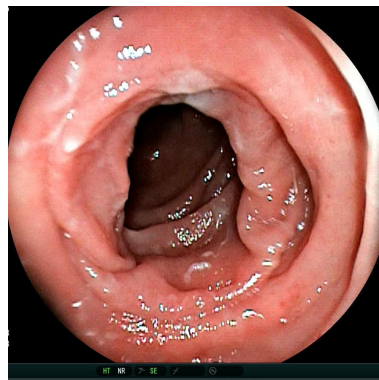

[5]Descending Colon



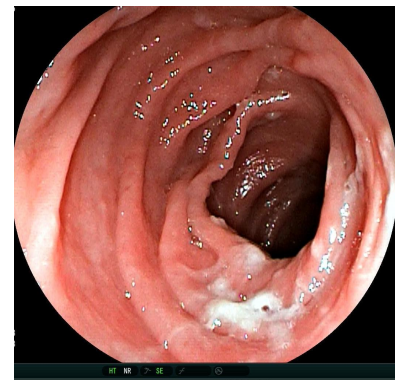

[6]Sigmoid Colon



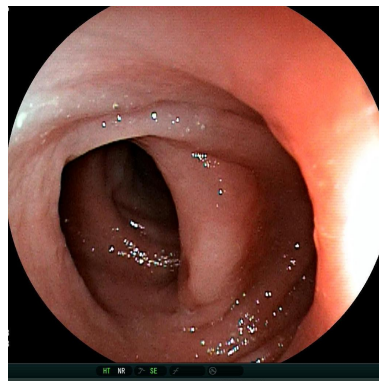

[7]Sigmoid Colon



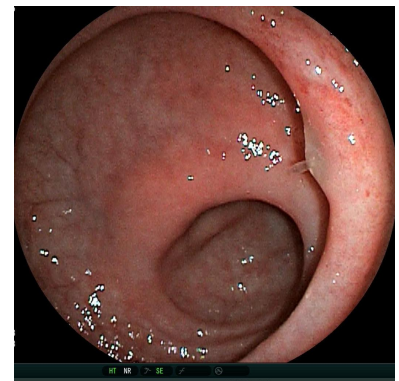

[8]Rectum

Signature _____ นพ.อรรถพร ปฏิวงศ์ไพศาล

Reported by EndoCAPTURE