



โรงพยาบาลสิคิ๋ว

212 หมู่ 2 มิตรภาพ 212 ถ. มิตรภาพ
ตำบล มิตรภาพ อำเภอสิคิ๋ว นครราชสีมา
30140

HN : 490143287

Name : นางสาวรสสุคนธ์ เลิศวิชาวุฒิ
Age : 01-01-1964 (61 ปี)

AN :

Gender: Female
Location :

โครงการคัดกรองมะเร็งลำไส้

(Colonoscopy Screening)

Screening Report (Colonoscopy)

Operation Date : 25-03-2568 09:22:38

Treatment Coverage :

ENDOSCOPIST

นพ.อรรถพร ปฏิวงศ์ไพศาล

ASSISTANTS

N/A

ATTENDENT

PATIENT IN: 09:22:38

OPERATION TIME : 09:22:38 - 09:33:41 (11
Minutes)

WITHDRAWAL TIME : - 09:33:41 (573 Minutes)

INSERTION TIME : 09:22:38 - 00000000 (562
Minutes)

PLACE :

ENDOSCOPE USED : medica SN 00000 [medica]

BRIEF HISTORY : FIT+

INDICATION : Fit Positive

ANESTHESIA : N/A

MEDICATION : N/A

PRE-DIAGNOSTIC :

BOWEL PREPARATION : Excellent

TECHNIQUE : None

FINDINGS:

Anal canal:	Normal
Rectum:	Normal
Sigmoid Colon:	sessile polyp at 30 cm
Descending Colon:	Normal
Splenic flexure:	Normal
Transverse Colon:	Normal
Hepatic flexure:	Normal
Ascending Colon:	Normal
Appendiceal Orifice:	Normal
Cecum:	Normal
Terminal ileum:	Normal

POST-DIAGNOSTIC

K635 Colonic polyp

PROCEDURE

4523 Colonoscopy

4542 Polypectomy

SPECIMEN : polyp 1 Bottle

COMPLICATION : None Complication

ESTIMATED BLOOD LOSS : N/A

BLOOD TRANSFUSION : N/A

PLAN : N/A



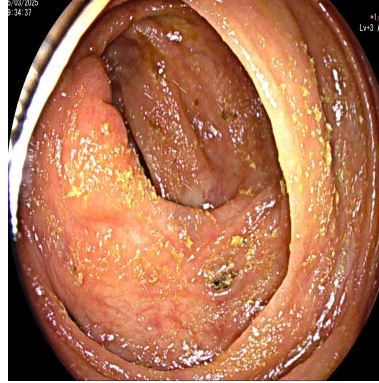

[1]Cecum



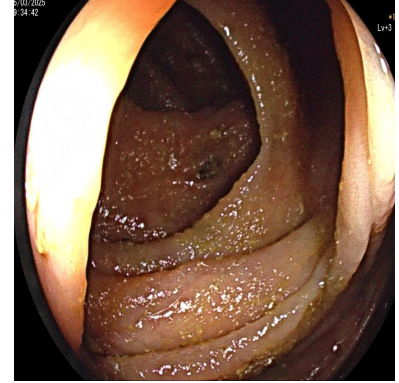

[2]Ascending Colon



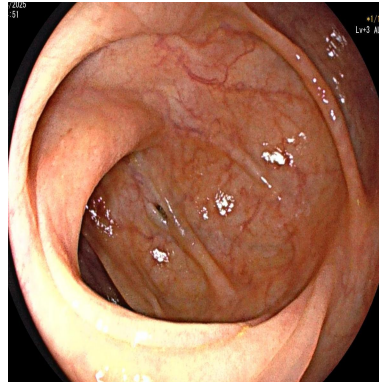

[3]Hepatic flexure



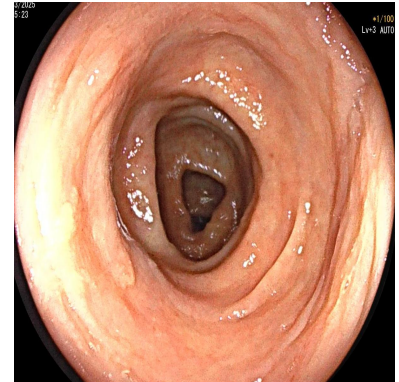

[4]Transverse Colon



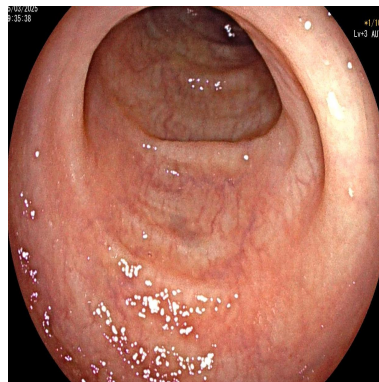

[5]Splenic flexure



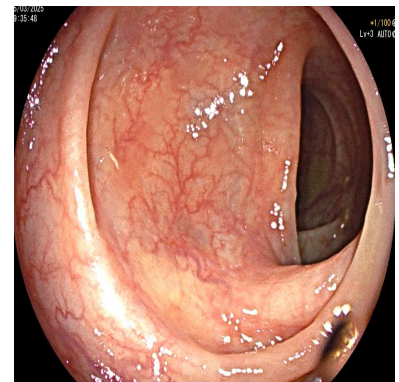

[6]Descending Colon



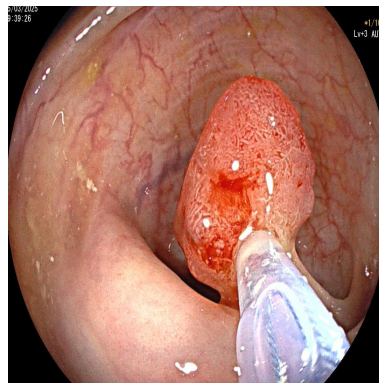

[7]Sigmoid Colon



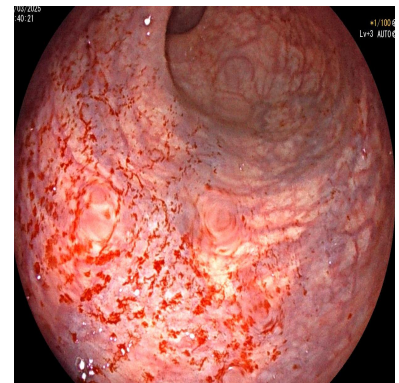

[8]Rectum

Signature

นพ.อรรถพร ปฏิวงศ์ไพศาล

Reported by EndoCAPTURE