



โรงพยาบาลศิริราช

212 หมู่ 2 มิตรภาพ 212 ถ. มิตรภาพ
ตำบล มิตรภาพ อำเภอศิริราช นครราชสีมา
30140

HN : 500151265

Name : นายบุญไผ่ พรหมพันธ์
Age : 01-01-1958 (67 ปี)

AN :

Gender: Male
Location :

โครงการคัดกรองมะเร็งลำไส้
(Colonoscopy Screening)

Operation Date : 24-03-2568 10:45:48
Treatment Coverage :

Screening Report (Colonoscopy)

ENDOSCOPIST

พญ.สุรลีนี บุญธรรม

ASSISTANTS

N/A

ATTENDENT

PATIENT IN: 10:45:48

OPERATION TIME : 10:45:48 - 11:05:23 (19 Minutes)

WITHDRAWAL TIME : - 11:05:23 (665 Minutes)

INSERTION TIME : 10:45:48 - 00000000 (645 Minutes)

PLACE : Station02

ENDOSCOPE USED : medica SN 00000 [medica]

BRIEF HISTORY : fit+

INDICATION :

ANESTHESIA : N/A

MEDICATION : N/A

PRE-DIAGNOSTIC :

BOWEL PREPARATION : None

TECHNIQUE : None

FINDINGS:

Anal canal:	Normal
Rectum:	Normal
Sigmoid Colon:	Normal
Descending Colon:	Normal
Splenic flexure:	Normal
Transverse Colon:	Normal
Hepatic flexure:	Normal
Ascending Colon:	Normal
Appendiceal Orifice:	Normal
Cecum:	Normal
Terminal ileum:	Normal

POST-DIAGNOSTIC

K635 Colonic polyp

PROCEDURE

4542 Polypectomy

COMPLICATION : None Complication

ESTIMATED BLOOD LOSS : N/A

BLOOD TRANSFUSION : N/A

PLAN : N/A

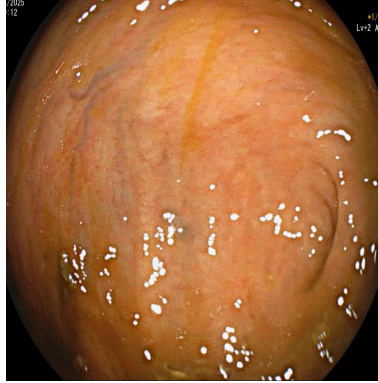

[1]Cecum

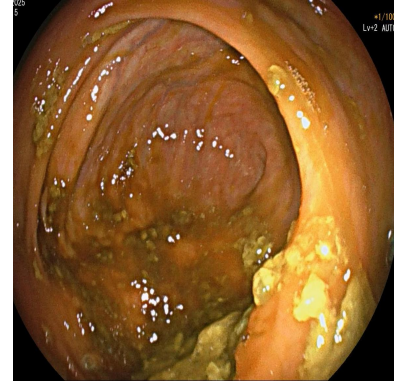

[2]Ascending Colon

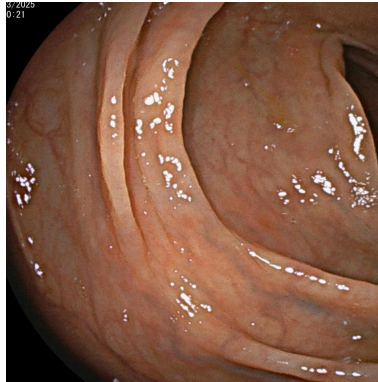

[3]Transverse Colon

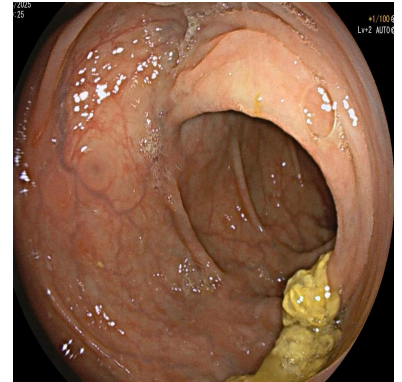

[4]Descending Colon

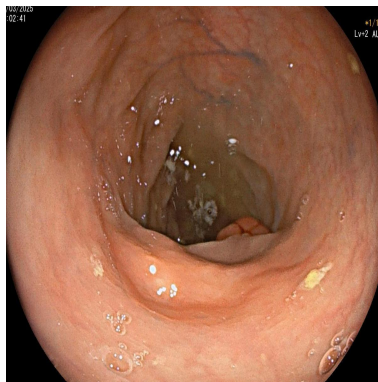

[5]Descending Colon

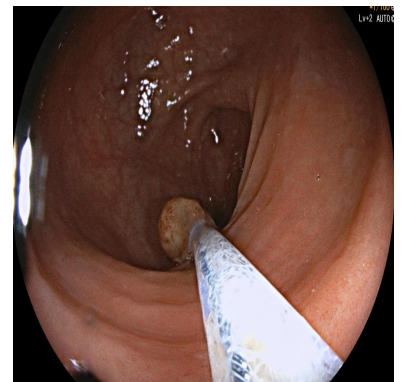

[6]Descending Colon

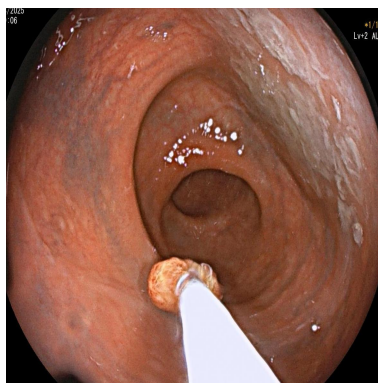

[7]Anal canal

Signature _____ พญ.สุรลีนี บุญธรรม

Reported by EndoCAPTURE