



โรงพยาบาลศิริราช

212 หมู่ 2 มิตรภาพ 212 ถ. มิตรภาพ
ตำบล มิตรภาพ อำเภอศิริราช นครราชสีมา
30140

HN : 510155708

Name : นายประกอบ โอนสันเทียะ
Age : 01-01-1965 (60 ปี)

AN :

Gender: Male
Location :

โครงการคัดกรองมะเร็งลำไส้

(Colonoscopy Screening)

Screening Report (Colonoscopy)

Operation Date : 24-03-2568 10:31:58

Treatment Coverage :

ENDOSCOPIST

พญ.พนิดา เพียรซ์

ASSISTANTS

N/A

ATTENDENT

PATIENT IN: 10:31:58

OPERATION TIME : 10:31:58 - 10:44:59 (13
Minutes)

WITHDRAWAL TIME : - 10:44:59 (644 Minutes)

INSERTION TIME : 10:31:58 - 00000000 (631
Minutes)

PLACE : Station 1

ENDOSCOPE USED : medica SN 00000 [medica]

BRIEF HISTORY :

INDICATION : Fit Positive

ANESTHESIA : IV sedation

MEDICATION : N/A

BOWEL PREPARATION : Fair

TECHNIQUE : CO2 Sufflation

Water Exchange

FINDINGS:

Anal canal:

Rectum:

Unremarkable
proctitis, no ulcer, no
mass

Sigmoid Colon:

Descending Colon:

Splenic flexure:

Transverse Colon:

Unremarkable

Unremarkable

Unremarkable

polyp 0.3 cm s/p

polypectomy

Unremarkable

Unremarkable

Unremarkable

Unremarkable

Hepatic flexure:

Ascending Colon:

Appendiceal Orifice:

Cecum:

Terminal ileum:

POST-DIAGNOSTIC

K635 Colonic polyp

PROCEDURE

4542 Polypectomy

COMPLICATION : None Complication

ESTIMATED BLOOD LOSS : 0 ml.

BLOOD TRANSFUSION : - ml.

PLAN : N/A



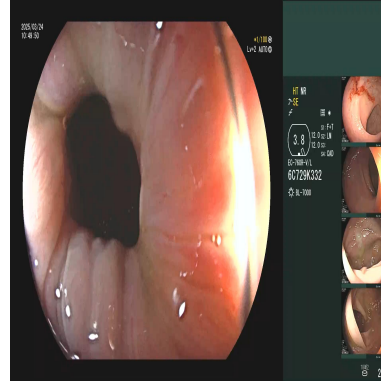

[1]Anal canal



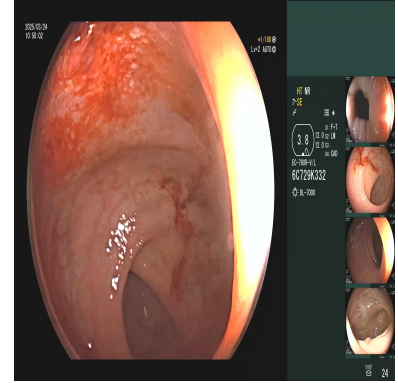

[2]Rectum



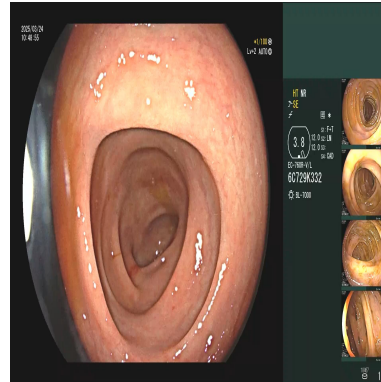

[3]Sigmoid Colon



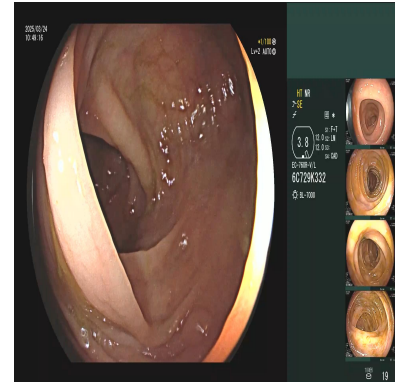

[4]Descending Colon



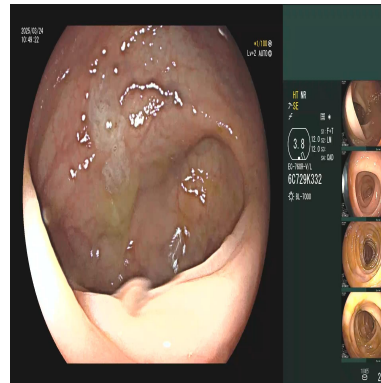

[5]Hepatic flexure



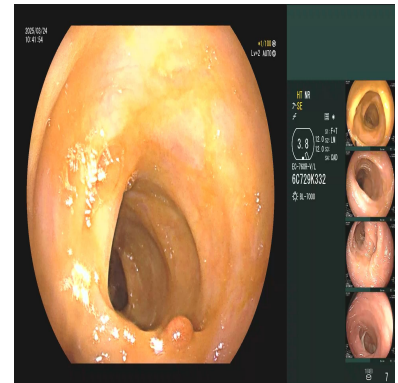

[6]Transverse Colon



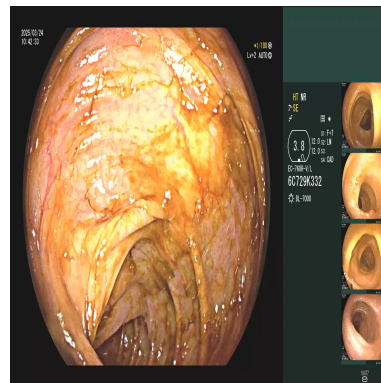

[7]Hepatic flexure



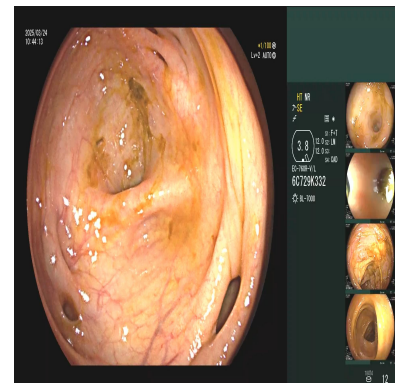

[8]Appendiceal Orifice

Signature _____ พญ.พนิดา เพียรซ์

Reported by EndoCAPTURE