



โรงพยาบาลสิทิว

212 หมู่ 2 มิตรภาพ 212 ถ. มิตรภาพ  
ตำบล มิตรภาพ อำเภอสิทิว นครราชสีมา  
30140

HN : 510161293

Name : นางสาวสมบุญ รอดจันทิก  
Age : 01-01-1960 ( 65 ปี )

AN :

Gender: Female  
Location :

โครงการคัดกรองมะเร็งลำไส้

(Colonoscopy Screening)

Screening Report (Colonoscopy)

Operation Date : 25-03-2568 10:21:14

Treatment Coverage :

ENDOSCOPIST

พญ.สุราณี บุญธรรม

ASSISTANTS

N/A

ATTENDENT

PATIENT IN: 10:21:14

OPERATION TIME : 10:21:14 - 10:57:06 ( 35  
Minutes )

WITHDRAWAL TIME : - 10:57:06 (657 Minutes)

INSERTION TIME : 10:21:14 - 00000000 ( 621  
Minutes )

PLACE : Station02

ENDOSCOPE USED : medica SN 00000 [medica]

BRIEF HISTORY : fit+

INDICATION :

ANESTHESIA : N/A

MEDICATION : N/A

PRE-DIAGNOSTIC :

BOWEL PREPARATION : Excellent

TECHNIQUE : None

FINDINGS:

|                      |                                                     |
|----------------------|-----------------------------------------------------|
| Anal canal:          | Normal                                              |
| Rectum:              | Normal                                              |
| Sigmoid Colon:       | Normal                                              |
| Descending Colon:    | Normal                                              |
| Splenic flexure:     | limit at splenic flexure<br>due to severe redundant |
| Transverse Colon:    | N/A                                                 |
| Hepatic flexure:     | N/A                                                 |
| Ascending Colon:     | N/A                                                 |
| Appendiceal Orifice: | N/A                                                 |
| Cecum:               | N/A                                                 |
| Terminal ileum:      | N/A                                                 |

POST-DIAGNOSTIC

Normal Colonoscopy, limit at splenic flexure  
due to severe redundant sigmoid colon

PROCEDURE

COMPLICATION : None Complication

ESTIMATED BLOOD LOSS : N/A

BLOOD TRANSFUSION : N/A

PLAN : N/A



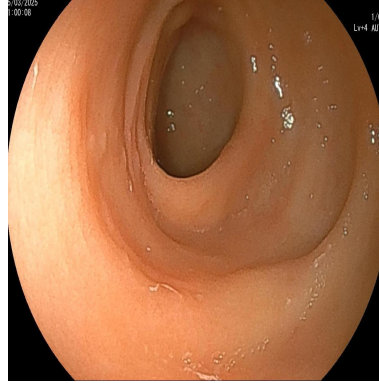

[1]Anal canal



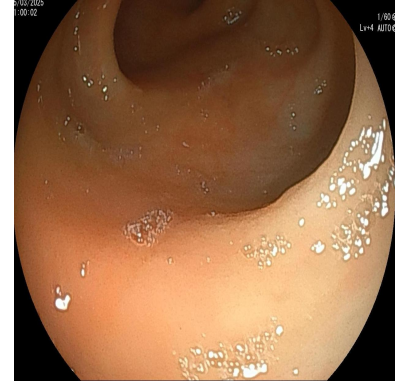

[2]Rectum



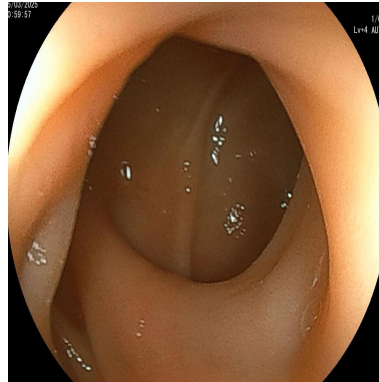

[3]Sigmoid Colon



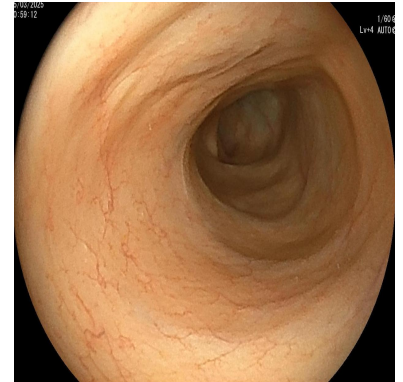

[4]Sigmoid Colon



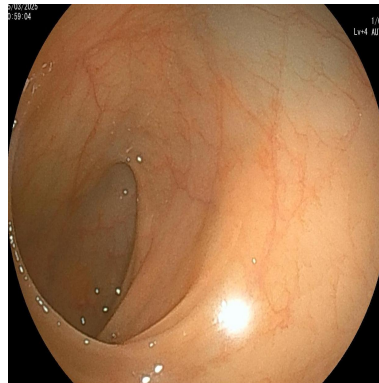

[5]Sigmoid Colon



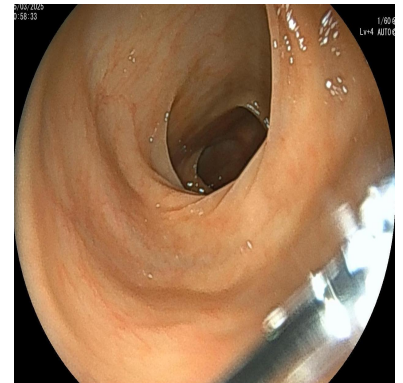

[6]Descending Colon



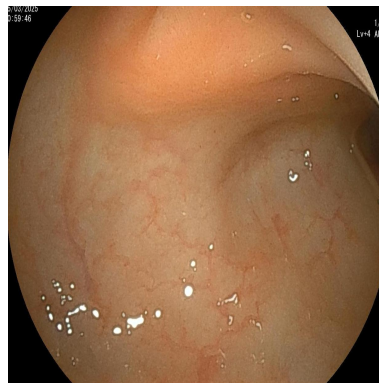

[7]Splenic flexure

Signature \_\_\_\_\_ พญ.สุราณี บุญธรรม

Reported by EndoCAPTURE