



โรงพยาบาลสิทิว

212 หมู่ 2 มิตรภาพ 212 ถ. มิตรภาพ
ตำบล มิตรภาพ อำเภอสิทิว นครราชสีมา
30140

HN : 540193265

Name : นางบัวผัน เชิดชู
Age : 01-01-1962 (63 ปี)

AN :

Gender: Female
Location :

โครงการคัดกรองมะเร็งลำไส้

(Colonoscopy Screening)

Screening Report (Colonoscopy)

Operation Date : 25-03-2568 10:56:01

Treatment Coverage :

ENDOSCOPIST

นพ.วัชรพงษ์ พิมพ์

ASSISTANTS

N/A

ATTENDENT

นพ.วัชรพงษ์ พิมพ์

PATIENT IN: 10:56:01

OPERATION TIME : 10:56:01 - 11:08:30 (12
Minutes)

WITHDRAWAL TIME : - 11:08:30 (668 Minutes)

INSERTION TIME : 10:56:01 - 00000000 (656
Minutes)

PLACE :

ENDOSCOPE USED : medica SN 00000 [medica]

BRIEF HISTORY :

INDICATION : CRC screening

ANESTHESIA : N/A

MEDICATION : N/A

BOWEL PREPARATION : Good

TECHNIQUE : None

FINDINGS:

Anal canal:

Normal

Rectum:

Normal

Sigmoid Colon:

Normal

Descending Colon:

Normal

Splenic flexure:

Normal

Transverse Colon:

Normal

Hepatic flexure:

Normal

Ascending Colon:

Normal

Appendiceal Orifice:

Normal

Cecum:

Normal

Terminal ileum:

N/A

POST-DIAGNOSTIC

Normal Colonoscopy

PROCEDURE

4523 Colonoscopy

COMPLICATION : No Immediate Complication

ESTIMATED BLOOD LOSS : N/A

BLOOD TRANSFUSION : N/A

PLAN : N/A



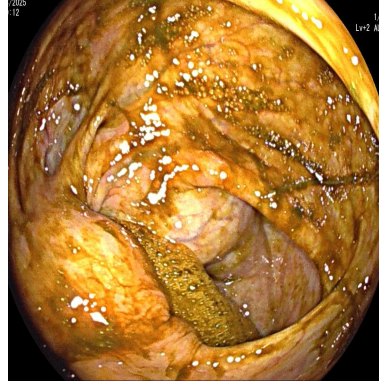

[1]



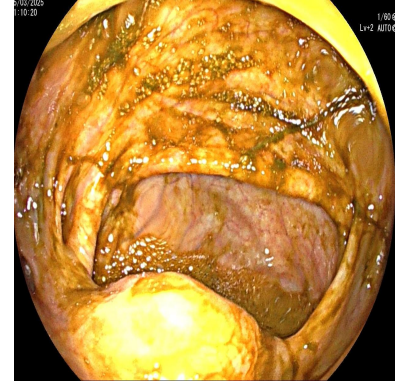

[2]



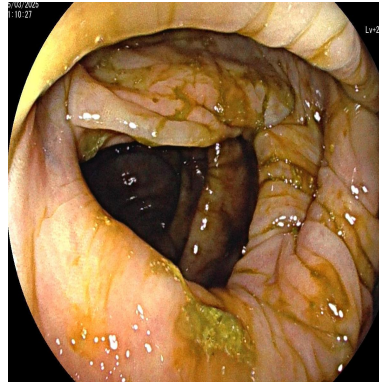

[3]



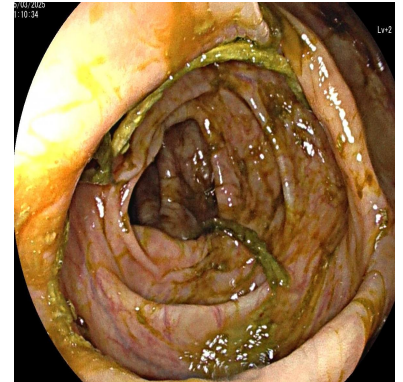

[4]



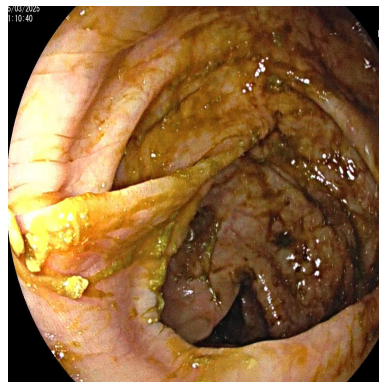

[5]



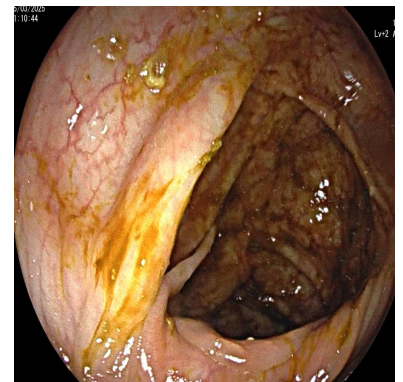

[6]



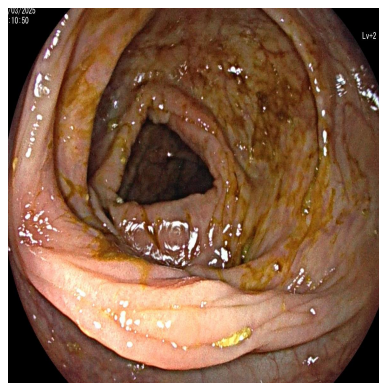

[7]



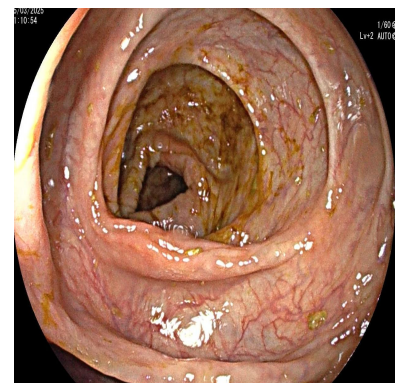

[8]

Signature _____ นพ.วัชรพงษ์ พิมพ์

Reported by EndoCAPTURE



โรงพยาบาลศิริราช

212 หมู่ 2 มิตรภาพ 212 ถ. มิตรภาพ
ตำบล มิตรภาพ อำเภอสัตหีบ นครราชสีมา
30140

HN : 540193265

Name : นางบัวผัน เชิดชู
Age : 01-01-1962 (63 ปี)

AN :

Gender: Female
Location :

โครงการคัดกรองมะเร็งลำไส้

(Colonoscopy Screening)

Screening Report (Colonoscopy)

Operation Date : 25-03-2568 10:56:01

Treatment Coverage :



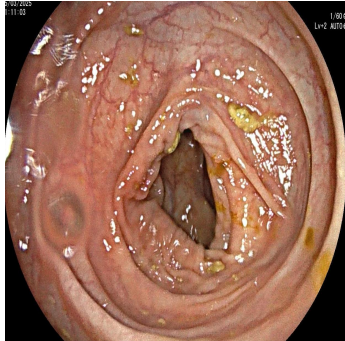

[9]



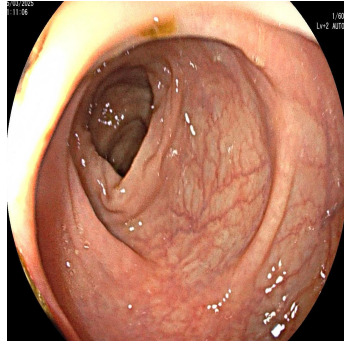

[10]



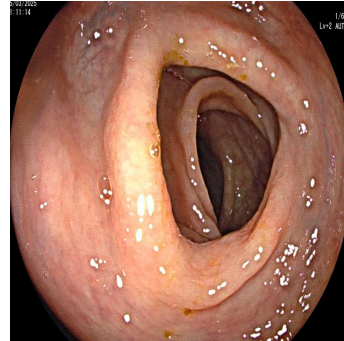

[11]



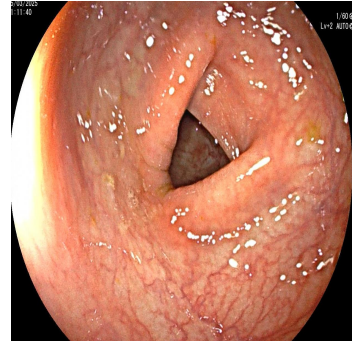

[12]



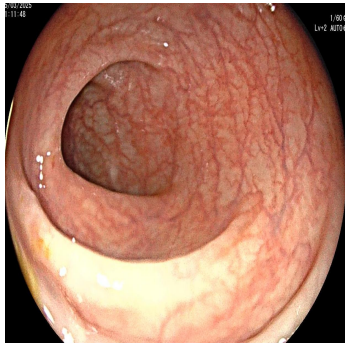

[13]



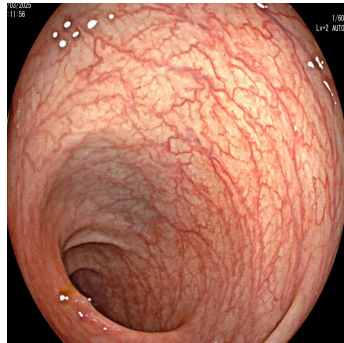

[14]



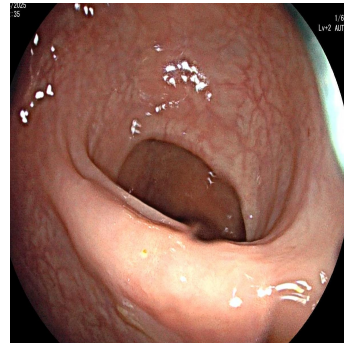

[15]



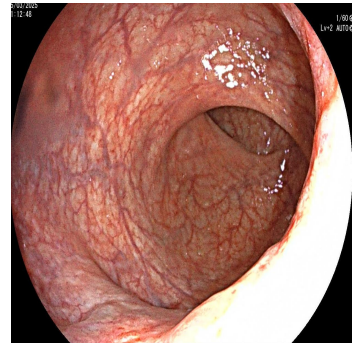

[16]

Signature _____ นว.วัชรพงษ์ พิมพ์า

Reported by EndoCAPTURE