



โรงพยาบาลสิทิว

212 หมู่ 2 มิตรภาพ 212 ถ. มิตรภาพ
ตำบล มิตรภาพ อำเภอสิทิว นครราชสีมา
30140

HN : 560209516

Name : นางพยอม ดุนกลาง
Age : 01-01-1973 (52 ปี)

AN :

Gender: Female
Location :

โครงการคัดกรองมะเร็งลำไส้

(Colonoscopy Screening)

Screening Report (Colonoscopy)

Operation Date : 24-03-2568 11:09:20

Treatment Coverage :

ENDOSCOPIST

พญ.สุราณี บุญรรณ

ASSISTANTS

N/A

ATTENDENT

PATIENT IN: 11:09:20

OPERATION TIME : 11:09:20 - 11:33:16 (23
Minutes)

WITHDRAWAL TIME : - 11:33:16 (693 Minutes)

INSERTION TIME : 11:09:20 - 00000000 (669
Minutes)

PLACE : Station02

ENDOSCOPE USED : medica SN 00000 [medica]

BRIEF HISTORY : fit+

INDICATION :

ANESTHESIA : N/A

MEDICATION : N/A

PRE-DIAGNOSTIC : fit+

BOWEL PREPARATION : Good

TECHNIQUE : None

FINDINGS:

Anal canal:	Normal
Rectum:	Normal
Sigmoid Colon:	polyp 20 cm from AV
Descending Colon:	Normal
Splenic flexure:	Normal
Transverse Colon:	Normal
Hepatic flexure:	Normal
Ascending Colon:	Normal
Appendiceal Orifice:	Normal
Cecum:	Normal
Terminal ileum:	Normal

POST-DIAGNOSTIC

K635 Colonic polyp

PROCEDURE

4542 Polypectomy

COMPLICATION : None Complication

ESTIMATED BLOOD LOSS : N/A

BLOOD TRANSFUSION : N/A

PLAN : N/A



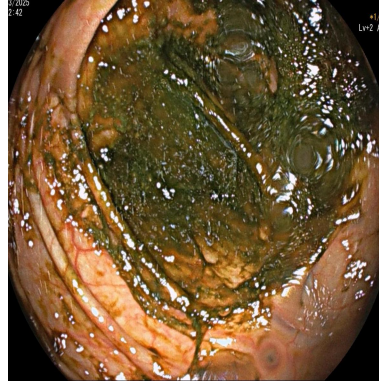

[1]Cecum



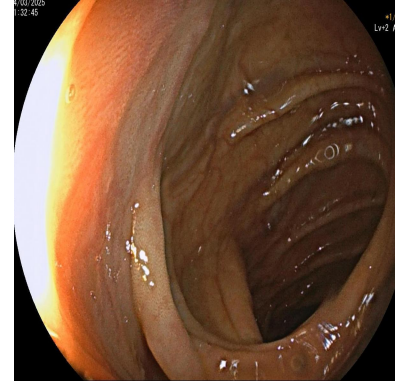

[2]Ascending Colon



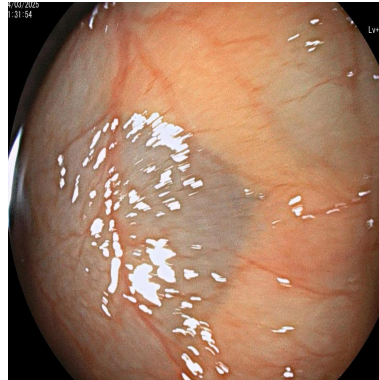

[3]Transverse Colon



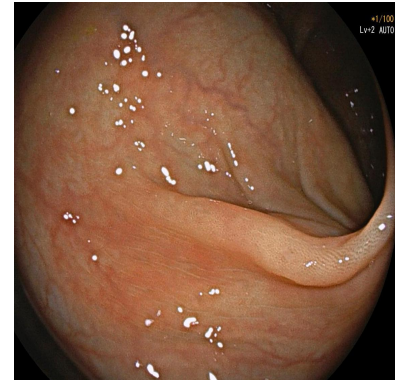

[4]Descending Colon



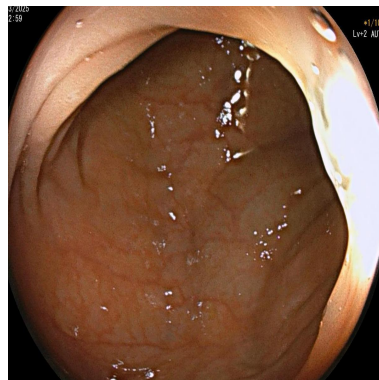

[5]Sigmoid Colon



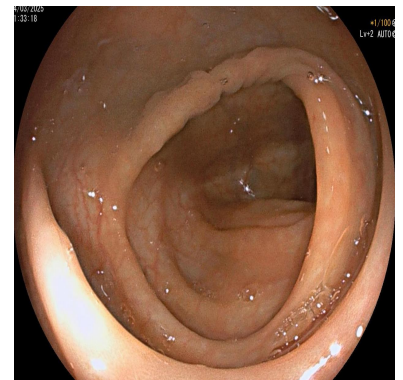

[6]Sigmoid Colon



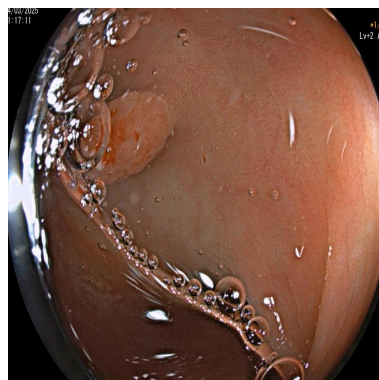

[7]Sigmoid Colon



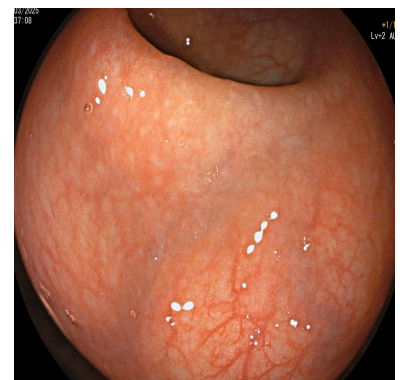

[8]Anal canal

Signature

พญ.สุราณี บุญรรณ

Reported by EndoCAPTURE