



โรงพยาบาลศิริราช

212 หมู่ 2 มิตรภาพ 212 ถ. มิตรภาพ
ตำบล มิตรภาพ อำเภอสีคิ้ว นครราชสีมา
30140

HN : 620267689

Name : นายเฉลิม เพ็ญชัย
Age : 01-01-1957 (68 ปี)

AN :

Gender: Male
Location :

โครงการคัดกรองมะเร็งลำไส้

(Colonoscopy Screening)

Screening Report (Colonoscopy)

Operation Date : 24-03-2568 10:52:35

Treatment Coverage :

ENDOSCOPIST

พญ.พนิดา เพ็ญชัย

ASSISTANTS

N/A

ATTENDENT

PATIENT IN: 10:52:35

OPERATION TIME : 10:52:35 - 11:01:08 (8 Minutes)

WITHDRAWAL TIME : - 11:01:08 (661 Minutes)

INSERTION TIME : 10:52:35 - 00000000 (652 Minutes)

PLACE : Station 1

ENDOSCOPE USED : medica SN 00000 [medica]

BRIEF HISTORY :

INDICATION : Fit Positive

ANESTHESIA : IV sedation

MEDICATION : N/A

BOWEL PREPARATION : Poor

TECHNIQUE : CO2 Sufflation

FINDINGS:

Anal canal:

Unremarkable

Rectum:

Unremarkable

Sigmoid Colon:

Unremarkable

Descending Colon:

Unremarkable

Splenic flexure:

Unremarkable

Transverse Colon:

Unremarkable

Hepatic flexure:

Unremarkable

Ascending Colon:

Unremarkable

Appendiceal Orifice:

Unremarkable

Cecum:

Unremarkable

Terminal ileum:

Unremarkable

POST-DIAGNOSTIC

Normal Colonoscopy

PROCEDURE

4523 Colonoscopy

COMPLICATION : None Complication

ESTIMATED BLOOD LOSS : 0 ml.

BLOOD TRANSFUSION : - ml.

PLAN : N/A



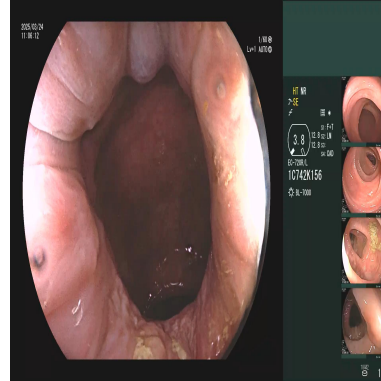

[1]Anal canal



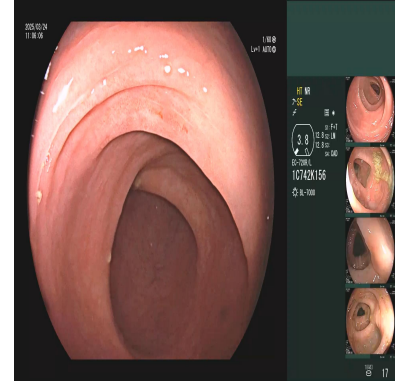

[2]Rectum



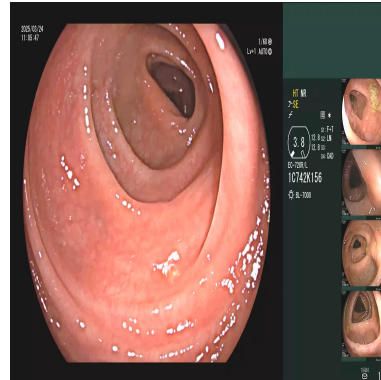

[3]Sigmoid Colon



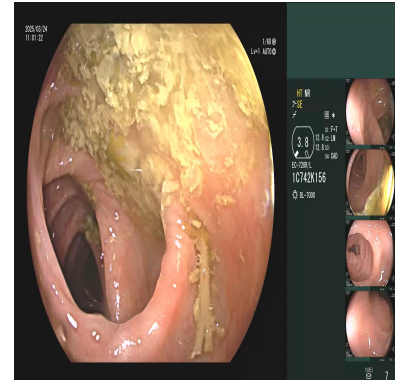

[4]Descending Colon



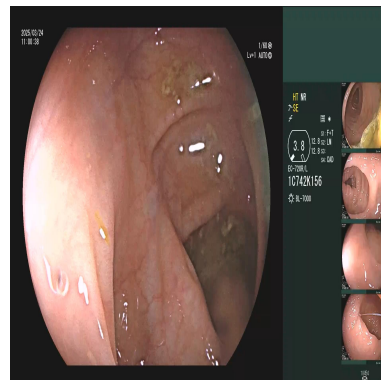

[5]Splenic flexure



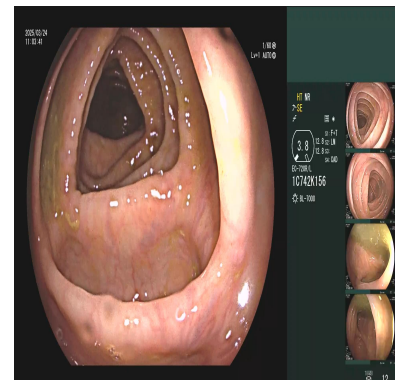

[6]Transverse Colon



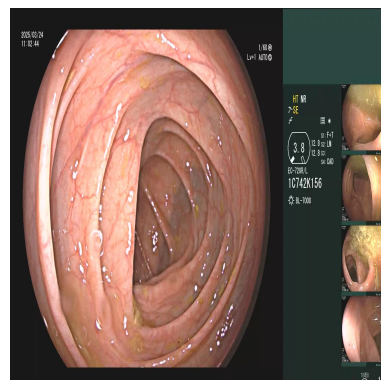

[7]Hepatic flexure



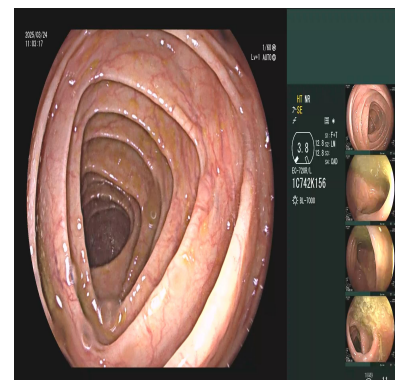

[8]Ascending Colon

Signature _____ พญ.พนิดา เพ็ญชัย

Reported by EndoCAPTURE