



โรงพยาบาลหนองก๊ก

เลขที่ 255 หมู่ 1 ถนนโชคชัย-เดชอุดม ตำบลทุ่งกระตาด อำเภอหนองก๊ก
จังหวัดบุรีรัมย์ 31210

HN : 000008652

Name : นางทัศนีย์ สีพิลา

Gender : หญิง

Age : 62 ปี

Operation Date : 28-06-2568 ()

โครงการคัดกรองมะเร็งลำไส้ (Colonoscopy Screening)
Screening Report (Colonoscopy)

ENDOSCOPIST

พว.กฤตยา อุ้วีเชียย

ASSISTANTS

N/A

ATTENDENT

PATIENT IN: -
OPERATION TIME: -
WITHDRAWAL TIME: -
INSERTION TIME: -
PLACE:
ENDOSCOPE USED:
BRIEF HISTORY: FIT positive
INDICATION: Fit Positive
ANESTHESIA: MAC
MEDICATION: N/A
PRE-DIAGNOSTIC: None Pre-Diagnosis
Boston Bowel Prep Score: B (SUCCESS)
BOWEL PREPARATION: None
TECHNIQUE: None
FINDINGS:

Anal canal: Normal
Rectum: Normal
Sigmoid Colon: Normal
Descending Colon: Normal
Splenic flexure: Normal
Transverse Colon: Diverticulum
Hepatic flexure: Normal
Ascending Colon: Normal
Appendiceal Orifice: Normal
Cecum: Normal
Terminal ileum: N/A

POST-DIAGNOSTIC

K573 Diverticulitis/Diverticulosis/Diverticulum

PROCEDURE

4523 Colonoscopy

COMPLICATION: No Immediate Complication

ESTIMATED BLOOD LOSS: N/A

BLOOD TRANSFUSION: N/A

PLAN: N/A

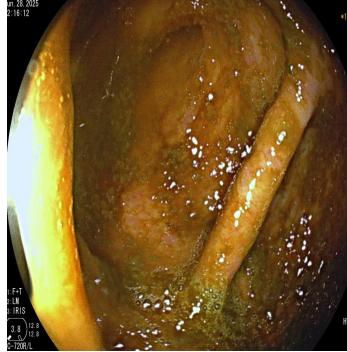

[1]Cecum

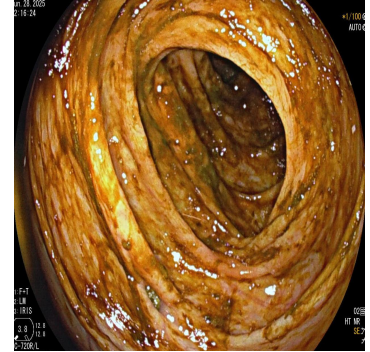

[2]Ascending Colon

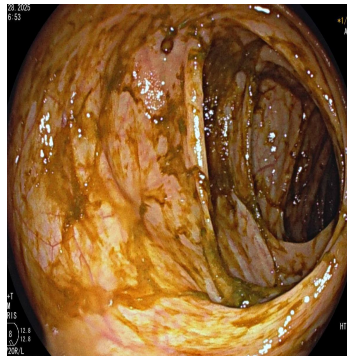

[3]Transverse Colon
Diverticulum

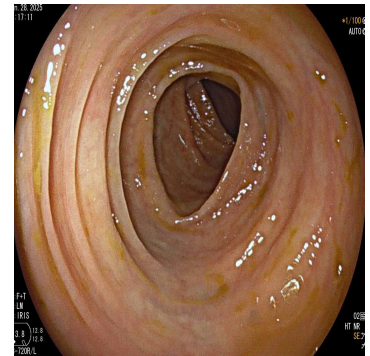

[4]Descending Colon

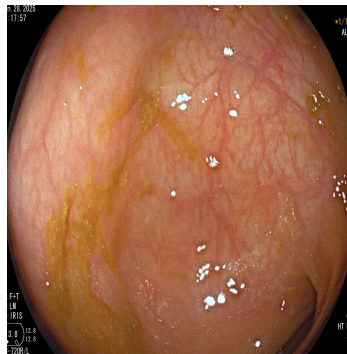

[5]Splenic flexure

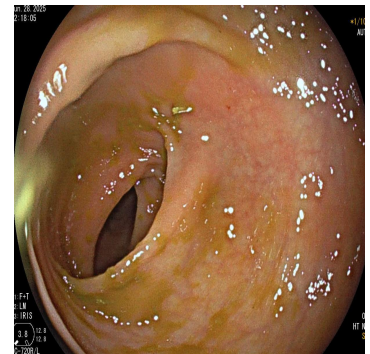

[6]Rectum

Signature

พว.กฤตยา อุ้วีเชียย

Reported by EndoCAPTURE