



โรงพยาบาลหนองกี่

เลขที่ 255 หมู่ 1 ถนนโชคชัย-เดชอุดม ตำบลทุ่งกระตาด อำเภอนองกี่
จังหวัดบุรีรัมย์ 31210

HN : 000015660

Name : แม่ชีอำพร ทำรัมย์

Gender : หญิง

Age : 60 ปี

Operation Date : 28-06-2568 ()

โครงการคัดกรองมะเร็งลำไส้ (Colonoscopy Screening)

Screening Report (Colonoscopy)

ENDOSCOPIST

นพ.ปาณิสัม ศรีอรันนัต

ASSISTANTS

N/A

ATTENDENT

นพ.ปาณิสัม ศรีอรันนัต

PATIENT IN: -

OPERATION TIME : -

WITHDRAWAL TIME : -

INSERTION TIME : -

PLACE :

ENDOSCOPE USED :

BRIEF HISTORY :

INDICATION : CRC screening

ANESTHESIA : IV sedation

MEDICATION : N/A

PRE-DIAGNOSTIC : FIT+

Boston Bowel Prep Score : B (SUCCESS)

BOWEL PREPARATION : None

TECHNIQUE : None

FINDINGS:

Anal canal:

Normal

Rectum:

Normal

Sigmoid Colon:

Normal

Descending Colon:

Normal

Splenic flexure:

Normal

Transverse Colon:

Normal

Hepatic flexure:

Normal

Ascending Colon:

Normal

Appendiceal Orifice:

Normal

Cecum:

Normal

Terminal ileum:

Normal

POST-DIAGNOSTIC

Normal Colonoscopy

PROCEDURE

4523 Colonoscopy

COMPLICATION : No Immediate Complication

ESTIMATED BLOOD LOSS : N/A

BLOOD TRANSFUSION : N/A

PLAN : N/A



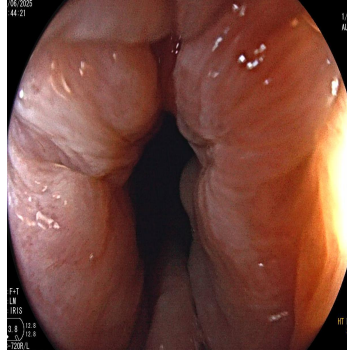

[1]Anal canal



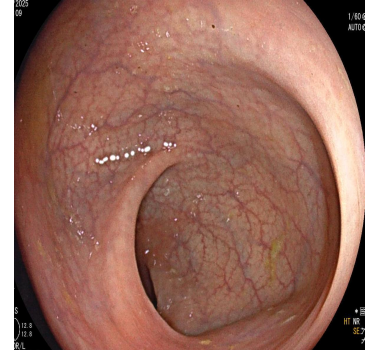

[2]Rectum



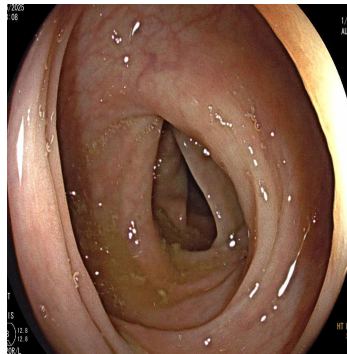

[3]Sigmoid Colon



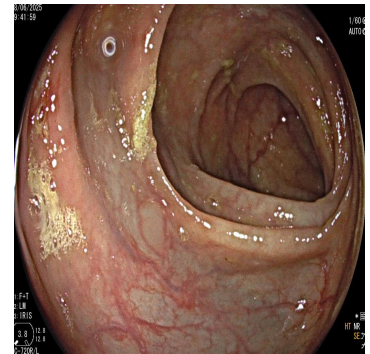

[4]Descending Colon



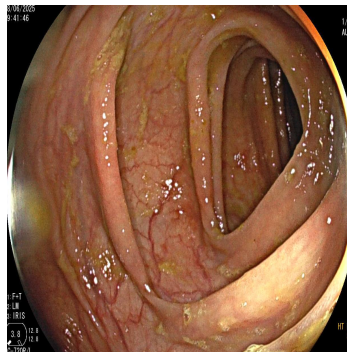

[5]Transverse Colon



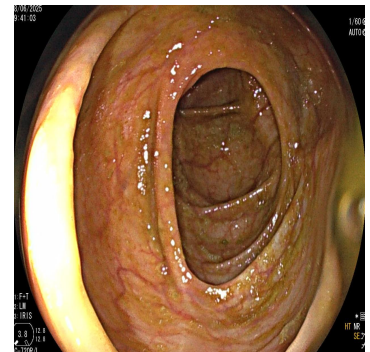

[6]Ascending Colon



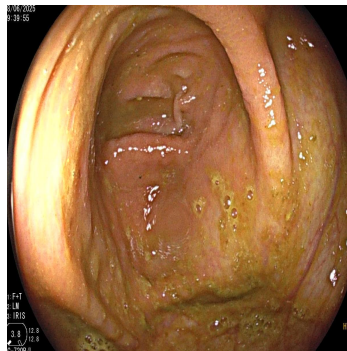

[7]Cecum



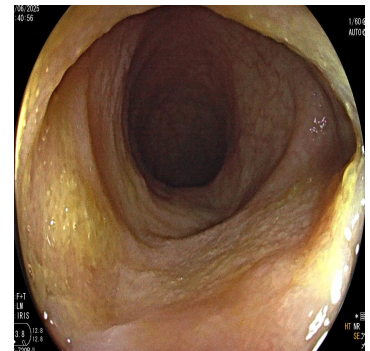

[8]Terminal ileum

Signature

นพ.ปาณิสัม ศรีอรันนัต

Reported by EndoCAPTURE