



โรงพยาบาลหนองก๊ก

เลขที่ 255 หมู่ 1 ถนนโชคชัย-เดชอุดม ตำบลทุ่งกระตาด อำเภอหนองก๊ก
จังหวัดบุรีรัมย์ 31210

HN : 000016922

Name : นางสี นามมู

Gender : หญิง

Age : 67 ปี

Operation Date : 28-06-2568 ()

โครงการคัดกรองมะเร็งลำไส้ (Colonoscopy Screening)

Screening Report (Colonoscopy)

ENDOSCOPIST

นพ.กฤตยา อุ้วีเชีย

ASSISTANTS

N/A

ATTENDENT

PATIENT IN: -

OPERATION TIME: -

WITHDRAWAL TIME: -

INSERTION TIME: -

PLACE: -

ENDOSCOPE USED: -

BRIEF HISTORY: Fit positive

INDICATION: Fit Positive

ANESTHESIA: IV sedation

MEDICATION: N/A

PRE-DIAGNOSTIC: None Pre-Diagnosis

Boston Bowel Prep Score: A (SUCCESS)

BOWEL PREPARATION: None

TECHNIQUE: None

FINDINGS:

Anal canal:

Normal

Rectum:

Normal

Sigmoid Colon:

Erythematous mucosa
and white spot

Descending Colon:

Normal

Splenic flexure:

Normal

Transverse Colon:

Normal

Hepatic flexure:

Normal

Ascending Colon:

Normal

Appendiceal Orifice:

Normal

Cecum:

Normal

Terminal ileum:

Normal

POST-DIAGNOSTIC

K529 Colitis

PROCEDURE

4523 Colonoscopy

4525 Biopsy

SPECIMEN: sigmoid mucosa 2 pieces Bottle

COMPLICATION: No Immediate Complication

ESTIMATED BLOOD LOSS: N/A

BLOOD TRANSFUSION: N/A

PLAN: N/A



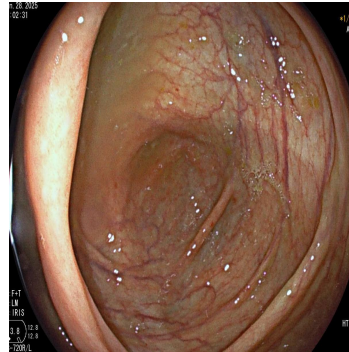

[1]Cecum



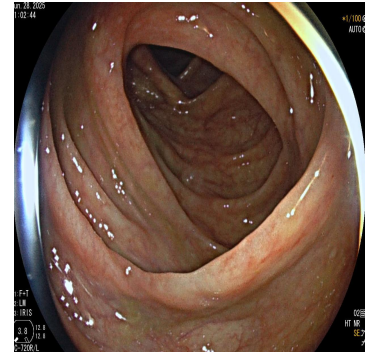

[2]Ascending Colon



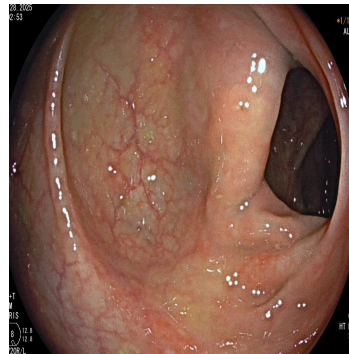

[3]Transverse Colon



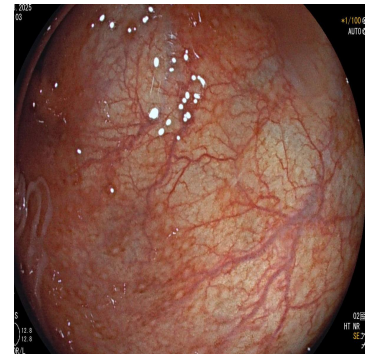

[4]Descending Colon



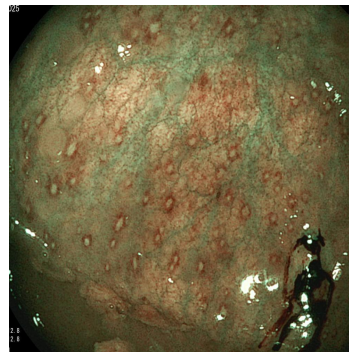

[5]Sigmoid Colon



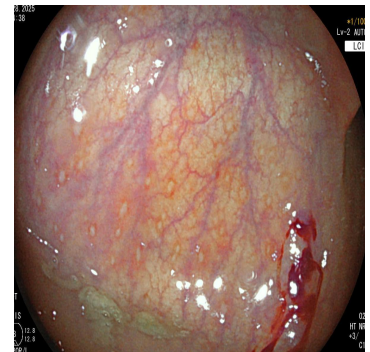

[6]Sigmoid Colon



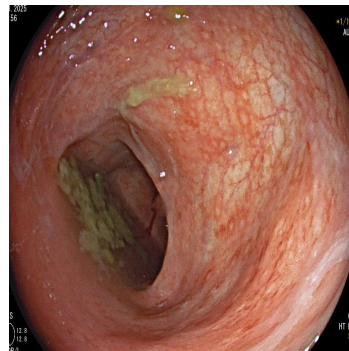

[7]Rectum



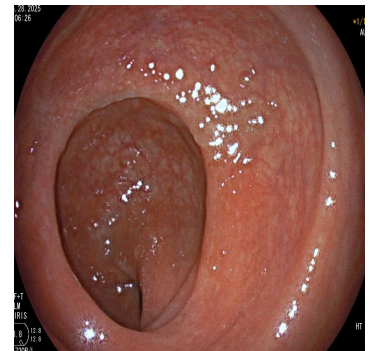

[8]Rectum

Signature _____ นพ.กฤตยา อุ้วีเชีย

Reported by EndoCAPTURE