



โรงพยาบาลหนองก๊ก

เลขที่ 255 หมู่ 1 ถนนโชคชัย-เดชอุดม ตำบลทุ่งกระตาด อำเภอหนองก๊ก
จังหวัดบุรีรัมย์ 31210

HN : 000017948

Name : นายบัวพันธ์ เกษแสนศรี

Gender : ชาย

Age : 52 ปี

Operation Date : 28-06-2568 ()

โครงการคัดกรองมะเร็งลำไส้ (Colonoscopy Screening)

Screening Report (Colonoscopy)

ENDOSCOPIST

นพ.กฤตยา อุ้วะเชียร

ASSISTANTS

N/A

ATTENDENT

PATIENT IN: -

OPERATION TIME : -

WITHDRAWAL TIME : -

INSERTION TIME : -

PLACE :

ENDOSCOPE USED :

BRIEF HISTORY : FIT positive

INDICATION : Fit Positive

ANESTHESIA : None Anesthesia

MEDICATION : N/A

PRE-DIAGNOSTIC : None Pre-Diagnosis

Boston Bowel Prep Score : B (SUCCESS)

BOWEL PREPARATION : None

TECHNIQUE : None

FINDINGS:

Anal canal:

Normal

Rectum:

Rectal polyp *2

Sigmoid Colon:

Normal

Descending Colon:

Normal

Splenic flexure:

Normal

Transverse Colon:

Normal

Hepatic flexure:

Normal

Ascending Colon:

Normal

Appendiceal Orifice:

Normal

Cecum:

Normal

Terminal ileum:

N/A

POST-DIAGNOSTIC

K621 Rectal polyp

PROCEDURE

4523 Colonoscopy

4542 Polypectomy

SPECIMEN : rectal polyp *2 Bottle

COMPLICATION : No Immediate Complication

ESTIMATED BLOOD LOSS : N/A

BLOOD TRANSFUSION : N/A

PLAN : N/A



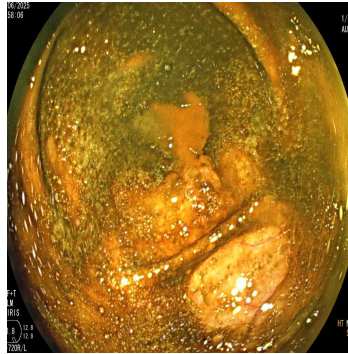

[1]Cecum



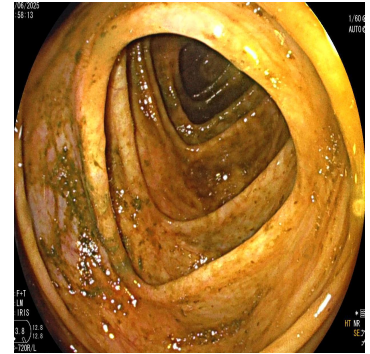

[2]Ascending Colon



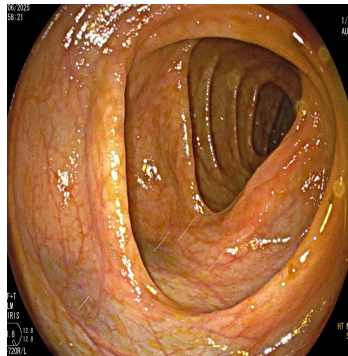

[3]Transverse Colon



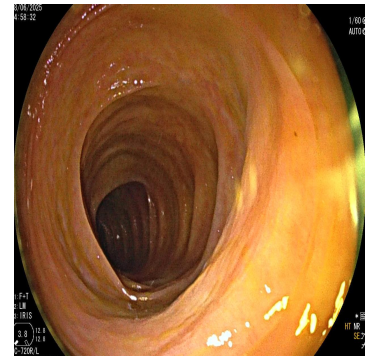

[4]Transverse Colon



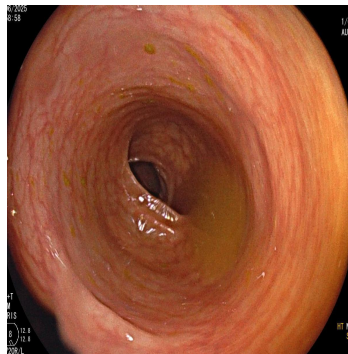

[5]Descending Colon



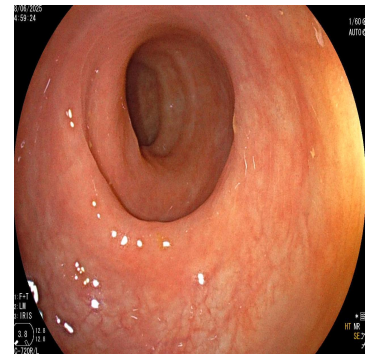

[6]Sigmoid Colon



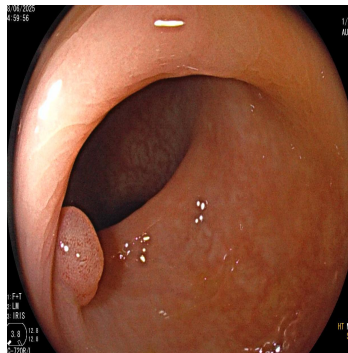

[7]Rectum



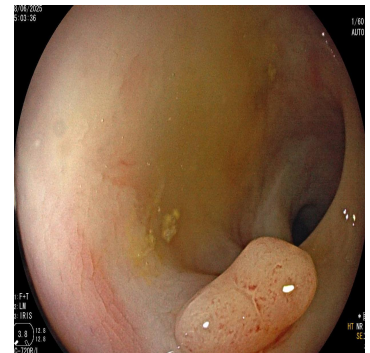

[8]Rectum

Signature

๗

นพ.กฤตยา อุ้วะเชียร

Reported by EndoCAPTURE