



โรงพยาบาลหนองกี่

เลขที่ 255 หมู่ 1 ถนนโชคชัย-เดชอุดม ตำบลทุ่งกระตาด อำเภอนองกี่
จังหวัดบุรีรัมย์ 31210

HN : 000019126

Name : นางนงเงา วันแก้ว

Gender : หญิง

Age : 55 ปี

Operation Date : 28-06-2568 ()

โครงการคัดกรองมะเร็งลำไส้ (Colonoscopy Screening)

Screening Report (Colonoscopy)

ENDOSCOPIST

นพ.ปาณิสร์ ศรีอรันต์

ASSISTANTS

N/A

ATTENDENT

PATIENT IN: -

OPERATION TIME: -

WITHDRAWAL TIME: -

INSERTION TIME: -

PLACE:

ENDOSCOPE USED:

BRIEF HISTORY: FIT=

INDICATION: CRC screening

ANESTHESIA: IV sedation

MEDICATION: N/A

PRE-DIAGNOSTIC: CRC screening

Boston Bowel Prep Score: B (SUCCESS)

BOWEL PREPARATION: None

TECHNIQUE: None

FINDINGS:

Anal canal:

Normal

Rectum:

Normal

Sigmoid Colon:

Normal

Descending Colon:

Normal

Splenic flexure:

Normal

Transverse Colon:

Normal

Hepatic flexure:

Normal

Ascending Colon:

Normal

Appendiceal Orifice:

Normal

Cecum:

Normal

Terminal ileum:

Normal

POST-DIAGNOSTIC

Normal Colonoscopy

PROCEDURE

4523 Colonoscopy

COMPLICATION: No Immediate Complication

ESTIMATED BLOOD LOSS: N/A

BLOOD TRANSFUSION: N/A

PLAN: N/A



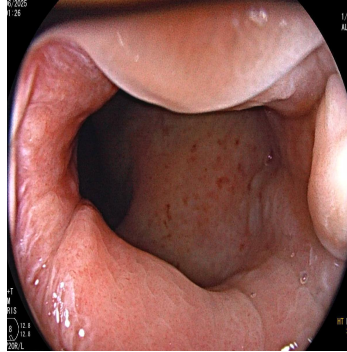

[1]Anal canal



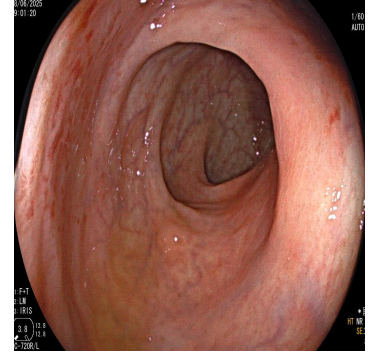

[2]Rectum



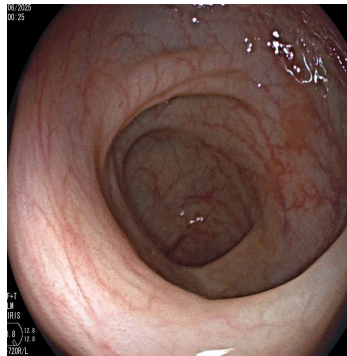

[3]Sigmoid Colon



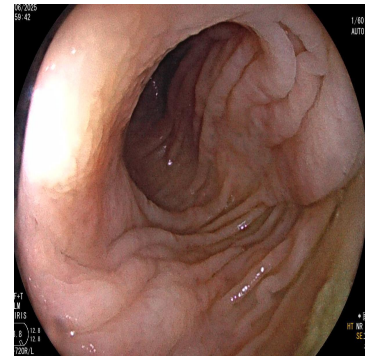

[4]Descending Colon



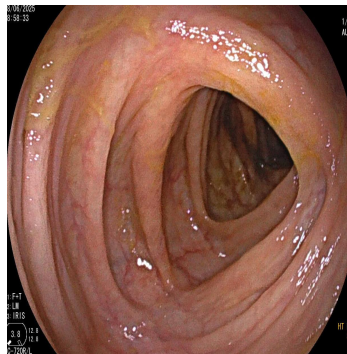

[5]Transverse Colon



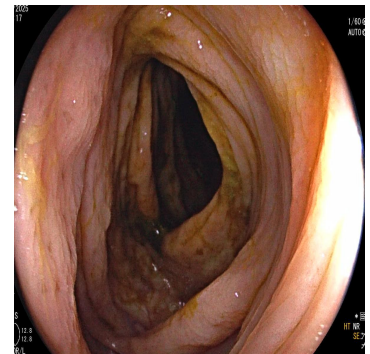

[6]Ascending Colon



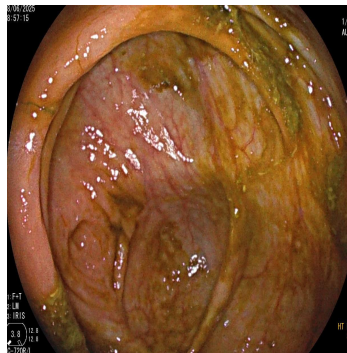

[7]Cecum



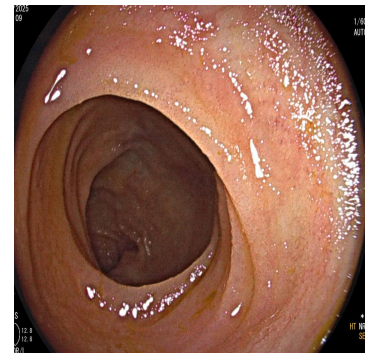

[8]Terminal ileum

Signature

นพ.ปาณิสร์ ศรีอรันต์

Reported by EndoCAPTURE