



โรงพยาบาลหนองกี่

เลขที่ 255 หมู่ 1 ถนนโชคชัย-เดชอุดม ตำบลทุ่งกระตาด อำเภอนองกี่
จังหวัดบุรีรัมย์ 31210

HN : 000020338

Name : นางสมพาน ทศภักดี

Gender : หญิง

Age : 52 ปี

Operation Date : 17-05-2568 ()

โครงการคัดกรองมะเร็งลำไส้ (Colonoscopy Screening)

Screening Report (Colonoscopy)

ENDOSCOPIST

นพ.ปาณิสร์ ศรีอรันต์

ASSISTANTS

N/A

ATTENDENT

PATIENT IN: -
OPERATION TIME: -
WITHDRAWAL TIME: -
INSERTION TIME: -
PLACE: -
ENDOSCOPE USED: -
BRIEF HISTORY: -
INDICATION: CRC screening
ANESTHESIA: TIVA
MEDICATION: N/A
PRE-DIAGNOSTIC: FIT +
Boston Bowel Prep Score: -
BOWEL PREPARATION: Fair
TECHNIQUE: None

FINDINGS:

Anal canal:	Normal
Rectum:	Normal
Sigmoid Colon:	Normal
Descending Colon:	Normal
Splenic flexure:	Normal
Transverse Colon:	Normal
Hepatic flexure:	Normal
Ascending Colon:	Normal
Appendiceal Orifice:	Normal
Cecum:	Normal
Terminal ileum:	Normal

POST-DIAGNOSTIC

Normal Colonoscopy

PROCEDURE

4523 Colonoscopy

COMPLICATION: None Complication

ESTIMATED BLOOD LOSS: N/A

BLOOD TRANSFUSION: N/A

PLAN: N/A



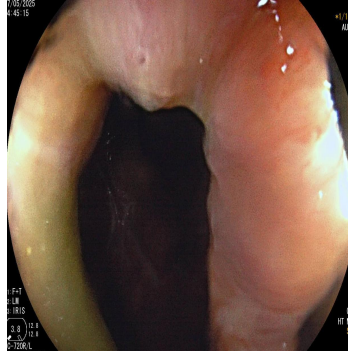

[1]Anal canal



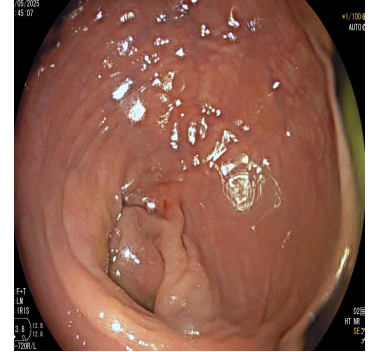

[2]Rectum



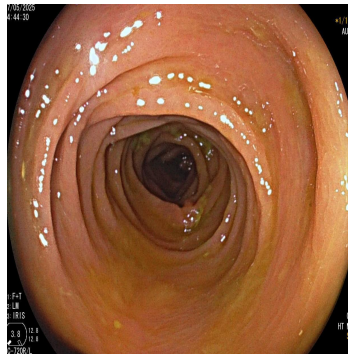

[3]Sigmoid Colon



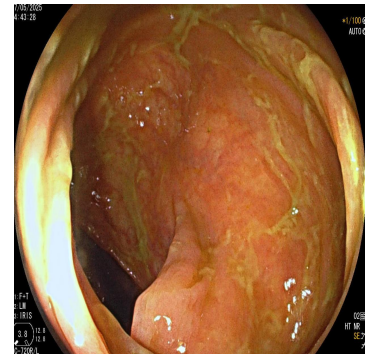

[4]Descending Colon



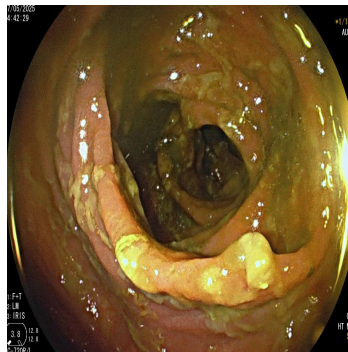

[5]Transverse Colon



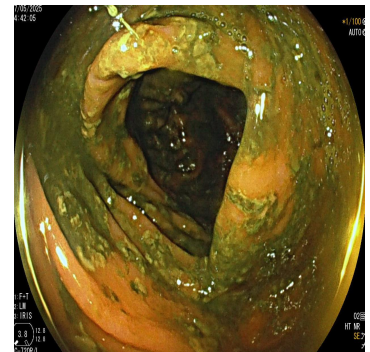

[6]Ascending Colon



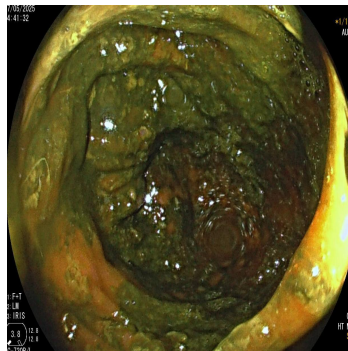

[7]Cecum



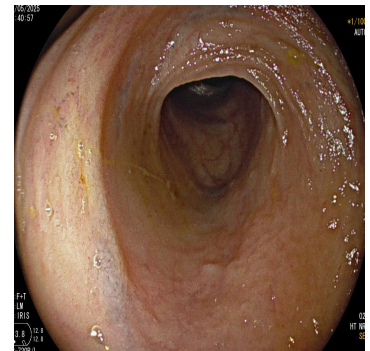

[8]Terminal ileum

Signature

นพ.ปาณิสร์ ศรีอรันต์

Reported by EndoCAPTURE