



โรงพยาบาลหนองกี่

เลขที่ 255 หมู่ 1 ถนนโชคชัย-เดชอุดม ตำบลทุ่งกระตาด อำเภอนองกี่
จังหวัดบุรีรัมย์ 31210

HN : 000038157

Name : นายณอม จันทรเพ็ญมงคล

Gender : ชาย

Age : 64 ปี

Operation Date : 28-06-2568 ()

โครงการคัดกรองมะเร็งลำไส้ (Colonoscopy Screening)

Screening Report (Colonoscopy)

ENDOSCOPIST

นพ.ปาลิสม์ ศรีอรันันต์

ASSISTANTS

N/A

ATTENDENT

นพ.ปาลิสม์ ศรีอรันันต์

PATIENT IN: -

OPERATION TIME: -

WITHDRAWAL TIME: -

INSERTION TIME: -

PLACE:

ENDOSCOPE USED:

BRIEF HISTORY:

INDICATION: CRC screening

ANESTHESIA: IV sedation

MEDICATION: N/A

PRE-DIAGNOSTIC: FIT+

Boston Bowel Prep Score: B (SUCCESS)

BOWEL PREPARATION: None

TECHNIQUE: None

FINDINGS:

Anal canal: Normal

Rectum: Normal

Sigmoid Colon: 7 mm polyp at 30 cm from AV * 1

Descending Colon: 5 mm polyp at 50 cm from AV * 1

Splenic flexure: Normal

Transverse Colon: 7 mm polyp * 2 & 5 mm polyp * 1 at 70 cm from AV, 1 cm polyp at 90 cm from AV

Hepatic flexure: Normal

Ascending Colon: Normal

Appendiceal Orifice: Normal

Cecum: Normal

Terminal ileum: N/A

POST-DIAGNOSTIC

K635 Colonic polyp

PROCEDURE

4523 Colonoscopy

4542 Polypectomy

Hemoclip 1 pcs. Adrenalin injection 10 ml.

SPECIMEN: colonic polyps Bottle

COMPLICATION: No Immediate Complication

ESTIMATED BLOOD LOSS: 3 ml.

BLOOD TRANSFUSION: N/A

PLAN: N/A



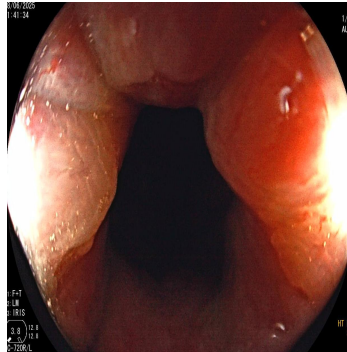

[1]Anal canal



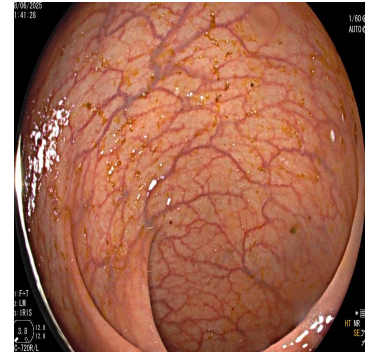

[2]Rectum



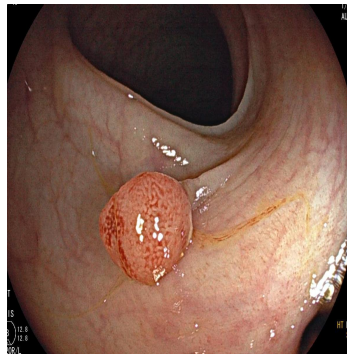

[3]Sigmoid Colon
30 cm



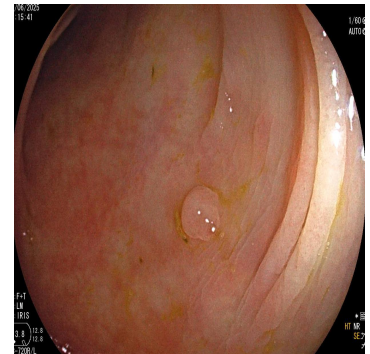

[4]Descending Colon
50 cm



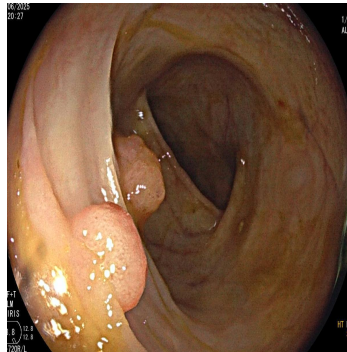

[5]Transverse Colon
70 cm



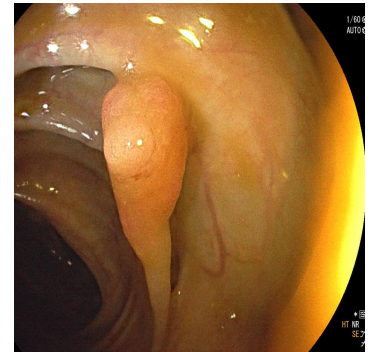

[6]Transverse Colon
90 cm



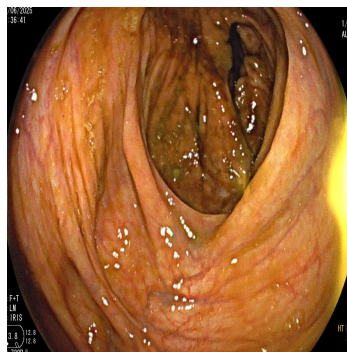

[7]Appendiceal Orifice



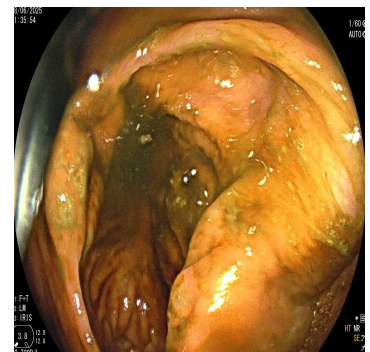

[8]Cecum

Signature _____ นพ.ปาลิสม์ ศรีอรันันต์

Reported by EndoCAPTURE