



โรงพยาบาลหนองกี่

เลขที่ 255 หมู่ 1 ถนนโชคชัย-เดชอุดม ตำบลทุ่งกระตาด อำเภอนองกี่
จังหวัดบุรีรัมย์ 31210

HN : 000038994

Name : น.ส.สังวาลย์ จันทรส

Gender : หญิง

Age : 52 ปี

Operation Date : 17-05-2568 ()

โครงการคัดกรองมะเร็งลำไส้ (Colonoscopy Screening)

Screening Report (Colonoscopy)

ENDOSCOPIST

นพ.ปาณิสร์ ศรีอรันต์

ASSISTANTS

N/A

ATTENDENT

PATIENT IN: -
OPERATION TIME: -
WITHDRAWAL TIME: -
INSERTION TIME: -
PLACE: -
ENDOSCOPE USED: -
BRIEF HISTORY: -
INDICATION: CRC screening
ANESTHESIA: IV sedation
MEDICATION: N/A
PRE-DIAGNOSTIC: FIT +
Boston Bowel Prep Score: -
BOWEL PREPARATION: Fair
TECHNIQUE: None

FINDINGS:

Anal canal: Normal
Rectum: Normal
Sigmoid Colon: 5 mm polyp * 1 at 30 cm
from AV
Descending Colon: 5 mm polyp * 1 at 65 cm
from AV
Splenic flexure: Normal
Transverse Colon: Normal
Hepatic flexure: Normal
Ascending Colon: Normal
Appendiceal Orifice: Normal
Cecum: Normal
Terminal ileum: N/A

POST-DIAGNOSTIC

K635 Colonic polyp

PROCEDURE

4523 Colonoscopy

4542 Polypectomy

SPECIMEN: polyps at 30 & 65 cm from AV 2
Bottle

COMPLICATION: No Immediate Complication

ESTIMATED BLOOD LOSS: N/A

BLOOD TRANSFUSION: N/A

PLAN: N/A



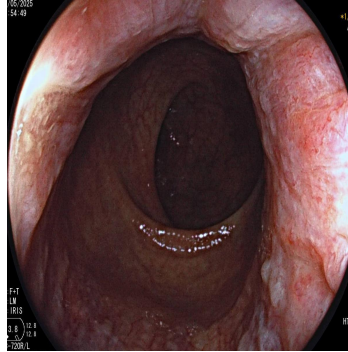

[1]Anal canal



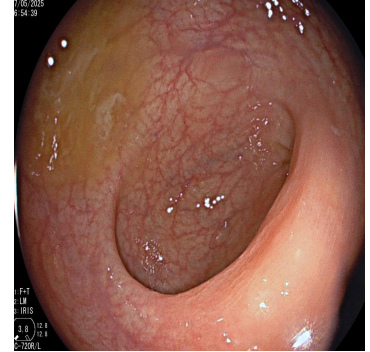

[2]Rectum



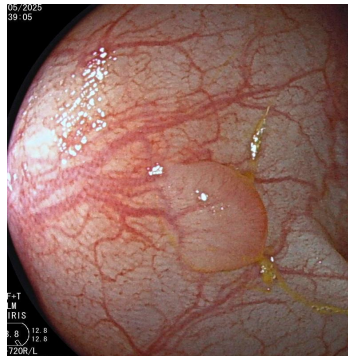

[3]Sigmoid Colon
polyp at 30 cm from AV



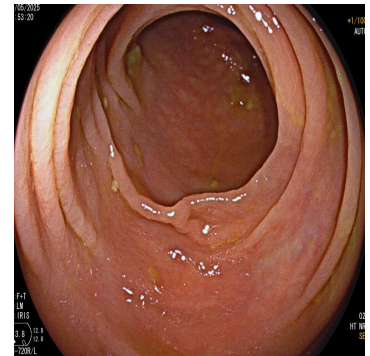

[4]Descending Colon
polyp at 65 cm from AV



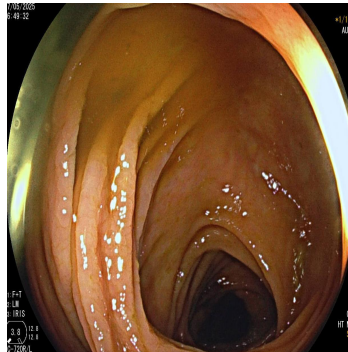

[5]Transverse Colon



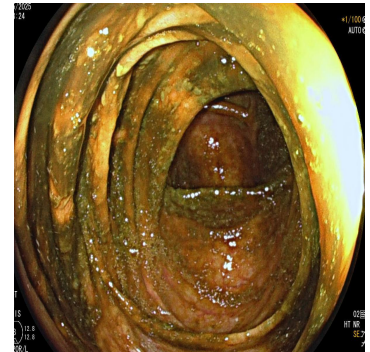

[6]Ascending Colon



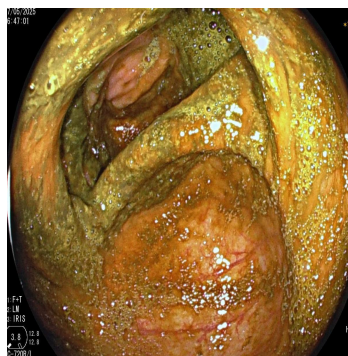

[7]Cecum

Signature

นพ.ปาณิสร์ ศรีอรันต์

Reported by EndoCAPTURE