



โรงพยาบาลหนองกี่

เลขที่ 255 หมู่ 1 ถนนโชคชัย-เดชอุดม ตำบลทุ่งกระตาด อำเภอนองกี่
จังหวัดบุรีรัมย์ 31210

HN : 000066611

Name : นายน้อย กรมไธสง

Gender : ชาย

Age : 79 ปี

Operation Date : 28-06-2568 ()

โครงการคัดกรองมะเร็งลำไส้ (Colonoscopy Screening)

Screening Report (Colonoscopy)

ENDOSCOPIST

นพ.ปาณิสร์ ศรีธรรณต์

ASSISTANTS

N/A

ATTENDENT

นพ.ปาณิสร์ ศรีธรรณต์

PATIENT IN: -

OPERATION TIME: -

WITHDRAWAL TIME: -

INSERTION TIME: -

PLACE: -

ENDOSCOPE USED: -

BRIEF HISTORY: -

INDICATION: CRC screening

ANESTHESIA: IV sedation

MEDICATION: N/A

PRE-DIAGNOSTIC: FIT+

Boston Bowel Prep Score: C (FAILURE)

BOWEL PREPARATION: None

TECHNIQUE: None

FINDINGS:

Anal canal: Normal

Rectum: Normal

Sigmoid Colon: Normal

Descending Colon: 5 mm polyp * 1

Splenic flexure: Normal

Transverse Colon: 5 mm polyp * 1

Hepatic flexure: Normal

Ascending Colon: Normal

Appendiceal Orifice: Normal

Cecum: Normal

Terminal ileum: Normal

POST-DIAGNOSTIC

K635 Colonic polyp

PROCEDURE

4523 Colonoscopy

4542 Polypectomy

SPECIMEN: polyp 2 Bottle

COMPLICATION: No Immediate Complication

ESTIMATED BLOOD LOSS: 2 ml.

BLOOD TRANSFUSION: N/A

PLAN: N/A



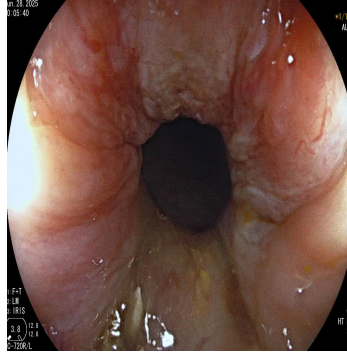

[1]Anal canal



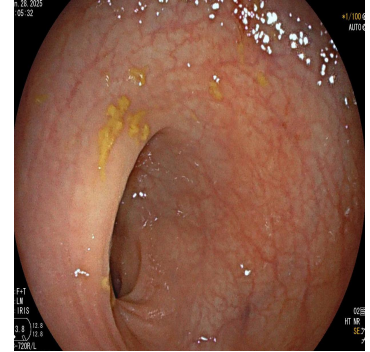

[2]Rectum



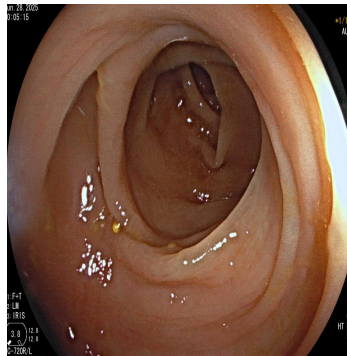

[3]Sigmoid Colon



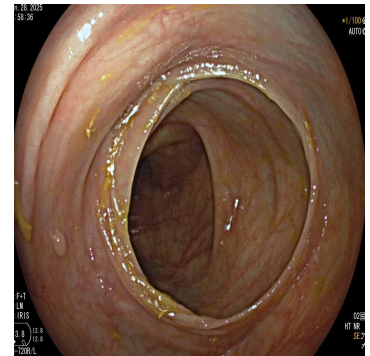

[4]Descending Colon
50 cm



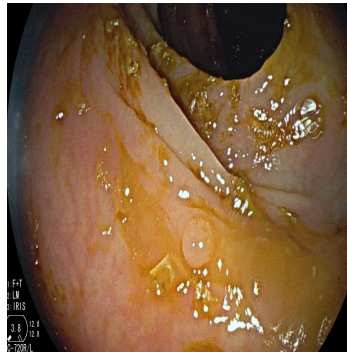

[5]Transverse Colon
65 cm



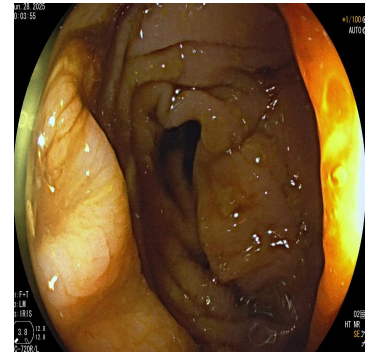

[6]Ascending Colon



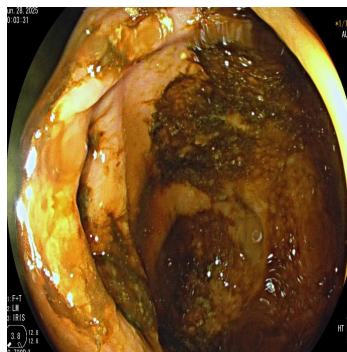

[7]Cecum



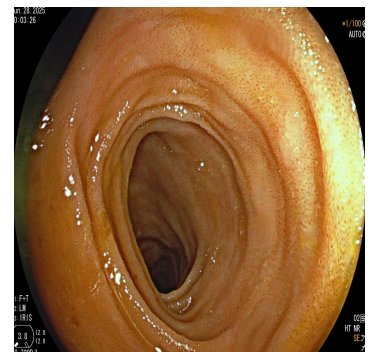

[8]Terminal ileum

Signature

นพ.ปาณิสร์ ศรีธรรณต์

Reported by EndoCAPTURE