



โรงพยาบาลหนองกี่

เลขที่ 255 หมู่ 1 ถนนโชคชัย-เดชอุดม ตำบลทุ่งกระตาด อำเภอหนองกี่
จังหวัดบุรีรัมย์ 31210

HN : 000070808

Name : นายประยุทธ หงวนโรสง

Gender : ชาย

Age : 67 ปี

Operation Date : 28-06-2568 ()

โครงการคัดกรองมะเร็งลำไส้ (Colonoscopy Screening)

Screening Report (Colonoscopy)

ENDOSCOPIST

นพ.กฤตยา อุ้วะเชียร

ASSISTANTS

N/A

ATTENDENT

PATIENT IN: -

OPERATION TIME: -

WITHDRAWAL TIME: -

INSERTION TIME: -

PLACE: -

ENDOSCOPE USED: -

BRIEF HISTORY: FIT positive

INDICATION: Fit Positive

ANESTHESIA: MAC

MEDICATION: N/A

PRE-DIAGNOSTIC: None Pre-Diagnosis

Boston Bowel Prep Score: B (SUCCESS)

BOWEL PREPARATION: None

TECHNIQUE: None

FINDINGS:

Anal canal:

Normal

Rectum:

Normal

Sigmoid Colon:

Normal

Descending Colon:

Normal

Splenic flexure:

Normal

Transverse Colon:

Diverticulum

Hepatic flexure:

Normal

Ascending Colon:

Sessile polyp

Appendiceal Orifice:

Normal

Cecum:

Normal

Terminal ileum:

Normal

POST-DIAGNOSTIC

K635 Colonic polyp

Diverticulosis

PROCEDURE

4523 Colonoscopy

4542 Polypectomy

SPECIMEN: Ascending colon polyp Bottle

COMPLICATION: No Immediate Complication

ESTIMATED BLOOD LOSS: N/A

BLOOD TRANSFUSION: N/A

PLAN: N/A



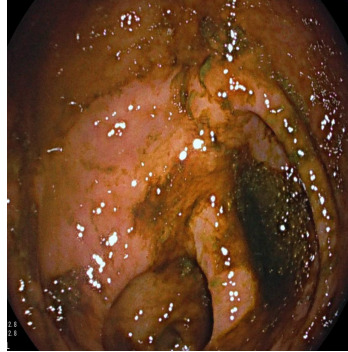

[1]Cecum



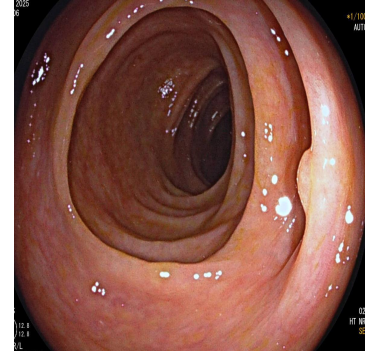

[2]Ascending Colon Polyp



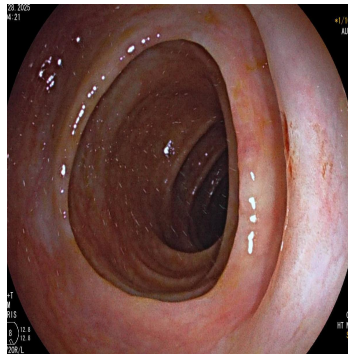

[3]Transverse Colon



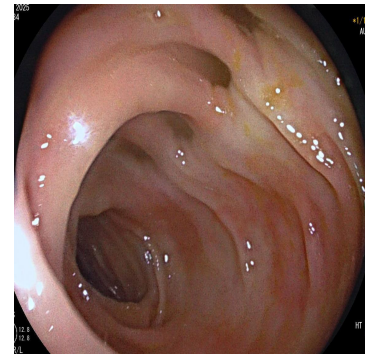

[4]Transverse Colon Diverticulum



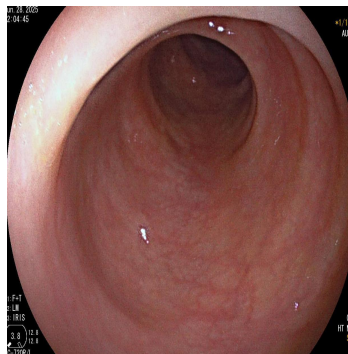

[5]Descending Colon



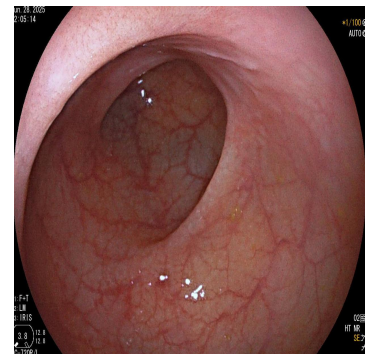

[6]Sigmoid Colon



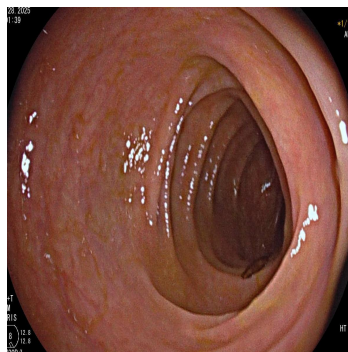

[7]Sigmoid Colon



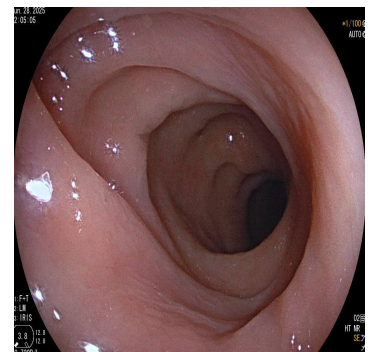

[8]Rectum

Signature

๗

นพ.กฤตยา อุ้วะเชียร

Reported by EndoCAPTURE